

Om Sai Diagnostic Centre

SONOGRAPHY | DIGITAL X-RAY

Dr Pune Suryakant Baburao
MBBS DMRE
Consulting Radiologist

Name : MRS. PRIYANKA RAMHARI SHINDE
Ref by : DR. KAVITA SANDBHOR

Age/sex : 20 YEARS/F
Date : 25 AUG 2025

USG OBSTETRICS

LMP: 02 06 2025 EGA by LMP: 12 weeks 0 day EDD by LMP: 09 03 2026

A single intrauterine foetus is seen.

Fetal cardiac activity & fetal movements present. (FHR : 158 bpm & regular)

Placenta is forming anteriorly. Not low lying at present.

Nuchal translucency is 1.38mm (within normal limits, normal up to 3mm)

Nasal bone seen.

There is no evidence of any sac separation or retro-placental bleed noted.

Cervix is adequate & measures 3.8cm. Internal os is closed.

There is no obvious adnexal pathology seen.

Obst Doppler evaluation :

Right uterine artery PI is 0.74 Left uterine artery PI is 0.86

Mean uterine artery PI is within normal limits for gestational age at present

Ductus venous shows normal flow. Atrial systole appears normal. Obvious reversal is not seen at present

CRL: 48mm corresponds to 11 weeks 5 days. EDD by USG: 11 03 2026

IMPRESSION : - USG OBSTETRICS reveals -

- Single live intrauterine pregnancy of gestational age of 11wks 5days

ADV : Follow-up USG at 20-22wks for fetal congenital anomaly scan.

Kindly co-relate clinically & follow up if necessary

(Please note that all fetal anomalies may not always be visible due to technical difficulties related to fetal position, amniotic fluid volume, fetal movements & maternal obesity.)
This is to certify that I have neither detected nor disclosed the sex of the foetus to anybody.

Dr Suryakant Pune
Consulting Radiologist

देहुगांव : प्रवेशद्वार कमानी जवळ, साईश्रद्धा मेडिकल स्टोअरन्या वर, जगदगुरु कॉम्प्लेक्स, पहिला मजला, पुणे जिल्हा मध्यवर्ती बँक,
देहुगांव, ता. हवेली, पुणे -४१२ १०९, फोबाईल : ७५५९४४०२९४



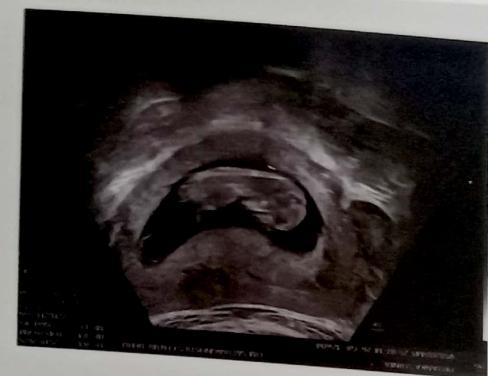

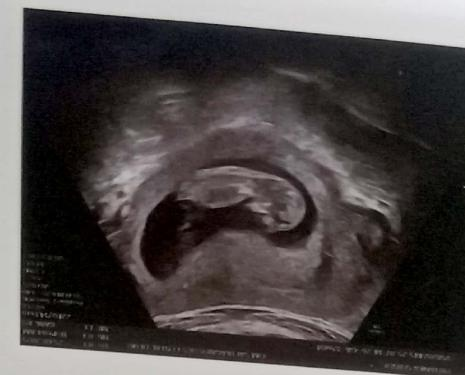

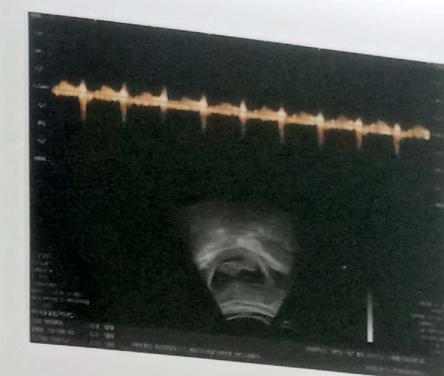

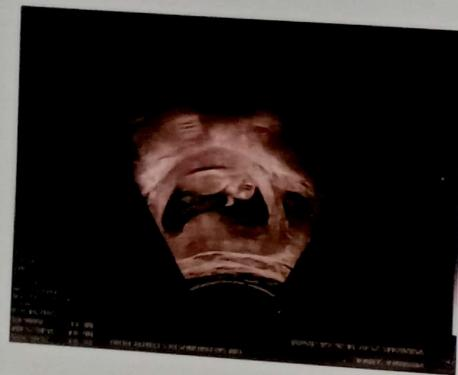

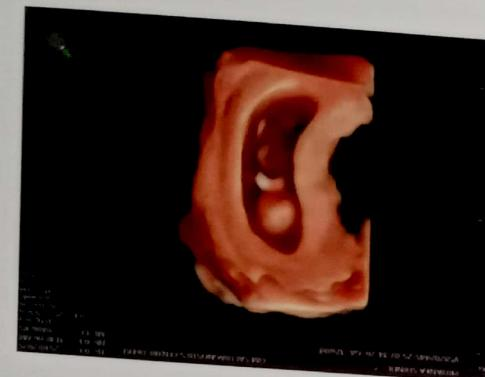

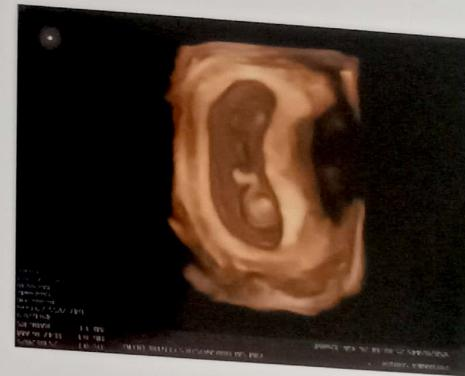

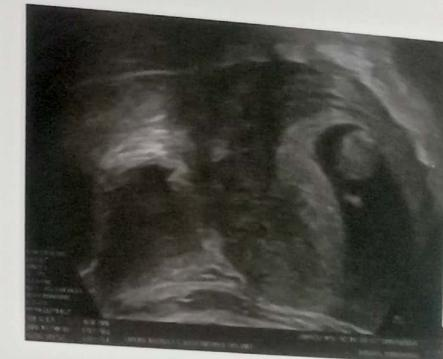

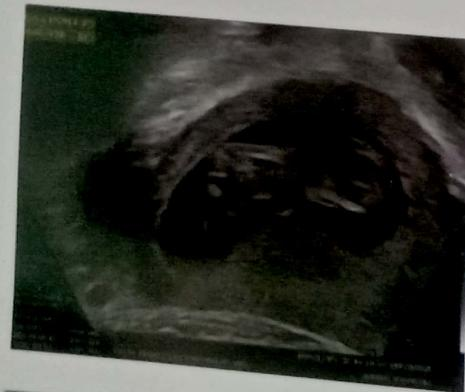

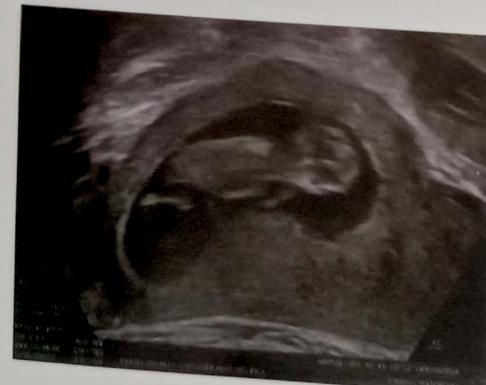

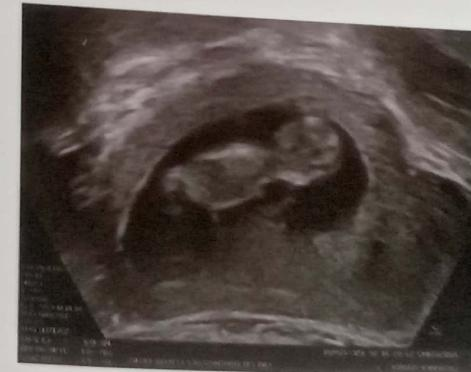

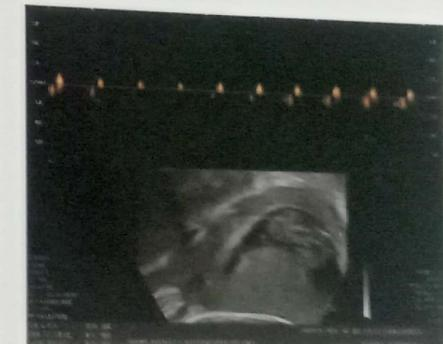

Exam Date: 25.08.2025 11:44:41 AM

PRIVANAKA SHINDE

ID: VSS20245-25-07-14-26



Scanned with OKEN Scanner