

NDHC



NAVAJEEVAN DIAGNOSTICS AND HEALTHCARE

We care for your health.

Adalbari, Baksa, B.T.R., Assam - 781372



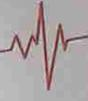

SL. NO. 15457	DATE: 01/08/2025
NAME: SUKRADHAR DAS	
AGE/SEX: 45 YRS/ MALE	REFD. BY: DR D DAS

### USG WHOLE ABDOMEN

**Liver:** Echotexture is mildly bright with mild hepatomegaly and steatosis noted. Visualised part of IVC and portal vein appear normal. No mass lesion seen.

**Gall bladder:** Shows sludge and a calculi measuring 11.2 mm. Visualized part of CBD is normal.

**Spleen:** Normal in size with normal echotexture.

**Pancreas:** normal in size and echotexture.

**Kidneys:** Bilateral kidneys are normal in position. Renal margins are regular and smooth. CMD is well maintained. No hydronephrosis is seen. Right kidney measures 11.10 x 4.36 cm. Left kidney measures 10.42 x 4.70 cm.

**Retroperitoneum:** There is no evidence of any lymphadenopathy.

**Urinary bladder:** Optimally distended. Lumen appears echo free.

**Prostate:** is normal in size and echogenicity.

**IMPRESSION:** GALL BLADDER SLUDGE WITH CHOLELITHIASIS  
FATTY LIVER GRADE I WITH MILD HEPATOMEGALY

**ADVICE:** Clinical correlation

\*Every modern technology has its own limitations.  
In case of discrepancy/difference in opinion, advise-  
repeat scan/ second opinion.

Dr. Dhanjiti Das

Consultant gynecologist & Sonologist

Hony. Radiologist

- This report is only a professional opinion based on the real time image finding and not a diagnosis by itself. It has to be correlated and interpreted with clinics and other investigation findings.
- This report is not valid for medico-legal purpose.
- Please send for correction if transcription or discrepancy error is detected.

NDHC



NAVJEEVAN DIAGNOSTICS AND HEALTHCARE

We care for your health.

Adalbari, Baksa, B.T.R., Assam - 781372

SL. NO. 15145

NAME: SUTRADHAR DAS

AGE/SEX: 45 YRS/ MALE

DATE: 09/07/2025

REFD. BY: DR. D DAS

USG WHOLE ABDOMEN

**Liver:** Echotexture is mildly bright with mild hepatomegaly and steatosis noted. Visualised part of IVC and portal vein appear normal. No mass lesion seen.

**Gall bladder:** Show a calculi measuring 11.1 mm. Visualized part of CBD is normal.

**Spleen:** Normal in size with normal echotexture.

**Pancreas:** normal in size and echotexture.

**Kidneys:** Bilateral kidneys are normal in position. Renal margins are regular and smooth. CMD is well maintained. No hydronephrosis is seen. Right kidney measures 10.01 x 4.88 cm. Left kidney measures 11.22 x 4.69 cm.

**Retroperitoneum:** There is no evidence of any lymphadenopathy.

**Urinary bladder** is optimally distended. Lumen appears echo free.

**Prostate** is normal in size and echogeneity.

IMPRESSION:

CHOLELITHIASIS

FATTY LIVER GRADE II WITH MILD HEPATOMEGALY

ADVICE:

Clinical correlation

*\*Every modern technology has its own limitations.*

*In case of discrepancy/difference in opinion, advise-  
repeat scan/ second opinion.*

Hony. Radiologist

  
Dr. Dhanjiti Das

Consultant gynecologist & Sonologist

- This report is only a professional opinion based on the real time image finding and not a diagnosis by itself. It has to be correlated and interpreted with clinics and other investigation findings.
- This report is not valid for medico-legal purpose.
- Please send for correction if transcription or discrepancy error is detected.

**NDHC**

# NAVJEEVAN DIAGNOSTICS AND HEALTHCARE

*We care for your health.*

Adalbari, Baksa, B.T.R., Assam - 781372



Patient name: SUTRADHAR DAS

Age: 45 Yrs

Gender: Male

Refd. By: DR.D DAS

Lab. No. 3072/25

Date of collection: 09/07/25

Date of reporting: 09/07/25

<u>TEST</u>	<u>RESULT</u>	<u>UNIT</u>	<u>BIOLOGICAL REFERENCE RANGE</u>
<u>CBC</u>			
WBC COUNT (TC)	11,000	/cumm	( 4,000 – 11,000 ) /cumm
Differential Count			
Neutrophil	71	%	( 40 – 75 % )
Lymphocyte	20	%	( 20 – 40 % )
Monocyte	05	%	( 2 – 10 % )
Eosinophil	04	%	( 1 – 6 % )
Basophil	00	%	( 0 – 1 % )
HAEMOGLOBIN (Hb)	12.0	gm/dl	Male: (13 – 17) gm/dl Female: (12 – 15) gm/dl
RBC	4.73	million / cumm	Male: ( 4.5 - 5.5 ) million/cumm Female: ( 3.8 - 4.8 ) million/cumm
PCV	34.7	%	Male: ( 40-50)% Female: (38 - 45)%
MCV	73.4	f	( 80 – 100 ) f
MCH	25.4	pg	( 27 – 32 ) pg
MCHC	34.6	g/dl	(30- 35) g/dl
Platelet Count	1.14	lacs / cumm	(1.5 – 4.0) lacs / cumm
RDW- CV	14.5	%	(9.0-14.5) %

Lab. Technician

Consultant Pathologist

- All tests are performed as per standard protocol.
- All tests results should be correlated clinically.
- The test results are not valid for medico-legal purpose.
- For any query or in case of transcription or discrepancy error, please contact laboratory reception.

Patient name: SUTRADHAR DAS  
 Age: 45 Yrs  
 Gender: Male  
 Refd. By: DR.D DAS

Lab. No. 3072/25  
 Date of collection: 09/07/25  
 Date of reporting: 09/07/25

TEST	RESULT	UNIT	BIOLOGICAL REFERENCE RANGE
<b>LFT (LIVER FUNCTION TEST)</b>			
S. BILIRUBIN (TOTAL)	3.3	mg/dl	(0.0 – 1.1) mg/ dl
S. BILIRUBIN (DIRECT)	2.1	mg/dl	(0.0 – 0.25) mg/dl
S. BILIRUBIN (INDIRECT)	1.2	mg/dl	(0.0 – 0.85) mg/dl
SGOT	62.6	U/L	M: up to 37 U/L F: up to 31 U/L
SGPT	69.2	U/L	M: up to 42 U/L F: up to 32 U/L
GGT	65.2	U/L	Male: 11-61 U/L Female: 9-39 U/L
ALK. PHOSPHATASE	185	U/L	Male: 80-306 U/L Female: 64-306 U/L
TOTAL PROTEIN	7.6	gm/dl	Adults: (6.6 – 8.7) g/dl
ALBUMIN	4.0	gm/dl	3.8 – 5.1 g/dl
GLOBULIN	3.6	gm/dl	1.9 – 3.5 g/dl

Lab. Technician

Consultant Pathologist

- All tests are performed as per standard protocol.
- All tests results should be correlated clinically.
- The test results are not valid for medico-legal purpose.
- For any query or in case of transcription or discrepancy error, please contact laboratory reception.



# NAVJEEVAN DIAGNOSTICS AND HEALTHCARE

We care for your health.

Adalbari, Baksa, B.T.R., Assam - 781372



Patient name: SUTRADHAR DAS

Age: 45 Yrs

Gender: Male

Refd. By: DR.D DAS

Lab. No. 3072/25

Date of collection: 09/07/25

Date of reporting: 09/07/25

TEST

RESULT

UNIT

BIOLOGICAL REFERENCE RANGE

RBS

93

mg/dl

(70 – 140) mg/dl

CRP

Reactive

Lab. Technician

Consultant Pathologist

- All tests are performed as per standard protocol.
- All tests results should be correlated clinically.
- The test results are not valid for medico-legal purpose.
- For any query or in case of transcription or discrepancy error, please contact laboratory reception.