

8125

Teeth

③ Mrs. Riddhi Ransawal

Age - 26 yrs

Double Molar

0408

DOB - 27/6/1999

CMP. - 28/5/2025

Height - 4 "10"

Weight - 63 KG

of

TEST REPORT

Reg. No : D250825/17

NAME: MRS. RIDDHI KANSARI

REF. BY.: DR. MANSI GULATI

AGE: 26 YEARS

Date: 25.08.2025

SEX: F

TYPED BY - POONAM KORRAM

ULTRASONOGRAPHY OF GRAVID UTERUS (NT SCAN)

- ❖ Single live intrauterine fetus with changing lie & unstable presentation is seen at the time of examination.
- ❖ CRL measures 7.02 cm corresponds to 13 weeks 2 days.
- ❖ Foetal cardiac activity is noted. Foetal heart rate 165 b/min.

Aneuploidy markers

- ❖ Nuchal translucency- 1.5 mm.
- ❖ Intra-cranial translucency- 1.5 mm.
- ❖ Nasal bone (2.9 mm).
- ❖ Tricuspid flow: within normal limits. No evidence of tricuspid regurgitation (TR).
- ❖ Ductus venosus flow is normal. No "a" wave reversal.

Fetal anatomy

- ❖ Head : Skull/brain appears normal.
Intracranial structures appears normal.
- ❖ Neck : Neck appears normal.
- ❖ Spine : Spinal curvature appears normal.
- ❖ Face : PMT and orbits seen.
- ❖ Thorax : Thorax appears normal.
- ❖ Heart : Four chamber and outflow tracts grossly appears on colour doppler.
- ❖ Abdomen : Stomach bubble appears normal. Cord insertion seen.
- ❖ KUB : Bladder appears normal.
Kidneys could not be evaluated at present.
- ❖ Extremities : Both upper limbs and lower limbs seen.

P.T.O.

TEST REPORT

AGE: 26 YEARS

SEX: F

NAME: MRS. RIDDHI KANSARI

- ❖ Placenta: Anterior wall, mid and lower uterine segment extending upto internal OS. Grade-0 maturity.
- ❖ OS closed.
- ❖ Minimal subchorionic collection of size 10 x 4 mm is seen.
- ❖ Both ovaries appear normal in size and echotexture.
- ❖ Cervical length 3.8 cm.
- ❖ Small intramural fibroid measuring 17 x 15 mm in the anterior wall and subserosal fibroid of size 3.0 x 1.8 cm in left lateral wall of uterus.
- ❖ Bilateral uterine arteries are shows normal wave form with mildly increased mean uterine PI. (Right uterine artery PI- 2.2, left uterine artery PI- 2.8).
- ❖ Mean uterine PI (2.5) is more than 95 percentiles-Pathological.

IMPRESSION:

- ❖ Single intrauterine gestational sac with single live fetus with heart activity seen at the time of examination with gestational age of 13 weeks 2 days.
- ❖ Expected date of delivery by ultrasound: 28.02.2026 +/- 10 days.
- ❖ Uterine artery screen negative for PIH.
- ❖ Measured nuchal translucency (1.5 mm) is 29th percentile for present CRL.
- ❖ Placenta anterior mid and lower uterine segment extending upto internal OS.

. P.T.O.



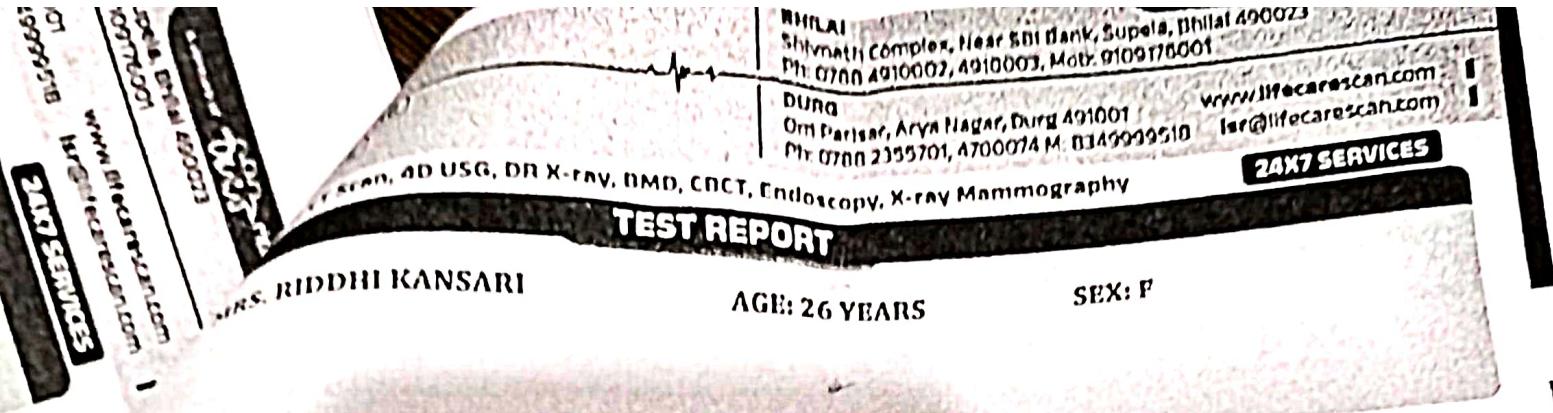

❖ Minimal subchorionic collection.

❖ Mean uterine artery PI is more than 95 percentiles for gestational age- Pathological.

Therefore I suggest: Tab. Ecosprin 150mg daily at bed time (Till 36 weeks)

Monitor maternal hypertension.

Serial Growth scans doppler as advised for growth monitoring.

Suggest:- Follow up anomaly scan at 19-21 weeks. Correlation with biochemical markers.

DECLARATION:- I Dr. Suraj kabra: Declare that while conducting USG, I have neither detected nor disclosed the sex of
er fetus to anybody in any manner.

II measurement including estimated fetal weight are subject to statistical variations.



Dr. Suraj Kabra

MBBS, D.N.B.

Consultant Radiologist

These reports are for assisting doctors, physicians in their treatment and not for medico legal purpose and should be related clinically.