



SARDA

SURGICAL AND MATERNITY HOME



Dr. Sarita Sarda

MBBS., MS., (Gyn. & Obs.)

- Consulting Gynecologist & Obstetrician
Regi No. 2018/08/4111

Patient Name: SAVITA DNYANESHWAR ASWAR

UHID: P25082501

DIS-ID: DS-ZLR62OZQ

Mobile: 7498823017

Date: 02-09-2025

Consultant Doctor: Dr. Kaustubh Sarda

DISCHARGE SUMMARY

Date of Admission :	29/08/2025
Time of Admission :	11:30 AM
Date of Discharge :	02/09/2025
Time of Discharge :	01:00 PM
Date of Operation :	Aug 30
Time of Operation :	03:00 PM
Operation Name :	TOTAL LAPAROSCOPIC HYSTERECTOMY WITH B/L SALPINGO-OOPHORECTOMY
Operating Surgeon :	DR. S.K SARDA
Operation Notes :	UNDER AAP, UNDER GA + SA, PARTS C & D. 4 PORTS INSERTED, MULTIPLE LARGE UTERINE FIBROIDS SEEN. TOTAL LAPAROSCOPIC HYSTERECTOMY WITH BILATERAL SALPINGO-OOPHORECTOMY DONE. HAEMOSTASIS ACHIEVED. PORTS CLOSED. PROCEDURE UNEVENTFUL.
Provisional Diagnosis :	MENORRHAGIA WITH MULTIPLE LARGE UTERINE FIBROIDS
Final Diagnosis :	TOTAL LAPAROSCOPIC HYSTERECTOMY WITH B/L SALPINGO-OOPHORECTOMY DONE.
Anaesthetist :	DR. RAHUL BHELKAR
O/E :	G.C- MOD/ AFEBRIE, BP-130/90 MMHG, PR-84/MIN, SPO2-96%, CVS-S1 S2 N, CNS-CONSCIOUS & ORIENTED, RS-AEBS CLEAR +, P/A-SOFT/NT
Inv :	ATTACHED WITH FILE.
Condition at Discharge :	G.C- MOD/ AFEBRIE, BP-130/90 MMHG, PR-84/MIN, SPO2-96%, CVS-S1 S2 N, CNS-CONSCIOUS & ORIENTED, RS-AEBS CLEAR +, P/A-SOFT/NT
Treatment Given :	INJ. PANTOP 40MG IV/OD , INJ. T.T 0.5ML IM/STAT , INJ. XYLO 0.1ML SC/STAT , IV RL 500ML , INJ. LYCEFT 1GM IV/BD , INJ. DYNAPAR 1ML IV/BD WITH OTHER SUPPORTIVE MEASURES GIVEN.
Summary :	HOSPITAL STAY UNEVENTFUL
Remarks :	DISCHARGE AT HOME
Prescription-Rx :	

ID: 20250825-08



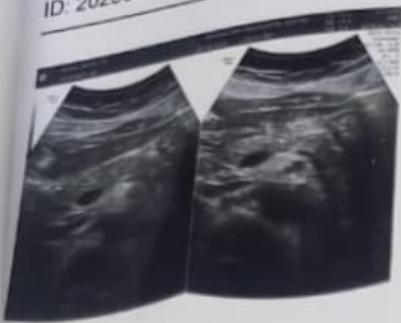

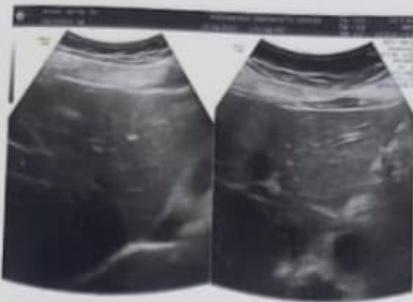

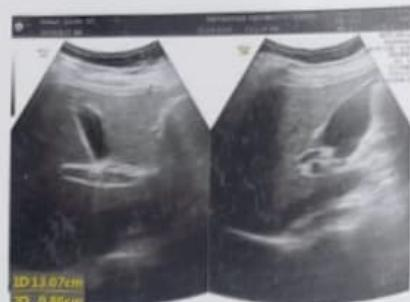

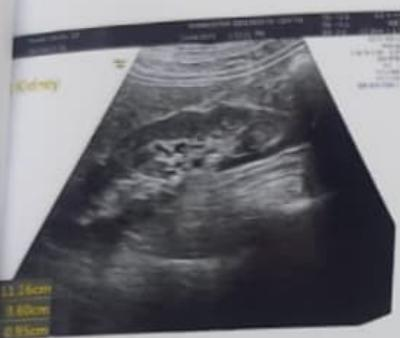

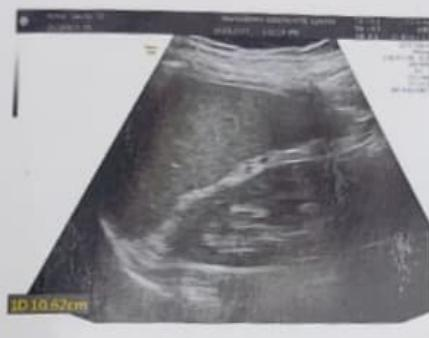

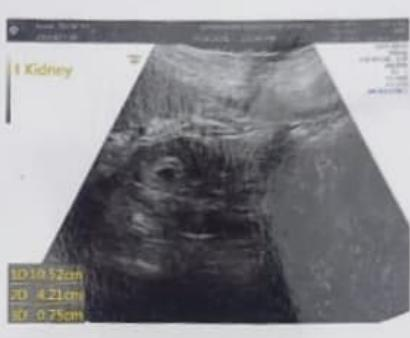

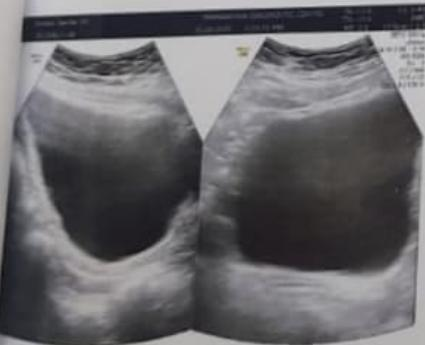

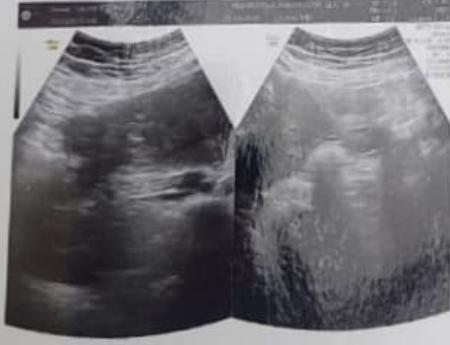

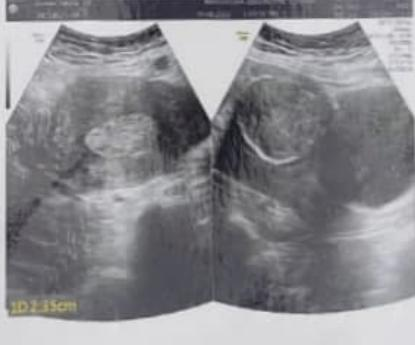

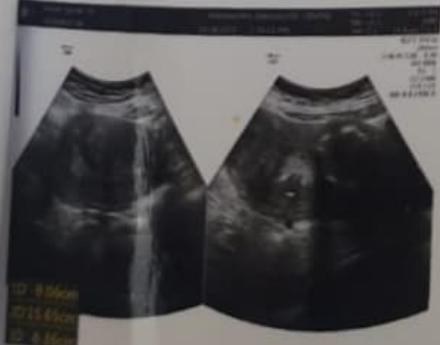

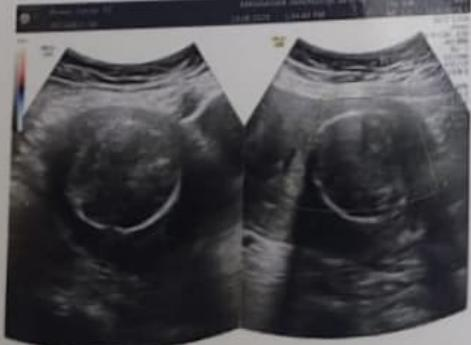

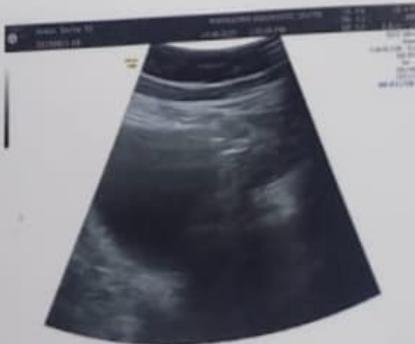

Name: Mrs. Savita Aswar
 Ref. By: Dr. Kaustubh Sarda

Age/Sex: 52 Years, Female

Date: 25-Aug-25

ULTRASOUND EXAMINATION OF ABDOMEN & PELVIS

Liver is normal in size and echotexture. measures 13.0 cm in span. No focal lesion is seen. The Hepatic veins appear normal. There is no IHBR dilatation. The portal vein appears normal and measures 0.8 cm in caliber.

Gall bladder is physiologically distended with normal wall thickness. There is no evidence of gallstones. The C.B.D. is of normal caliber.

Pancreas appears normal in thickness and shows homogenous reflectivity. No obvious pancreatic duct dilatation is seen.

Spleen is normal size. It measures 10.6 cm. in long axis. No focal lesion is seen. Splenic vein is normal in caliber.

Both kidneys are normal in position and size. They show normal cortical reflectivity and cortico-medullary differentiation. There is no evidence of renal calculus, hydronephrosis or mass. Both ureters are not dilated. No obvious perirenal stranding is seen.

Right Kidney measures : 11.1 x 3.6 cm, Cortical Thickness - 0.9 cm.

Left Kidney measures : 10.5 x 4.2 cm, Cortical Thickness - 0.7 cm.

Urinary bladder is adequately distended and shows normal wall thickness. No evidence of any intraluminal mass or calculi.

Uterus is Anteverted bulky in size measures 15.6 x 9.0 x 6.3 cm. It shows four round hypo to heteroechoic areas in body and fundal region with one showing peripheral calcification. Mild internal doppler activity seen. They are significantly indenting endometrium. Largest of them measuring 5.4 x 5.2 x 5.0 cm size.

The Endometrium is midline thickened and measures 2.3 cm in thickness. No abnormal endometrial area / doppler activity is seen.

Both ovaries appear normal in size and reflectivity.

There is no obvious evidence of enlarged lymph nodes or free fluid in the abdomen and pelvis.

No obvious dilated / inflamed / aperistaltic bowel loop seen. No probe tenderness noted.

IMPRESSION :

Bulky Uterus with heteroechoic areas -- Intramural fibroids.

Thickened endometrium.

Thanking you for the referral,

With regards,

Dr. Swapnil Shyam Deshmukh

MBBS DMRE

Specimen -

① Uterus,
both ovaries
& both fallopian
tubes

② lower segment
uterine fibroid

GP 16R

Dr. Sarita K. Sarita
I.B.B.S. M.D.
Reg. No. 2113 / 08 / 14111 -
Obstetrician & Gynaecologist



सारडा



सर्जीकल अँड मॅटनिटी होम

राजापेठ-अंबादेवी रोड, मुधोळकर पेठ, अमरावती. 444605 ०721-2566655

Email ID : sardahospital12@gmail.com

पेशात्तचे नाव :

दिनांक : 31/08/25

Saini. Anyaneshwar Asmar
524/F.

Δ/sis → Multiple Large
uterine fibroids

Procedure →

done

~~Expl~~

Total Laparoscopic
Hysterectomy with
B/L Salpingo-
oophorectomy done