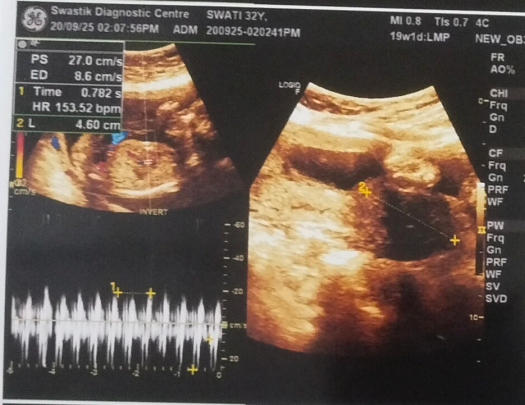
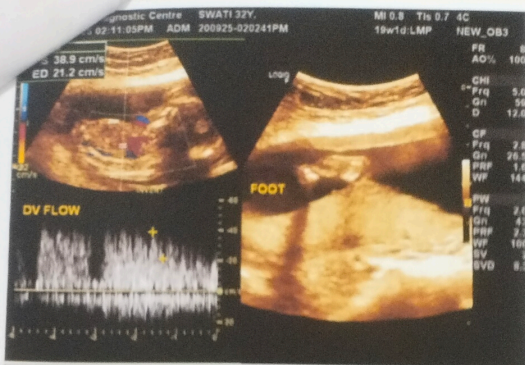








Swastik Diagnostic Centre SWATI 32Y, MI 1.2 Tls 0.7 4C  
20/09/25 02:15:24PM ADM 200925-020241PM 19w1d.LMP

| Origin LMP | LMP 09/05/2025 | BBT | GA 19w1d | EDD(LMP) 15/09/2025 | EDD(BBT) 09/09/2025 |
|------------|----------------|-----|----------|---------------------|---------------------|
| Petus A/I  |                |     |          |                     |                     |
| Petus Pos  |                |     |          |                     |                     |

PLAC P

B Mode

| BPD(Hadlock) | 4.60 cm  | 4.60  | Avg. 19w0d | 19w1d-21w0d |
|--------------|----------|-------|------------|-------------|
| HC(Hadlock)  | 17.00 cm | 17.00 | Avg. 19w0d | 19w1d-21w0d |
| OFD(HC)      | 6.00 cm  | 6.00  | Avg.       |             |
| OD(Mayden)   | 3.38 cm  | 3.38  | Avg. 20w2d |             |
| IOD(Mayden)  | 1.35 cm  | 1.35  | Avg. 20w0d |             |
| AC(Hadlock)  | 14.22 cm | 14.22 | Avg. 19w0d | 17w0d-21w0d |
| HL(Jeaniny)  | 3.14 cm  | 3.14  | Avg. 20w2d | 17w0d-22w0d |
| FL(Hadlock)  | 2.98 cm  | 2.98  | Avg. 19w1d | 17w0d-21w0d |

2D Calculations

| EPW(HC,BPD,FL,HC)-Hadlock | 292.14g +/- 43.82g  | (100% +/- 20%) |                     |
|---------------------------|---------------------|----------------|---------------------|
| EPW(Hadlock)-GP           | 62.9%               |                |                     |
| CI(Hadlock)               | 76.70 (70.00-86.00) | FLIAC(Hadlock) | 20.94 ( - )         |
| FLBPD(Kohler)             | 64.72 ( - )         | FLHC(Hadlock)  | 17.51 (16.70-19.59) |
| HCAC(Campbell)            | 1.20 (1.08-1.26)    |                |                     |







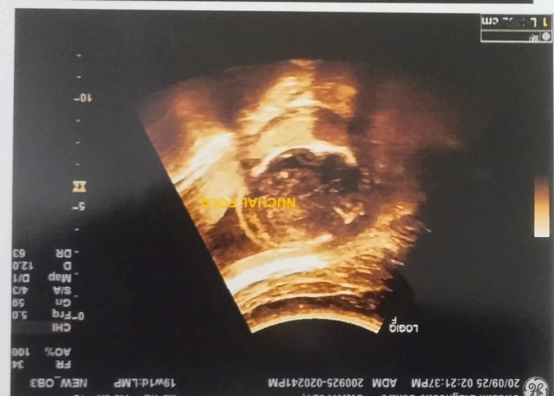

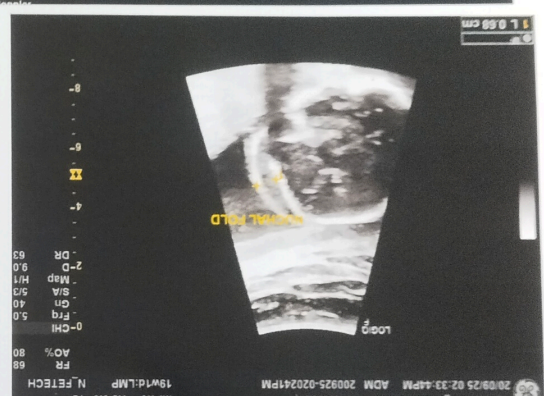

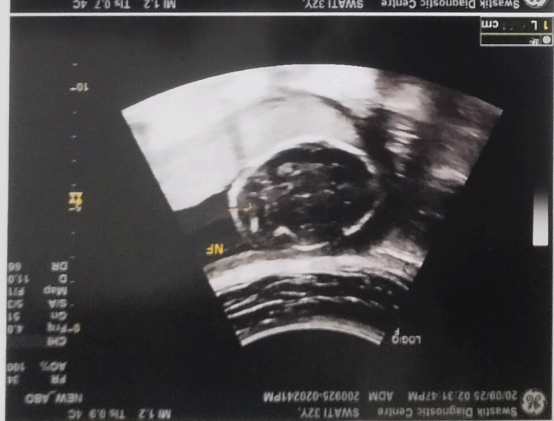

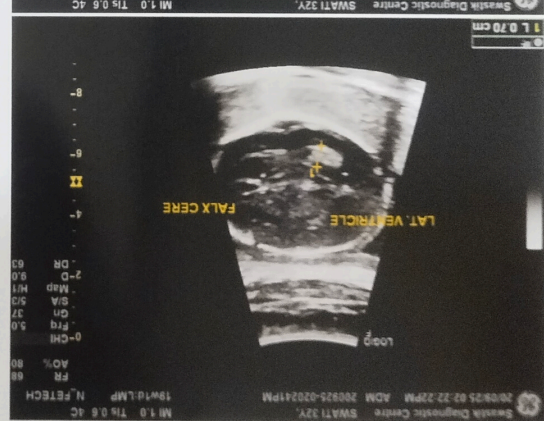

# SWASTIK DIAGNOSTIC CENTER

Plot No. 6, Near Prabhat Petrol Pump, Ashoka Garden, Raisen Road,  
Bhopal, Mob.: 9302201756, 9131490711

Dr. Surendra S. Thakur  
MBBS, DMRE  
Consultant Radiologist  
Former Registrar at J.J. Group of Hospital &  
Asian Heart Institute (Mumbai)

## Timings :

Mon. to Sat. : 9.00 am to 9.00 pm  
Sunday : 10 am to 3 pm

Continue ....

|                             |             |                   |
|-----------------------------|-------------|-------------------|
| Name : MRS. SWATI GONDE     | Age: 32 YRS | Sex: FEMALE       |
| Ref By : DR. NOBLE HOSPITAL |             | Date : 20/09/2025 |

## On colour Doppler

- Triple vessel cord seen.
- Circle of Willis normal.
- DV flow is normal (triphasic waveform pattern ).

## IMPRESSION:

- Single live intrauterine gestation of 19 weeks 6 days with Variable presentation.
- Fetal increased nuchal fold thickness (soft marker )
- EDD according to this ultrasound examination. 08/02/2026

Suggest; Follow up scan / Quadruple marker test

(\*It must be noted that detailed fetal anatomy may not always be visible due to technical difficulties related to gestational age, fetal position, amniotic fluid volume, fetal movements and abdominal wall thickness.

Therefore all fetal anomalies may not necessarily be detected at every examination).

Report with thanks,

I (Dr. Surendra S. Thakur ) have neither detected nor disclosed the sex of the fetus to anybody in any manner.

  
**DR. SURENDRA S. THAKUR**  
**M.B.B.S,D.M.R.E**  
**CONSULTANT SONOLOGIST**

Time : Mon. to Sat. Morning 9.00 am to 9.00 pm Evening, Sunday : 10 am to 3 pm

**Facilities Available :** Multi Slice CT Scan • 3D Ultrasonography  
Colour Doppler Scan, Echo Cardiography, ECG, Digital X-Ray, TMT, Pathology  
**24x7 Emergency CT Scan Service & Ambulance Service Available**





# SWASTIK DIAGNOSTIC CENTER

Plot No. 6, Near Prabhat Petrol Pump, Ashoka Garden, Raisen Road,  
Bhopal, Mob.: 9302201756, 9131490711

Dr. Surendra S. Thakur  
MBBS, DMRE  
Consultant Radiologist  
Former Registrar at J.J. Group of Hospital &  
Asian Heart Institute (Mumbai)

## Timings :

Mon. to Sat. : 9.00 am to 9.00 pm  
Sunday : 10 am to 3 pm

|                             |             |                   |
|-----------------------------|-------------|-------------------|
| Name : MRS. SWATI GONDE     | Age: 32 YRS | Sex: FEMALE       |
| Ref By : DR. NOBLE HOSPITAL |             | Date : 20/09/2025 |

## THORAX

- Heart appears in the mid position.
  - Normal cardiac situs. Four chamber view normal.
  - Outflow tracts appeared normal.
  - No evidence of pleural or pericardial effusion.
  - No evidence of SOL in the thorax.
- (Dedicated fetal echo not done ;all cardiac anomalies are out of preview of this scan ; suggested – fetal echo scan.)*

## ABDOMEN

- Abdominal situs appeared normal.
- Stomach and bowel appeared normal.
- Normal bowel pattern appropriate for the gestation seen.
- No evidence of ascites.
- Abdominal wall intact.

## KUB

- Both kidneys and bladder appeared normal.
- Urinary bladder is distended.

## LIMBS

- All foetal long bones visualized and appear normal for the period of gestation.
- Both feet appeared normal.
- Both the hands and fingers appeared normal.
- Counting of the fingers / toes etc. not done.

Continue ....

Time : Mon. to Sat. Morning 9.00 am to 9.00 pm Evening, Sunday : 10 am to 3 pm

**Facilities Available :** Multi Slice CT Scan • 3D Ultrasonography  
Colour Doppler Scan, Echo Cardiography, ECG, Digital X-Ray, TMT, Pathology  
**24x7 Emergency CT Scan Service & Ambulance Service Available**





# SWASTIK DIAGNOSTIC CENTER

Plot No. 6, Near Prabhat Petrol Pump, Ashoka Garden, Raisen Road,  
Bhopal, Mob.: 9302201756, 9131490711

Dr. Surendra S. Thakur  
MBBS, DMRE  
Consultant Radiologist  
Former Registrar at J.J. Group of Hospital &  
Asian Heart Institute (Mumbai)

## Timings :

Mon. to Sat. : 9.00 am to 9.00 pm  
Sunday : 10 am to 3 pm

|                             |             |                   |
|-----------------------------|-------------|-------------------|
| Name : MRS. SWATI GONDE     | Age: 32 YRS | Sex: FEMALE       |
| Ref By : DR. NOBLE HOSPITAL |             | Date : 20/09/2025 |

## ANOMALY SCAN

This examination shows a single viable foetus in Variable lie .

The placenta is posterior in position and of grade I maturity. There is no evidence of placenta praevia. The internal os is closed. Cervix measures 4 cm.  
Amount of liquor is adequate.

Fetal cardiac activity and movements are present. HR = 144 bpm.

Foetal parameters are as follows:

|                    |         |               |
|--------------------|---------|---------------|
| B.P.D              | 4.1 cm  | 19 Wks 3 Days |
| HEAD CIRCUMFERENCE | 17.5 cm | 19 Wks 3 Days |
| ABD CIRCUMFERENCE  | 14.8 cm | 19 Wks 1 Day  |
| HUMORAL LENGTH     | 3.6 cm  | 20 Wks 5 Days |
| FEMORAL LENGTH     | 2.5 cm  | 19 Wks 0 Day  |

Estimated Fetal Weight is 292 gms. (+/- 43 gms)

L.M.P : 09/05/2025 E.G.A : 19 weeks 1 day EDD LMP:13/02/2026 .

The Average gestational age according to this USG Examination is 19 Wks 6 days.

EDD according to this ultrasound examination. 08/02/2026

No evidence of cord around neck seen.

Continue ....

Time : Mon. to Sat. Morning 9.00 am to 9.00 pm Evening, Sunday : 10 am to 3 pm

Facilities Available : Multi Slice CT Scan • 3D Ultrasonography  
Colour Doppler Scan, Echo Cardiography, ECG, Digital X-Ray, TMT, Pathology  
24x7 Emergency CT Scan Service & Ambulance Service Available



|                |                          |            |                      |
|----------------|--------------------------|------------|----------------------|
| UHID           | : NMH149430              | Date/Time  | : 02/08/2025 12:10PM |
| Patient's Name | : Mrs. SWATI GONDE       | Mobile No  | : 9406913665         |
| Age/Gender     | : 32Y / F                | Sponsor    | : GENERAL            |
| Speciality     | : Obstetric & Gynecology | Consultant | : Dr. Priya Singh    |

|                |              |        |         |
|----------------|--------------|--------|---------|
| BLOOD PRESSURE | 130/90 mm Hg | TEMP   | 36.6    |
| SP02           | 99%          | Pulse  | 30 bpm  |
| HEIGHT         |              | WEIGHT | 62.6 kg |

Nutritional Screening: (N)

Complaint's:

Provisional Diagnosis:

**Final Diagnosis:**

History/ Observations/ Examination findings:

LMP - 9/5/25  
EOD - 16/2/26

 $G_2 P_1$ 

1 FTLS CS - M - 4 1/2 YEAR

**Drug Allergy:**

ADV:-

TARGET  
SCANNING  
(20/9/25)

### Advice & Treatment:

Advice & Treatment: AMENORRHOEA 3MT/L

Doctor's Name. & Stamp:

Signature &amp; Seal:

Pharmacist (Name &amp; Signature):

For urgent care contact Noble Multispeciality Hospital : 0755-2488008

\* Followup Valid Upto Next ..... Days.

  
DR. PRAVIN SINGH  
MBBS, MD (Obs. & Gyne)  
R. No.-3861

Address : Plot No. 269 /1, Adjacent to Capital Mall , Narmadapuram Road , Bhopal MP - 462026  
Phone : 0755 - 4942233, 2488008, 8516003200 , Website : [www.noblebhopal.com](http://www.noblebhopal.com)  
Email: [contact@noblebhopal.com](mailto:contact@noblebhopal.com)





भारत सरकार  
Government of India



Download Date: 12/12/2019



स्वाती गोंडे  
Swati Gonde  
जन्म तिथि/DOB: 29/09/1992  
महिला/ FEMALE

**6650 0561 4845**

VID : 9149 0916 9209 2120

Issue Date: 05/10/2019

मेरा **आधार**, मेरी पहचान





भारतीय विशिष्ट पहचान प्राधिकरण

Unique Identification Authority of India



पता:

C/O महेंद्र कुमार गोंडे, हाउस 33 एच आई जी, पूर्वार्धल  
फेस 2 खजुरी कला रोड पिपलानी, हुजुर, भोपाल,  
मध्य प्रदेश - 462022

Address:

C/O Mahendra Kumar Gonde, House 33 H I  
G, Purvanchal Phase 2 Khajuri Kalan Road  
Piplani, Huzur, Bhopal,  
Madhya Pradesh - 462022

**6650 0561 4845**

VID : 9149 0916 9209 2120



1947



help@uidai.gov.in



www.uidai.gov.in





# SWASTIK DIAGNOSTIC CENTER

Plot No. 6, Near Prabhat Petrol Pump, Ashoka Garden, Raisen Road,  
Bhopal, Mob.: 9302201756, 9131490711

Dr. Surendra S. Thakur  
MBBS, DMRE  
Consultant Radiologist  
Former Registrar at J.J. Group of Hospital &  
Asian Heart Institute (Mumbai)

## Timings :

Mon. to Sat : 9.00 am to 9.00 pm  
Sunday : 10 am to 3 pm

|                             |             |                   |
|-----------------------------|-------------|-------------------|
| Name : MRS. SWATI GONDE     | Age: 32 YRS | Sex: FEMALE       |
| Ref By : DR. NOBLE HOSPITAL |             | Date : 20/09/2025 |

- A detailed examination of the foetus was done to detect congenital anomalies.

## HEAD

- Midline falx seen.
- Cerebellum measures- 21.9 mm
- Cisterna magna- 4.9 mm
- Lateral ventricle- 7.0 mm. Bilateral lateral ventricles appeared normal.
- No identified intracranial abnormality seen.

## SPINE

- Entire spine visualized in longitudinal and transverse axis.
- Vertebrae and spinal canal appeared normal.
- No evidence of neural tube defect.

## NECK

- No cystic lesion seen around the neck.
- ***The Nuchal fold thickness measures 6.8 mm and appears increased (< 6 mm considered normal) .***

## FACE

- Foetal face seen in the coronal and profile views.
- Both Orbits, nose and mouth appeared normal.
- No evidence of any facial cleft.

Continue ....

Time : Mon. to Sat. Morning 9.00 am to 9.00 pm Evening, Sunday : 10 am to 3 pm

**Facilities Available :** Multi Slice CT Scan • 3D Ultrasonography  
Colour Doppler Scan, Echo Cardiography, ECG, Digital X-Ray, TMT, Pathology  
**24x7 Emergency CT Scan Service & Ambulance Service Available**