nt name Mrs. AHER GEETA
nt ID E46403-25-09-22-10
rred by Dr. ULKA KALE

Age/Sex 20 Years / Female
Visit No 1
Visit Date 22/09/2025



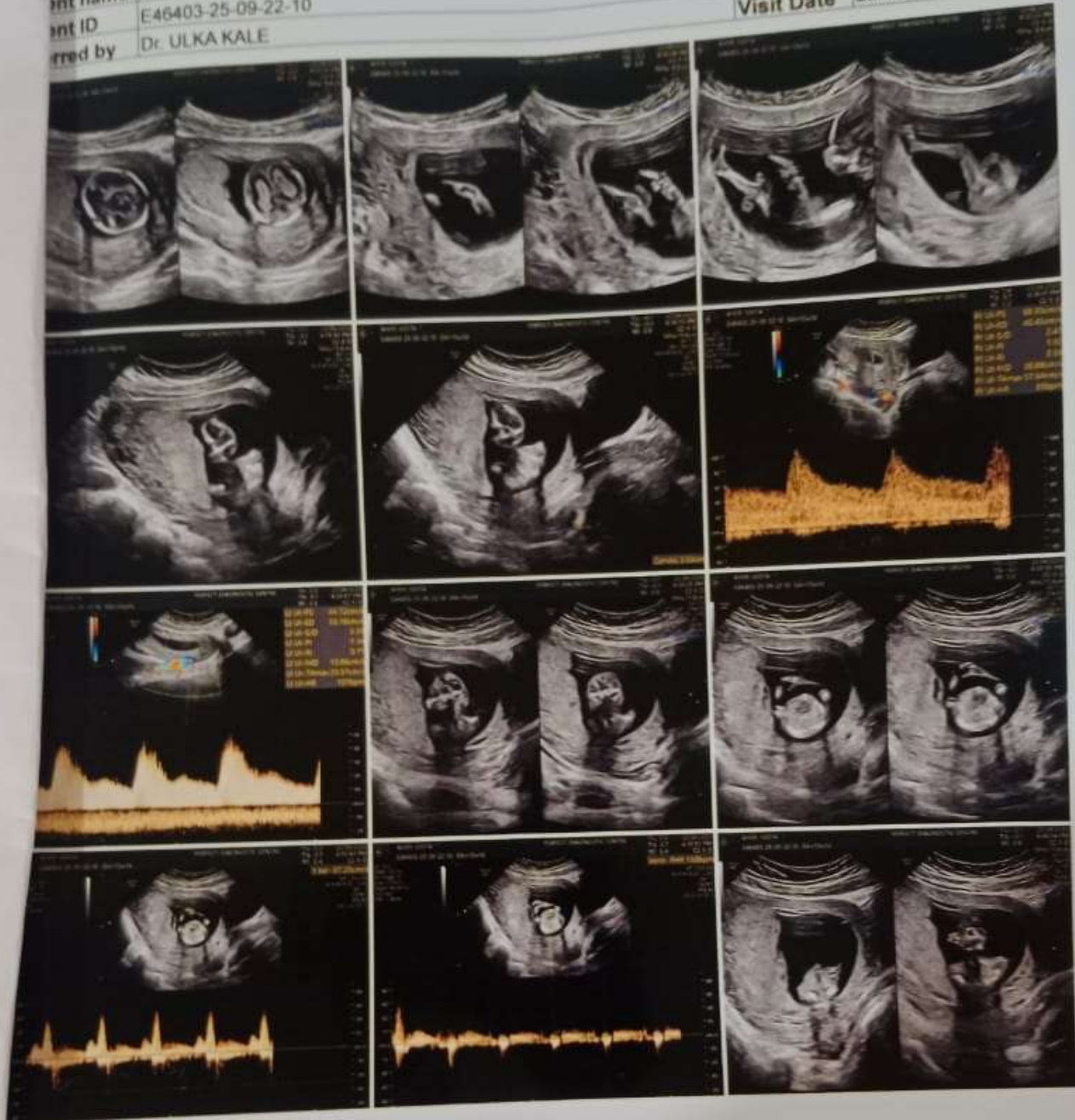

ने,
*
रोळ
रीस
सन
गरी
च्या
गाहे.
फ्री

जी,
ळा,

सेल
ास्त

ाठी
सून
तेल
ला
णी

गरीदरपणात होणारे सामान्य बदल..

Patient name Mrs. AHER GEETA
Patient ID E40403-25-09-22-10
Referred by Dr. ULKA KALE

Age/Sex 20 Years / Female
Visit No 1
Visit Date 22/09/2025



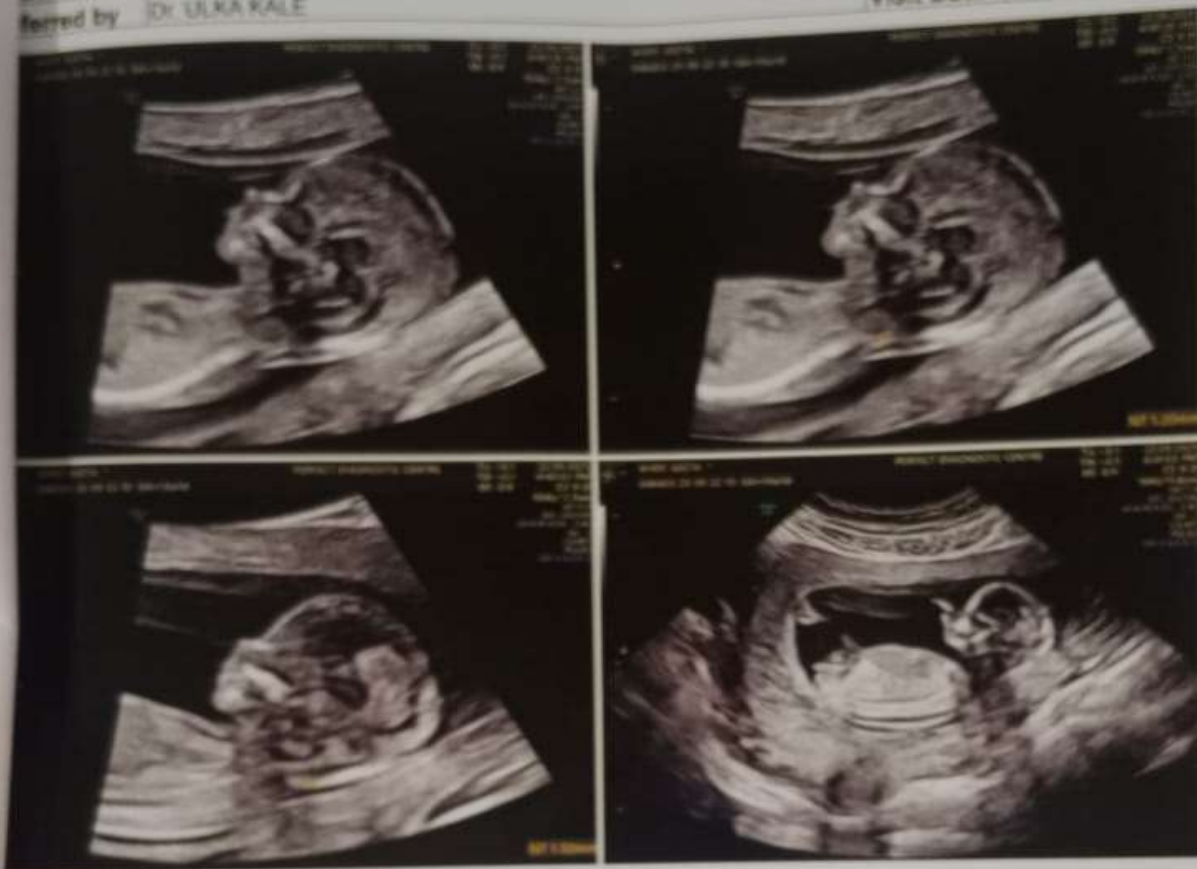

न,
*
गोळ
गीम
सन
गरी
व्या
गाहे.
फ्री

जी,
ळा,

सेल
स्त

ठी

सुन

ेल

ला

णी



Perfect Diagnostic Centre

Sonography | Colour Doppler | Digital X-Ray | Digital OPG

Dr. Vijay Jadhav MD (Radiodiagnosis) | Dr. Priti Jadhav DMRD, DNB (Radiodiagnosis)

Patient name	Mrs. AHER GEETA	Age/Sex	20 Years / Female
Patient ID	E46403-25-09-22-10	Visit No	1
Referred by	Dr. ULKA KALE	Visit Date	22/09/2025
LMP Date	22/06/2025 LMP EDD: 29/03/2026[13W 1D] | C-EDD: 25/03/2026[13W 5D]		

OB - First Trimester Scan Report

Real time B-mode ultrasonography of gravid uterus done.

Route: Transabdominal

Single intrauterine gestation

Maternal

Cervix measured 3.53 cms in length.

Right uterine PI : 1.02.

Left uterine PI : 1.34.

Mean PI : 1.18 (20%ile)

Fetus

Survey

Placenta - Fundoposterior

Liquor - Normal

Fetal activity present

Cardiac activity present

Fetal heart rate - 157 bpm

Biometry(Hadlock)

CRL - 78.6 mm(13W 5D)

Aneuploidy Markers

Nasal Bone : Present

Nuchal translucency : 1.5 mm Normal.

Ductus venosus : Normal flow.

Tricuspid regurgitation : Absent.

Fetal doppler

Ductus Venosus PI : 0.87

Fetal Anatomy

Fetal skull seen. Midline echo and choroid plexuses filling the lateral ventricles are seen. Vertebral bodies demonstrated. Both orbits appear normal. The retronasal triangle is seen. Heart appears in the mid position. Stomach appears normal. Bladder appears normal. Both the hands and feet are seen.

Impression

Intrauterine gestation corresponding to a gestational age of 13 Weeks 5 Days

Gestational age assigned as per biometry (CRL) EDD 25-03-2026

SUGGEST: DOUBLE MARKER TEST, ANOMALY SCAN AT 19-20 WEEKS

(All measurements including estimated fetal weight are subject to statistical variation. Not all congenital anomalies can be ruled out in USG.)


Dr. Vijay Jadhav, MD
Registration No. 2005/02/01248

Page #1 - 22/09/25 05:18 PM

Shop No. 2 & 3, Bhaishree Chambers, Near Kamgar Chowk, Opp. ADCA Ground, Beside MLA Zambad Bungalow,
N-2, CIDCO, Aurangabad. For Appointments Call : Ph. (0240) 2480226, Mobile No. 08149458244