QURA DIAGNOSTICS
AND RESEARCH CENTRE

info@quradiagnostics.com
quradiagnostics.com
0755-4927222, +91 7477228888

Plot No-4,
Chuna Bhatti Kolar Road,
Bhopal - 462016

Patient name	Mrs. REETIKA JHA		
Patient ID	25005673	**Age/Sex**	27 Years / Female
Referred by	Dr. PUJA SINGH	**Visit no**	2
LMP date	26/06/2025	**Visit date**	11/10/2025
		LMP EDD	02/04/2026

OB - 2/3 Trimester Scan Report

Indication(s)

FOR LATE NT/NB SCAN

Real time B-mode ultrasonography of gravid uterus done.

Route: Transabdominal

Single intrauterine gestation

Maternal

Cervix measured 3.60 cm in length.

Right Uterine	0.84	(4%)
Left Uterine	0.97	(9%)
Mean PI	0.905	(5%)

Fetus

Survey

Placenta - Anterior

Liquor - Normal

Fetal activity present

Cardiac activity present

Fetal heart rate - 148 bpm

Biometry(Hadlock)

BPD 34 mm 16W 4D (87%ile)	HC 119 mm 15W 4D (62%ile)	AC 96 mm 15W 5D (63%ile)	FL 17 mm 15W (40%ile)
5% 50% 95%	5% 50% 95%	5% 50% 95%	5% 50% 95%

CRL - 99 mm(15W 6D)

Cephalic index - 81 Range 75-85%

BSOB ratio - 0.27 mm

Aneuploidy Markers

Nasal Bone : 4.1 mm - Ossified

Nuchal translucency : 1.9 mm Normal.

Ductus venosus : No "a" wave reversal.

Tricuspid regurgitation : No tricuspid regurgitation noted.

SAVE GIRL CHILD
EMERGING DIAGNOSTIC CENTRE OF MADHYA PRADESH
AT FMPCCI - 5th OUTSTANDING ACHIEVEMENT AWARD 2017-18
BEST DIAGNOSTIC & IMAGING CENTRE IN MADHYA PRADESH
by WORLDWIDE ACHIEVERS INTERNATIONAL HEALTHCARE SUMMIT & AWARDS, 2017

QURA DIAGNOSTICS
AND RESEARCH CENTRE

info@quradiagnostics.com
quradiagnostics.com
0755-4927222, +91 7477228888

Plot No-4,
Chuna Bhatti Kolar Road,
Bhopal - 462016

Patient name	Mrs. REETIKA JHA	**Age/Sex**	27 Years / Female
Patient ID	25005673	**Visit no**	2
Referred by	Dr. PUJA SINGH	**Visit date**	11/10/2025
LMP date	26/06/2025	**LMP EDD**	02/04/2026

Fetal Anatomy

Fetal head appears normal.

Fetal neck appeared normal.
Detailed evaluation of spine not done due to fetal position.
Detailed evaluation of fetal face not done in the routine scan.
Both lungs appeared normal
Heart appeared normal
Abdominal situs appeared normal.
Stomach,small bowel are visualised and appears normal.
Both kidneys and bladder appeared normal.
Detailed evaluation of extremeties is difficult due to advanced gestation and fetal position

Fetal doppler

DuctusVenosus PI 0.66 (29%)

Impression

Single **viable Intrauterine** gestation corresponding to a gestational age of **15 Weeks 2 Days**
Gestational age assigned as per LMP
Placenta - Anterior
Liquor - Normal

DR. SOMYA DWIVEDI
MBBS,M.D. RADIODIAGNOSIS
Fellow in Fetal Imaging
I.O.T.A Certified for Women Imaging
FMF-UK Certified for NT scan ,Pre-Eclampsia screening,Fetal abnormalities & Fetal Echo
Advanced course I.S.U.O.G. for obstetric imaging
Reg. No.: MP-14794

Disclaimer

I DR SOMYA DWIVEDI,DECLARE THAT WHILE CONDUCTING USG ON MRS.REETIKA JHA, I HAVE NEITHER DETECTED NOR DISCLOSED THE SEX OF HER FETUS TO ANYONE IN ANY MANNER.This is not anomaly /Fetal Echo and is only a professional opinion and not final diagnosis.It should be clinically interpreted by clinician.The report is not valid for medicolegal purposes.In case of tying error inform signing authority.

SAVE GIRL CHILD.

EMERGING DIAGNOSTIC CENTRE OF MADHYA PRADESH
AT FMPCCI - 5th OUTSTANDING ACHIEVEMENT AWARD 2017-18
BEST DIAGNOSTIC & IMAGING CENTRE IN MADHYA PRADESH
by WORLDWIDE ACHIEVERS INTERNATIONAL HEALTHCARE SUMMIT & AWARDS, 2017

QURA DIAGNOSTICS
AND RESEARCH CENTRE

info@quradiagnostics.com
quradiagnostics.com
0755-4927222, +91 7477228888

Plot No-4,
Chuna Bhatti Kolar Road,
Bhopal - 462016

Patient name	Mrs. REETIKA JHA	Age/Sex	27 Years / Female
Patient ID	25005673	Visit no	1
Referred by	Dr. PUJA SINGH	Visit date	10/09/2025
LMP date	25/06/2025	LMP EDD	02/04/2026

OB - Early pregnancy Scan Report

Indication(s)
FOR EARLY OBSTETRIC SCAN
Real time B-mode ultrasonography of gravid uterus done.
Route: Transvaginal
Intrauterine gestation

Maternal
Cervix measured 3.40 cm in length

Fetus

Survey
Gestational Sac seen. Sac margins appeared regular
Gestational sac measured 60 mm.
Yolk sac present
Yolk sac measured 3 mm
Embryo seen
Fetal activity present
Cardiac activity present
Fetal heart rate 166 bpm

Biometry(Hellmann,Kobayashi,Hadlock, Unit: mm)

GSac 60, 12W 1D
CRL 47, 11W 2D

Impression
Intrauterine viable gestation corresponding to a gestational age of **10 Weeks 6 Days**
Gestational age assigned as per LMP

DR. SOMYA DWIVEDI
MBBS,M.D. RADIODIAGNOSIS
Fellow in Fetal Imaging
I.D.T.A Certified for Women Imaging
FMF-UK Certified for NT scan ,Pre-Eclampsia screening,Fetal abnormalities & Fetal Echo
Advanced course I.S.U.O.G. for obstetric imaging
Reg. No. MP-14784

Disclaimer

Page #1 : 10/09/25 07:56 PM

EMERGING DIAGNOSTIC CENTRE OF MADHYA PRADESH
AT FIMTOS 1ST OUTSTANDING ACHIEVEMENT AWARD 2017-18

BEST DIAGNOSTIC & IMAGING CENTRE IN MADHYA PRADESH
BY WORLDWIDE BUSINESS INTERNATIONAL HEALTHCARE SUMMIT & AWARDS, 2017

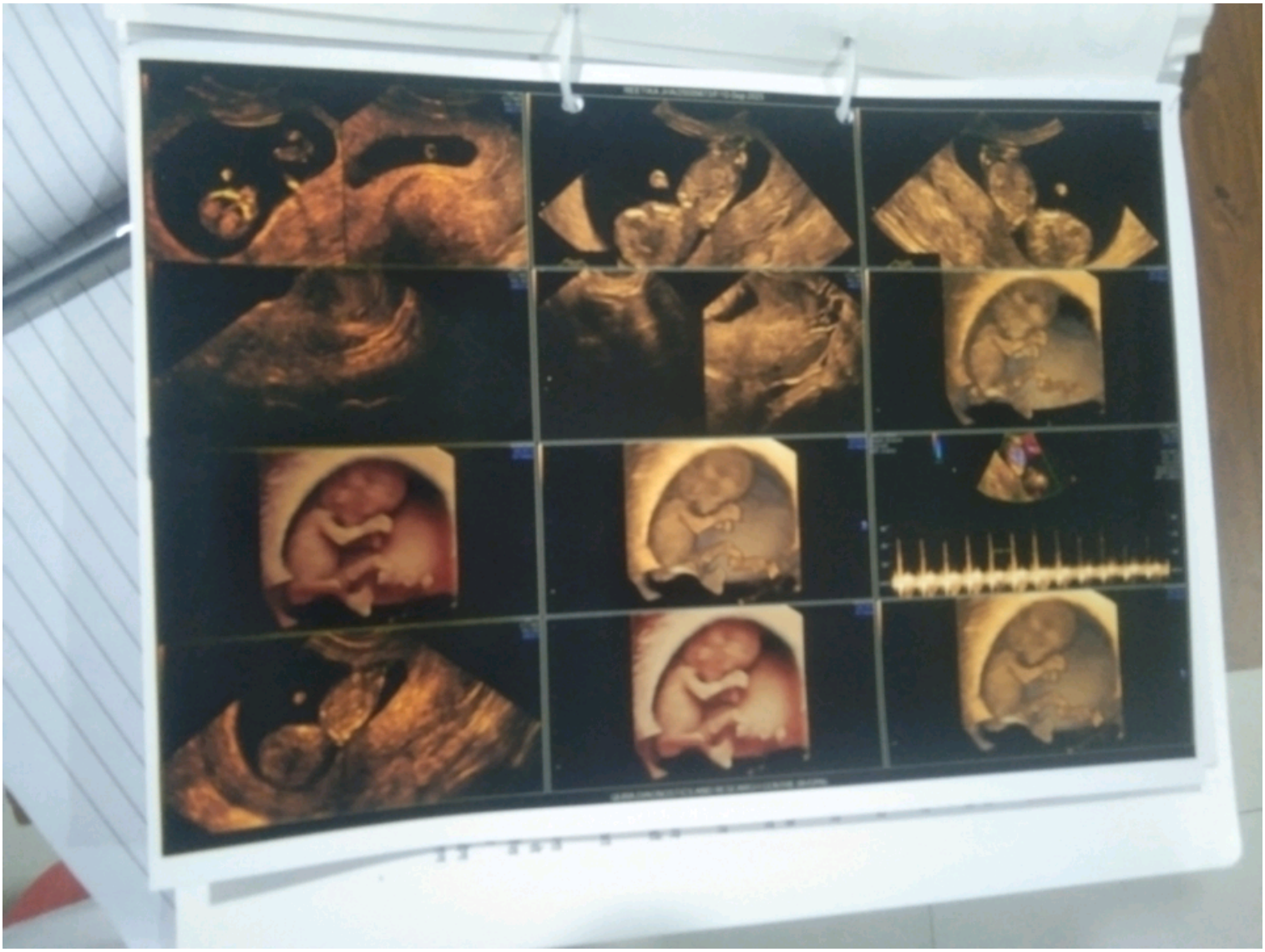

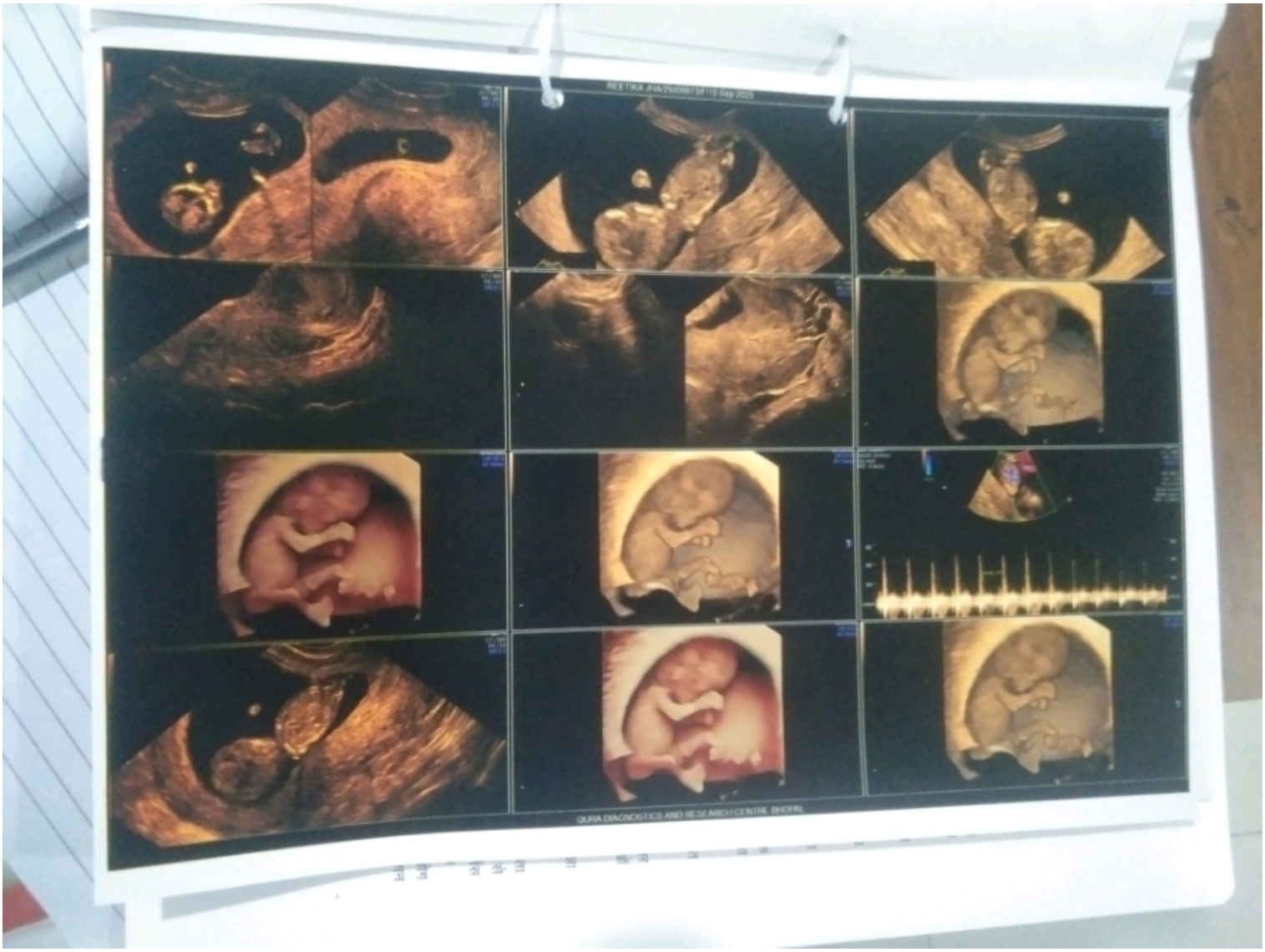
REETIKA JHA/25/0096734/15 Sep 2025
QURA DIAGNOSTICS AND RESEARCH CENTRE BHOPAL