

श्रीहरी सोनोग्राफी सेंटर

डॉ. देव्यानी बावनकर

MBBS, MD (Radio-Diagnosis)

Reg. No. : 2014/06/2714

वेळ : सकाळी 10 ते सायं. 6 पर्यंत
(दर रविवार आणि बुधवार)

NAME : MRS. SARITA NANNAWARE
AGE / SEX : 30 YRS / FEMALE.
REF. BY : DR. S.DODAKE
EXAMINATION : USG - OBSTETRIC (NT SCAN)
DATE : 12 / 10 / 2025

SONOGRAPHY OF GRAVID UTERUS

Single viable intrauterine fetus with variable presentation at the time of examination.
Fetal movements and cardiac pulsations are well appreciated.
Fetal Heart Rate: 145 Beats/ min.

LMP: 16/07/2025

According to LMP the gestational age corresponding to 12 Weeks 4 Days.

EDD according to LMP: 22/04/2026

The crown rump length measures 6.5 cm corresponding to 12 Weeks 6 Days

Expected date of delivery (E.D.D) according to this ultrasound examination is 20/04/2026

NT: 1.9 mm

Nasal bone is ossified.

Ductus venosus flow is normal.

Placenta: Location: Anterior, Maturity Grade: 0

Placental thickness appears normal.

Fetal cerebral hemispheres, ventricles, spine, stomach and limbs appear normal.

There are no obvious gross congenital anomalies detected.

Liquor is adequate for gestational age.

Cervix length is adequate and measures 3.5 cm. No obvious evidence of cervical incompetence.

Internal os closed during examination.

Uterine artery screening Doppler study shows mean PI: 1.0

Opinion:

- Single viable intrauterine fetus with variable presentation at the time of examination.
- The average sonic maturity of fetus corresponds with 12 weeks 6 days.

Advice-Double marker study.

Declaration:- I have neither detected nor disclosed the sex of the fetus of pregnant women to anybody as laid in rule 10 (1A)

Note :-

- 1) This is a Professional Opinion only and not the final Diagnosis.
- 2) No ultrasonography finding is pathognomic, all findings are only suggestive, hence they should be reviewed with the relevant clinical examination & relevant investigations before embarking upon the final Diagnosis and proceeding for Management (Medical or Surgical)
- 3) Not all gross congenital anomalies of fetus are apparent during scanning due to difficult & variable position attained by the fetus. Hence this USG scan cannot exclude all gross congenital fetal anomalies. Fetal cardiac anomalies are not included, ask for fetal echocardiography whenever suspected.
- 4) Whenever suspect congenital anomalies, ask for targeted scan along with serum alpha fetoprotein estimation.
- 5) In case of Disparity between clinical and Sonographic/X-ray findings, please send patient again for review.
- 6) This report is not valid for medico legal purposes.

Dr. Devyani Bawankar

MBBS, MD

Consultant Radiologist

FACILITIES ✦ ABDOMINAL & PELVIC SONOGRAPHY ✦ COLOUR DOPPLER STUDY ✦ OBSTETRIC SONOGRAPHY
✦ OVULATION / FOLLICULAR STUDY ✦ TRANSVAGINAL SONOGRAPHY ✦ SMALL PART SONOGRAPHY

- ❶ चिमुर् : प्लॉट नं. 24, नुतन आदर्श कॉलनी, फिनिक्स कम्युटरच्या बाजूला, बस स्टॅण्ड जवळ, चिमुर् - 442903. मो. 9028258737
- ❷ नागपूर : ए. जे. टावर, प्लॉट नं. 4, प्रगती सभागृहाच्या समोर, दिघोरी चौक, उमरेड रोड, नागपूर.
वेळ : सकाळी 11 ते 2 पर्यंत, सायं. 7 ते 9 पर्यंत



SHRIHARI SONOGRAPHY CENTRE

ID	12102025-025905PM	Name	NANNAWARE 30 SARITA DR.S.DODKE
Date of Birth(Age)		Gender	
Indication		Exam Date	12-10-2025
Diag. Physician	Ref. Physician	Operator	

OB

LMP	16-07-2025	GA(LMP)	12w4d	EDD(LMP)	22-04-2026	Gravida	Para
Composit GA	Average	GA(AUA)	12w6d	EDD(AUA)	20-04-2026	Ectopic	Aborta

Fetal Biometry

	m1	m2	m3	GA	GP
CRL	6.50	6.50		cm Last 12w6d (11w5d~13w6d) HADLOCK	61.0% HADLOCK

Fetal Cranium

	m1	m2	m3	GA	GP
NT	1.96	1.96	1.66	1.27 mm Max	
IT	2.35	2.27	2.35	mm Max	
NB	0.25	0.30	0.26	0.25 cm Last	18.7% SONEK



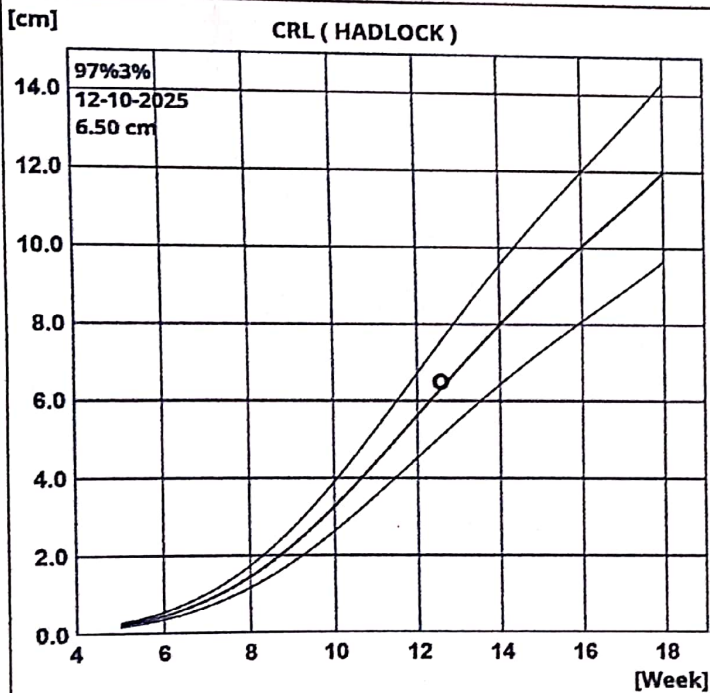

Diag. Physician:

Operator:

Exam

Accession #
Exam Date
Description
Operator

Name
Birth Date
Gender

12102025-025905PM
NANNAWARE 30 SARITA DR.S.DODKE

12-10-2025

