103 MRS KAMNA SHARMA

104 Miss Sneha KUTUR

DOB - 29/10/2000
weight - 53 kg
height - 4.8



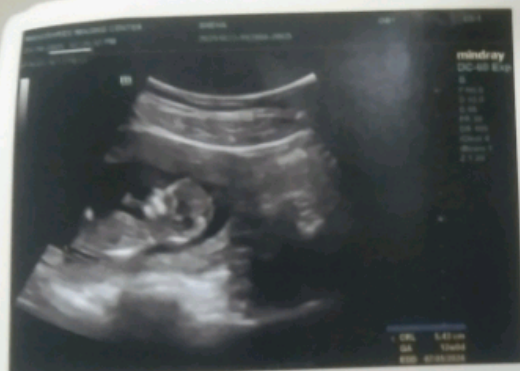

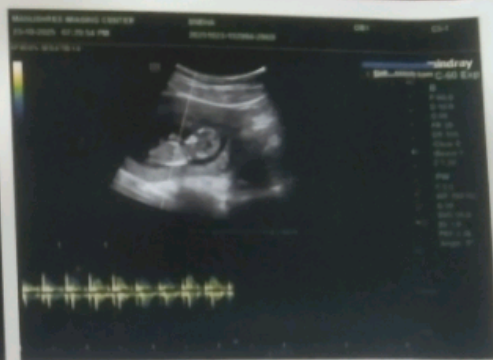

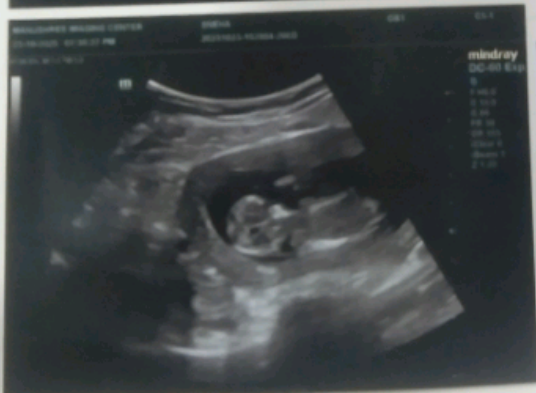

MANUSHREE IMAGING CENTRE

Dr. Mayank Ujjaliya
MD Radiodiagnosis
Reg. No. MP-16150
Ex. Consultant Radiologist
Barnat Hospital, Bhopal
Ex. SR PGIMER Chandigarh
Ex. Consultant Star Hospital, Ahmedabad

Pt. Name	MRS. SNEHA XUSS	Age/Sex	25 Years / Female
Ref. By	DR. PUJA SINGH	Date	24/10/2025

USG OBSTETRICS NINE/EARLY ANOMALY SCAN

LMP- 05.07.2025 GA LMP- 15w6d.

Findings:

Single intrauterine gestation seen.

Changing lie and presentation.

Placenta -Anterior.

CRL- 54 mm corresponding to 12w0d.

Fetal heart rate 170 b/min.

Internal os is closed. Cervical length 4.3 cm.

First trimester anomaly scan

Nasal bone - present

Nuchal translucency (NT) measures - 1.1 mm (normal).

Normal ductus venosus waveform with positive 'a' wave.

Right uterine artery PI-1.76. Left uterine artery PI-1.47. Mean PI-1.61 (normal).

IMPRESSION: Ultrasound findings are suggestive of single live intra-uterine pregnancy. The approximate gestational age is around 12w0d.

EDD by USG-08.05.2026

I, Dr. Mayank Ujjaliya, MD declare that while conducting USG, I have neither declared nor disclosed the sex of her fetus to anybody in any manner.

DR. MAYANK UJJALIYA
MD (MP-16150)

Shop No. 4, Cl Square, Kolar Road, Bhopal
Ph.: 0755-3597661, 9303614620

Timing : 9:00 am to 9:00 pm
Sunday : 10:00 am to 12:00 pm

This report is not valid for medico legal purpose

