

① Mrs. Bhuneshwar
Patel

Age - 32 y/f

Double Marked

DOB - 23/3/1992

LMP - 28/7/2025

Height - 5'4"

Weight - 68 Kg



समाधान Diagnostics



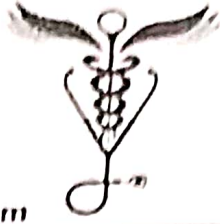

Jagwan's Complex, Plot No. -17, 481/49, Krishna Talkies Road,
Opposite Ayodhya Dairy, Maltri Nagar, Rissal, Bhilal (Chhattisgarh)
0788-4903981 +91 7724814375 samadhandiagnostics@gmail.com

NAME: MRS. BHUNESHWARI 32 Y/F
REF: DR. MANASI GULATI

DATE: October 28, 2025

USG OBSTETRICS:

LMP: 28.07.2025

EGA: 13 wks 1 day

EDD by LMP: 04.05.2026

A single smooth intrauterine gestational sac is seen.

A single foetus is seen inside.

Cardiac activity present. FHR: 157 bpm.

Placenta forming posteriorly, reaching the os at scan.

There is no evidence of any sac separation or bleed noted.

Internal os is closed. There is no obvious adnexal pathology seen.

Cervical length: 37 mm

N.T: 1.4 mm

N.B: seen

CRL: 73.8 mm

This corresponds to 13 wks 3 days

EDD by USG: 02.05.2026

Ductus venosus waveform is normal (Triphasic spectral waveform).

Uterine artery Doppler mean PI of 0.56

IMPRESSION.

A single live intrauterine pregnancy of gestational age of 13 wks 3 days. Placenta forming posteriorly, reaching the os at scan.

I, Dr Manish Bhandari the undersigned declare that while conducting ultrasonography/image scanning on Mrs. Bhuneshwari have neither detected nor disclosed the sex of her foetus to anybody in any manner.

DR. MANISH BHANDARI
MBBS, DMRE
(RADIOLOGIST)

DR. SAMIR KATHALE
MBBS, DNB (Radiodiagnosis), MNAMS
Certifications and Training in Fetal Imaging,
Fetal Echocardiography & Fetal Therapy.

This is only a professional opinion and not the final diagnosis and should be correlated with clinical and other parameters.

Antenatal Invasive Procedures - Amniocentesis, Chorionic Villus Sampling, Amnioreduction, Genetic Counselling, Newborn Screening etc...

- | | | | |
|-------------------------------|----------------------|----------|---------------------------|
| • FETAL ECHO CARDIOGRAPHY | • RENAL DOPPLER | • FNAC | • COMPLETE PATHOLOGY LAB |
| • एन.टी. स्कैन (NT-SCAN) | • CAROTID DOPPLER | • BIOPSY | INCLUDING HORMONES |
| • एनॉमली स्कैन (ANOMALY SCAN) | • THYROID ULTRASOUND | • E.C.G. | • ALL TYPES OF SONOGRAPHY |
| • MUSCULO SKELETAL SONOGRAPHY | | | |