

1/11/25

① Mrs. Lakeshwari Verma
Age - 32 y/o

Double Marker

DOR - 9/8/1993

LMP - 4/8/2025

Height - 5 feet

Weight - 45 kg

② Mrs. Mallika Bansi



समाधान Diagnostics



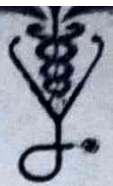

Jagwan's Complex, Plot No. -17, 481/49, Krishna Talkies Road,
Opposite Ayodhya Dairy, Maltri Nagar, Risali, Bhillai (Chhattisgarh)
☎ 0788-4903981 ☎ +91 7724814375 ✉ samadhandiagnostics@gmail.com

NAME: MRS. LAKESHWARI VERMA 32 Y/F DATE: November 1, 2025
REF: DR. MANASI GULATI

USG OBSTETRICS:

LMP: 04.08.2025 EGA: 12 wks 5 days EDD by LMP: 11.05.2026

A single smooth intrauterine gestational sac is seen.

A single foetus is seen inside.

Cardiac activity present. FHR: 171 bpm.

Placenta forming fundus - anteriorly.

There is no evidence of any sac separation or bleed noted.

Internal os is closed. 35 mm right corpus luteal cyst.

Cervical length: 40 mm

N.T: 1.1 mm

N.B: seen

CRL: 59.5 mm

This corresponds to 12 wks 3 days

EDD by USG: 13.05.2026


Ductus venosus waveform is normal (Triphasic spectral waveform).

Uterine artery Doppler mean PI of 0.60

IMPRESSION.

A single live intrauterine pregnancy of gestational age of 12 wks 3 days.

I, Dr Manish Bhandari the undersigned declare that while conducting ultrasonography/image scanning on Mrs. Lakeshwari have neither detected nor disclosed the sex of her foetus to anybody in any manner.


DR. MANISH BHANDARI
MBBS, DMRE
(RADIOLOGIST)

DR. SAMIR KATHALE
MBBS, DNB (Radiodiagnosis), MNAMS
Certifications and Training in Fetal Imaging,
Fetal Echocardiography & Fetal Therapy.

This is only a professional opinion and not the final diagnosis and should be correlated with clinical and other parameters.

ve Procedures - Amniocentesis, Chorionic Villus Sampling, Amnioreduction, Genetic Counselling, Newborn Screening etc.

CARDIOGRAPHY (NT-SCAN) (ANOMALY SCAN) FETAL SONOGRAPHY	• RENAL DOPPLER • CAROTID DOPPLER • THYROID ULTRASOUND • FETAL ABNORMALITIES	• FNAC • BIOPSY • ECC	• COMPLETE PATHOLOGY LAB INCLUDING HORMONES
-----------------------------------------------------------------	---------------------------------------------------------------------------------------	-----------------------------	------------------------------------------------