Raodeo Maternity & Childrens Hospital
205, Sector-B, Infront of N-1 garden, Near Radha-Krishna Mandir, Jalgaon
Road, Cideo, N-1.
Aurangabad
Phone No: 02402472448,6450108

Patient ID: 2025100019
Name: Mrs. sonali more
Age: 33 Y
Sex: F

Ref By: SELF
Study: OBSTETRIC 1
Examined By: Dr. RUPALI RAODEO MD



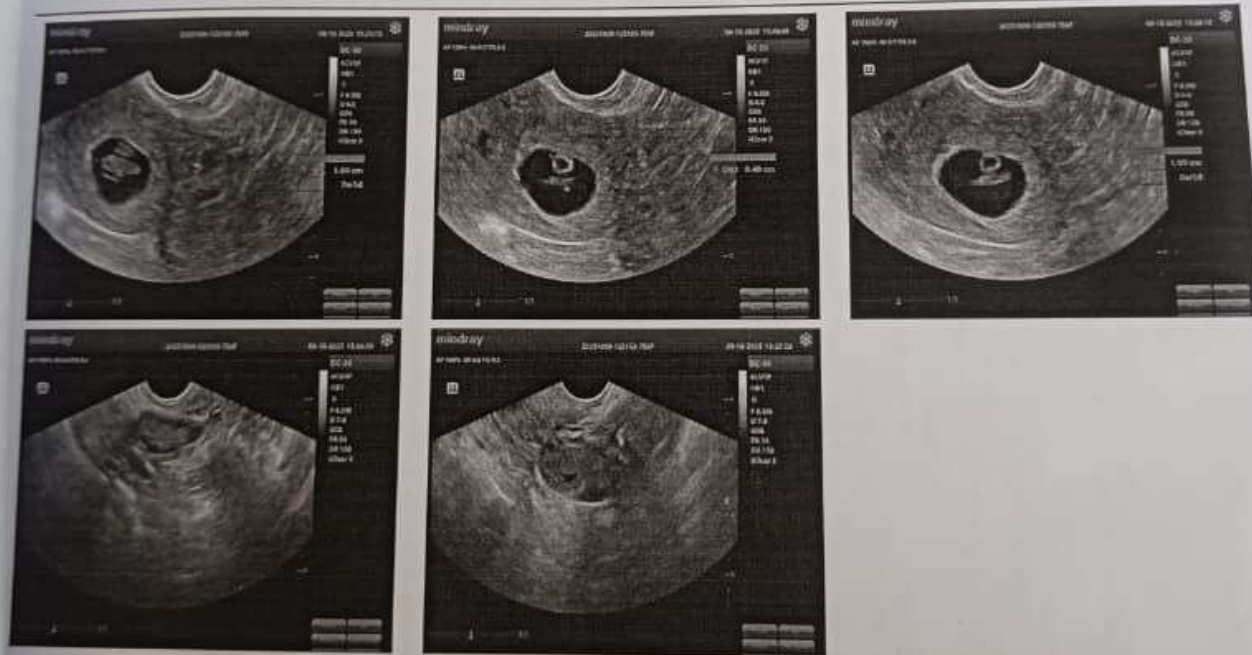

RAODEO MATERNITY & CHILDREN'S HOSPITAL

Dr. Rupali Raodeo
M.D. (Gold medalist, Mumbai)
D.N.B., F.C.P.S., D.G.O.
Gynaecologist

205, Sector-B, N-1 Cidco,
Jalgaon road, Aurangabad
Ph. 0240-2481108, 2953111

ULTRASOUND REPORT

Name: Sonali more
Age: 33

Date: 9-10-25

Gestation: Single/Multiple

Gestational Sac:

MSD: 20 mm:

6.1 WKS:

Fetal pole:

Crown-Rump Length:

10.4 mm:

7.1 WKS:

Fetal cardiac activity:

Yolk sac:

Right Ovary:

Left Ovary:

Cervical breadth:

Cervical length:

Adnexa:

Opinion:

SLUG of 7.1 wks

Dr. Rupali Raodeo