

Name: GAWADE, DIKSHA SAURABH
Pat. ID: E19714-25-11-09-6

Date of Exam: 09.11.2025
Exam Type: Page 1/9

Indication: DATING SCAN

DOB:
Perf. Phys.
Ref. Phys.
Sonogr.
Sex: Female

LMP: 03.08.2025

DOC:
GA(LMP) 14w0d
GA(AUA) 13w4d

EDD(LMP) 10.05.2026
EDD(AUA) 13.05.2026

G
P
Ab
Ec

EFW (Hadlock)

AC/BPD/FL/HC

Value

Range

Age

Range

GP

Hadlock

2D Measurements AUA EFW

Value

m1

m2

m3

Meth.

GP

Age

CRL (Hadlock) ☒

7.49 cm

7.49

avg.

27.5% 13w4d

- Foetal movements and cardiac pulsations are normal.
- Nuchal tranlucency is 1,0 mm
- Foetal nasal bone is well developed
- Cervix is long. Internal os is closed
- No obvious foetal anomalies at this stage,normal growth.
- Ductus venosus flow normal ,no evidence of tricuspid regur

I, Dr. R. M. Deshpande, declare that while conducting Ultrasonography on above patient I have not disclosed sex of her baby to anybody in any manner.

DR. R. M. DESHPANDE

G. M. D.
AL TAN



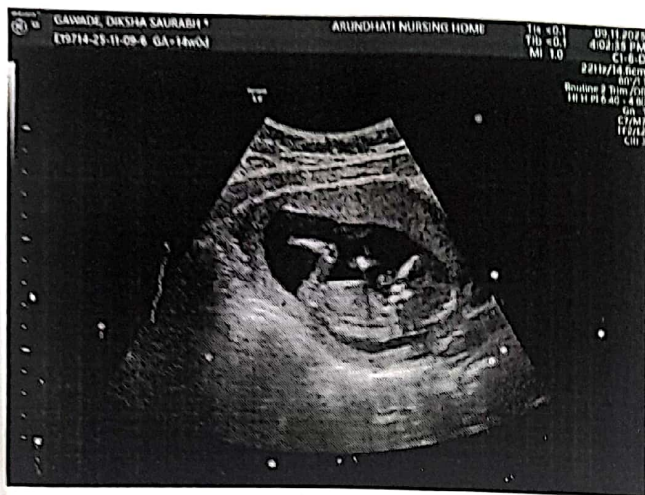

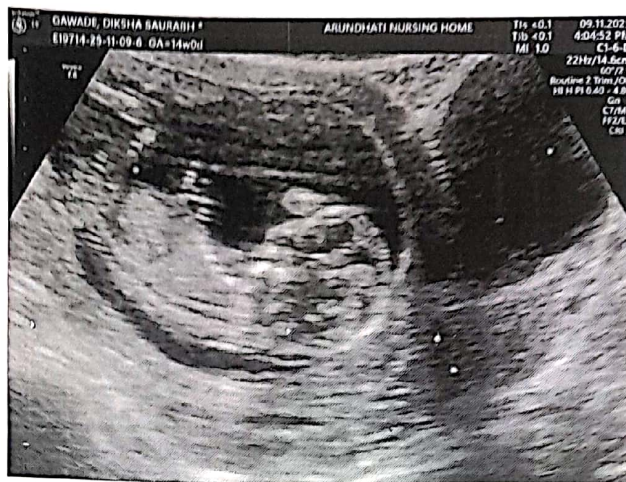

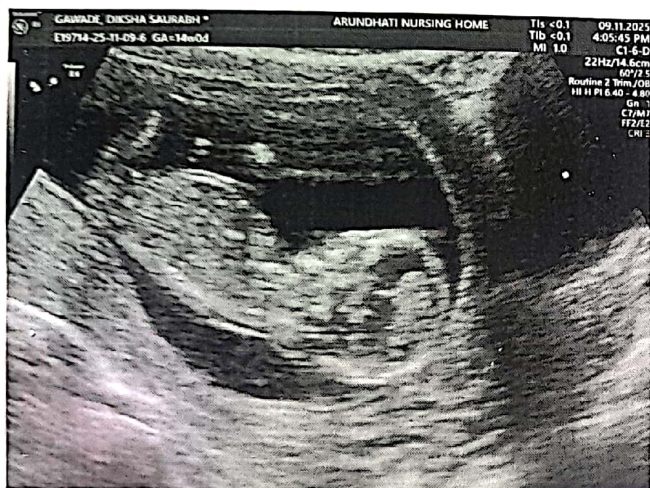

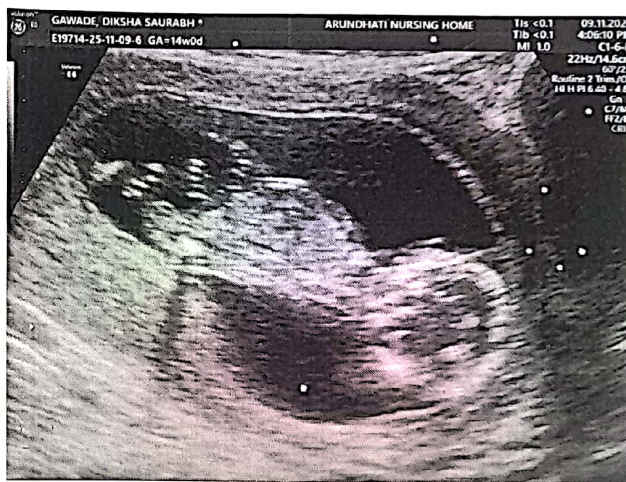

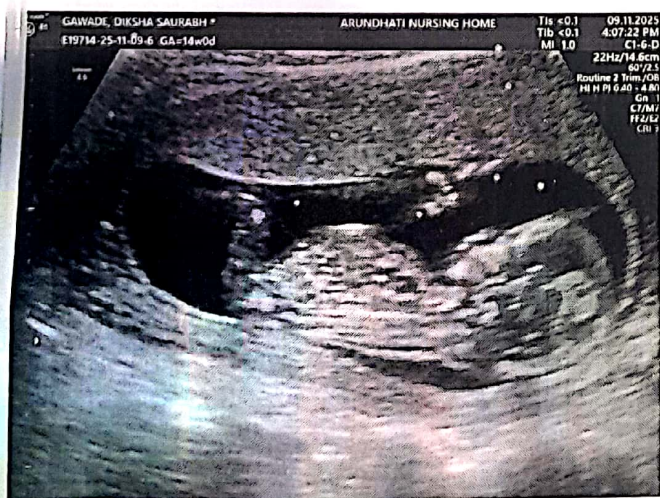

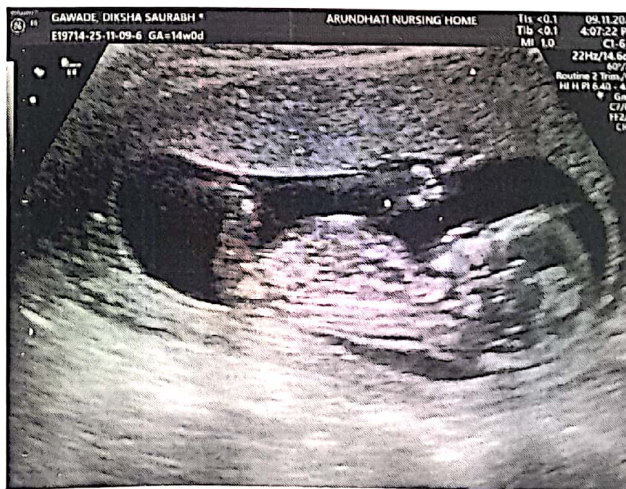

Dr. Rajeev K. Desh
MBBS, M.D.
Gynecology
Reg. No. 467
ALTAN

Name **GAWADE, DIKSHA SAURABH**
Pat. ID **E19714-25-11-09-6**DOB **Sex Female**

Perf. Phys.

Ref. Phys.

Sonogr.

Indication **DATING SCAN**LMP **03.08.2025**

DOC

GAL(LMP)

14w0d

GA(AUA)

13w4d

EDD(LMP)

10.05.2026

EDD(AUA)

13.05.2026

G

Ab

P

Ec

EFW(Hadlock)

Value

AC/BPD/FL/HC

Range

Age

Range

GP

Hadlock

2D Measurements AUA EFW

Value

m1

m2

m3

Meth.

GP

Age

CRL (Hadlock)

7.49 cm

7.49

avg.

27.5% 13w4d

- Foetal movements and cardiac pulsations are normal.
- Nuchal translucency is 1,0 mm
- Foetal nasal bone is well developed
- Cervix is long. Internal os is closed
- No obvious foetal anomalies at this stage, normal growth.
- Ductus venosus flow normal, no evidence of tricuspid regurg

I, Dr. R. M. Deshpande, declare that while conducting Ultrasonography on above patient I have not disclosed sex of her baby to anybody in any manner.

DR. R. M. DESHPANDE

Tatung College Road, Phatodi
Reg. No 46792