

Q. NO.

Name of P4

A

63.

Mrs. DIVYA
PALLWAL

2

F

DOB — 09/03/1997

Weight — 72.55

Height — 5.4

Mobile No.

अंकिता विजयवर्गीय

बी. एस., डी. एस. आर. डी

आई. फैलोशिप :

हॉस्पिटल, मुंबई

हॉस्पिटल, मुंबई

गोलाबिस्ट :

हॉस्पिटल, नोएडा

बी. हॉस्पिटल, दिल्ली

हॉस्पिटल लिमिटेड, कानपुर

गाल नेहरू कैंसर हॉस्पिटल, भोपाल

DR. ANKITA VIJAYVARGIYA

MBBS, DMRD

FMF Certified from

Fetal Medicine Foundation

Reg. No. MP-8932

MRI FELLOWSHIPS :

• NANAATI HOSPITAL, MUMBAI

• HINDUJA HOSPITAL, MUMBAI

FORMER RADIOLOGIST AT:

• FORTIS HOSPITAL, NOIDA

• G.T.B HOSPITAL, DELHI

• REGENCY HOSPITAL LTD, KANPUR

• JAWAHAR LAL NEHRU CANCER HOSPITAL, BHOPAL

PATIENT'S NAME : MRS.DIVYA

AGE/SEX : 29Y/F

REF. BY : DR. PUJA SINGH (MBBS,DGO)

DATE : 09.11.2025

OBSTETRIC USG (EARLY ANOMALY SCAN)

LMP: 01.08.2025

GA(LMP):14wk 3d

EDD : 08.05.2026

- Single live fetus seen in the intrauterine cavity in variable presentation. ✓
- Spontaneous fetal movements are seen. Fetal cardiac activity is regular and normal & is 154 beats /min. ✓
- PLACENTA: is grade I, posterior with lower edge just reaching upto internal os. ✓
- LIQUOR: is adequate for the period of gestation. ✓

Fetal morphology for gestation appears normal.

- Cranial ossification appears normal. Midline falx is seen. Choroid plexuses are seen filling the lateral ventricles. No posterior fossa mass seen. Spine is seen as two lines. Overlying skin appears intact.
- No intrathoracic mass seen. No TR. ✓
- Stomach bubble is seen. Bilateral renal shadows is seen. Anterior abdominal wall appears intact. ✓
- Urinary bladder is seen, appears normal. 3 vessel cord is seen.
- All four limbs with movement are seen. Nasal bone well seen & appears normal. Nuchal fold thickness measures 2.1 mm (WNL).
- Ductus venosus shows normal flow & spectrum with positive "a" wave (PI ~ 1.0) ✓

FETAL GROWTH PARAMETERS

BPD	29.3	mm	~	15	wks	2	days of gestation.
HC	106.6	mm	~	15	wks	1	days of gestation.
AC	90.6	mm	~	15	wks	2	days of gestation.
FL	14.8	mm	~	14	wks	3	days of gestation

Estimated gestational age is 15 weeks 0 days (+/- 1 week). EDD by USG : 04.05.2026

Estimated fetal weight is 108gm (+/- 16gm)

Internal os closed. Cervical length is WNL (37.1 mm).

- Baseline screening of both uterine arteries was done with mean PI ~ 0.965(WNL for gestation). ✓

PRESSION:

- Single, live, intrauterine fetus of 15 weeks 0 days +/- 1 week.
- Low lying placenta with lower edge just reaching upto internal os.
- Gross fetal morphology is within normal limits. Risk calculation for trisomies could not be done as fetus is large for criterion (CRL 45 - 84 mm).
- Follow up at 19-22 weeks for target scan for detailed fetal anomaly screening.

Declaration : I have neither detected nor disclosed the sex of the fetus to pregnant woman or to anybody. (It must be noted that detailed fetal anatomy may not always be visible due to technical difficulties related to fetal position, amniotic fluid volume, fetal movements, maternal abdominal wall thickness & tissue echogenicity. Therefore all fetal anomalies may not be detected at every examination. Patient has been counselled about the capabilities & limitations of this examination.)

(DR. ANKITA VIJAYVARGIYA)

hop No. 22/23, Lower Ground Floor (Basement) C.I. Square Mall, Kolar Road, Bhopal
Mob.:9648844111, 7379330099

अंकिता विजयवर्गीय

बी. एस., डी. एम. आर डी

आई. फैलोशिप :

हॉस्पिटल, मुंबई

हॉस्पिटल, मुंबई

गोलाजिस्ट :

हॉस्पिटल, नोएडा

डी. हॉस्पिटल, दिल्ली

हॉस्पिटल लिमिटेड, कानपुर

माल नेहरू कैंसर हॉस्पिटल, भोपाल

DR. ANKITA VIJAYVARGIYA

MBBS, DMRD

FMF Certified from

Fetal Medicine Foundation

Reg. No. MP-8932

MRI FELLOWSHIPS :

• NANA VATI HOSPITAL, MUMBAI

• HINDUJA HOSPITAL, MUMBAI

FORMER RADIOLOGIST AT:

• FORTIS HOSPITAL, NOIDA

• G.T.B HOSPITAL, DELHI

• REGENCY HOSPITAL LTD, KANPUR

• JAWAHAR LAL NEHRU CANCER HOSPITAL, BHOPAL

PATIENT'S NAME : MRS.DIVYA

REF. BY : DR. PUJA SINGH (MBBS,DGO)

AGE/SEX : 29Y/F

DATE : 09.11.2025

OBSTETRIC USG (EARLY ANOMALY SCAN)

LMP: 01.08.2025

GA(LMP):14wk 3d

EDD : 08.05.2026

- Single live fetus seen in the intrauterine cavity in variable presentation. ✓
- Spontaneous fetal movements are seen. Fetal cardiac activity is regular and normal & is 154 beats /min.
- PLACENTA: is grade I, posterior with lower edge just reaching upto internal os. ✓
- LIQUOR: is adequate for the period of gestation.

Fetal morphology for gestation appears normal.

- Cranial ossification appears normal. Midline falx is seen. Choroid plexuses are seen filling the lateral ventricles. No posterior fossa mass seen. Spine is seen as two lines. Overlying skin appears intact. ✓
- No intrathoracic mass seen. No TR. ✓
- Stomach bubble is seen. Bilateral renal shadows is seen. Anterior abdominal wall appears intact. ✓
- Urinary bladder is seen, appears normal. 3 vessel cord is seen. ✓
- All four limbs with movement are seen. Nasal bone well seen & appears normal. Nuchal fold thickness measures 2.1 mm (WNL).
- Ductus venosus shows normal flow & spectrum with positive "a" wave (PI ~ 1.0) ✓

FETAL GROWTH PARAMETERS

BPD	29.3	mm	~	15	wks	2	days of gestation.
HC	106.6	mm	~	15	wks	1	days of gestation.
AC	90.6	mm	~	15	wks	2	days of gestation.
FL	14.8	mm	~	14	wks	3	days of gestation

Estimated gestational age is 15 weeks 0 days (+/- 1 week). EDD by USG : 04.05.2026

Estimated fetal weight is 108gm (+/- 16gm)

Internal os closed. Cervical length is WNL (37.1 mm).

Baseline screening of both uterine arteries was done with mean PI ~ 0.965(WNL for gestation). ✓

PRESSION:

- Single, live, intrauterine fetus of 15 weeks 0 days +/- 1 week.
 - Low lying placenta with lower edge just reaching upto internal os.
 - Gross fetal morphology is within normal limits. Risk calculation for trisomies could not be done as fetus is large for criterion (CRL 45 – 84 mm).
- Follow up at 19-22 weeks for target scan for detailed fetal anomaly screening.

Declaration : I have neither detected nor disclosed the sex of the fetus to pregnant woman or to anybody. (It must be noted that detailed fetal anatomy may not always be visible due to technical difficulties related to fetal position, amniotic fluid volume, fetal movements, maternal abdominal wall thickness & tissue ecogenicity. Therefore all fetal anomalies may not be detected at every examination. Patient has been counselled about the capabilities & limitations of this examination.)

(DR. ANKITA VIJAYVARGIYA)

Shop No. 22/23, Lower Ground Floor (Basement) C.I. Square Mall, Kolar Road, Bhopal
Mob.:9648844111, 7379330099



10 Nov 2025

Dr ANKITA SONOGRAPHY CENTRE

Name : DIVYA, 29Y/F

USG
Tubo. I
T. foli
cap. R
Boucle
NTINE
DST. US

Name : DIVYA, 29Y/F

DR ANKITA SONOGRAPHY CENTRE

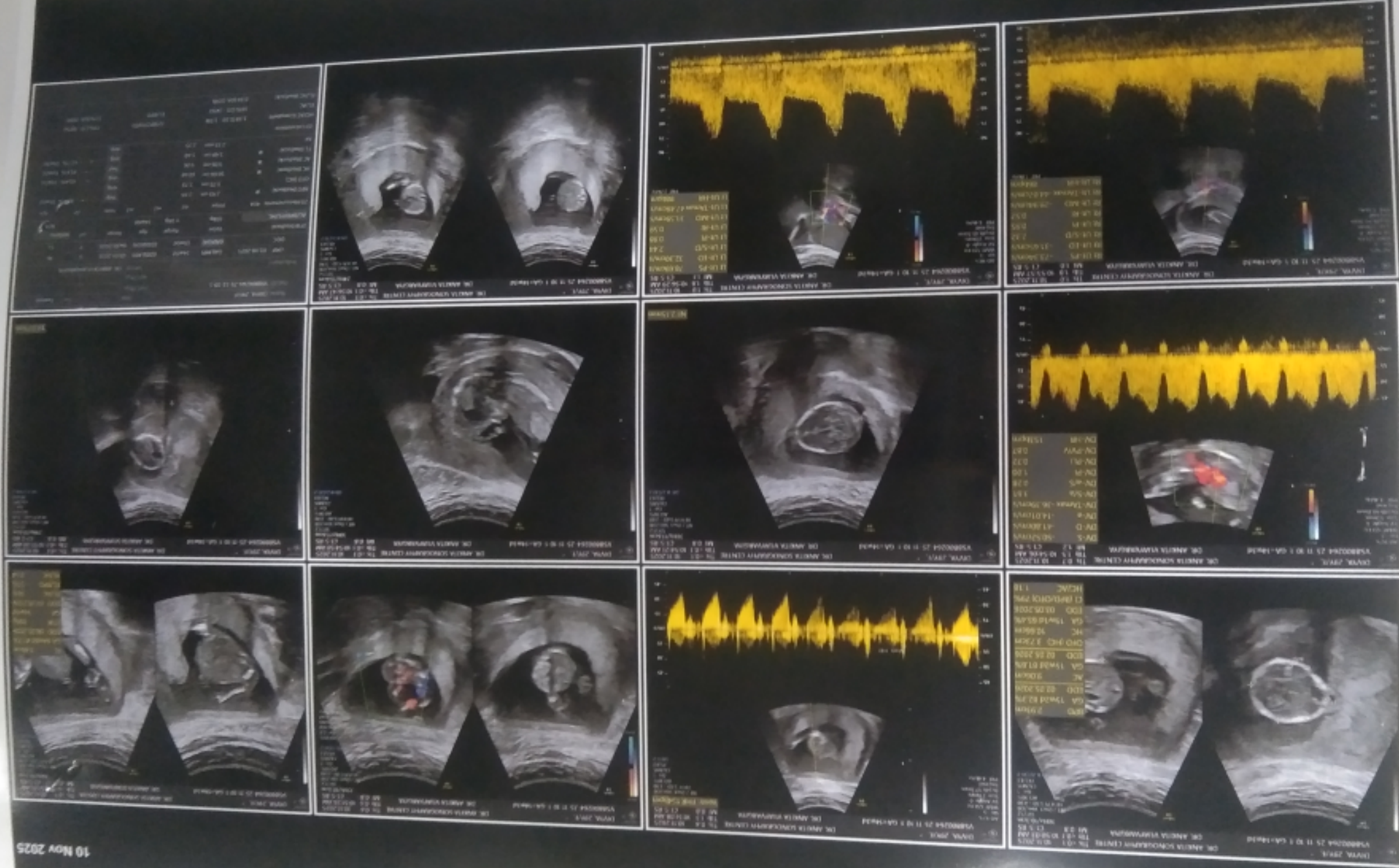

[illegible]