



Saisha
DIAGNOSTIC CENTRE

Dr. Satyajeet S Ghodake

Consultant Radiologist and Imaging specialist
MBBS, MD (Radiodiagnosis), DNB (Radiodiagnosis),
MNAMS, Fetal Medicine Foundation (UK) Certified
MMC Reg. No. 2013/05/1417

2D/3D /4D Ultrasonography | Colour Doppler | Digital X-ray | Pathology | ECG | 2 D Echo | HSG | X-ray Procedures

NAME : MRS. PRANOTI KUMBHAR

DATE: 14/11/2025

REF. BY : DR. GARTHE L S

AGE/SEX: 21 Y/F

Many thanks for referral.

USG OBSTETRICS GROWTH SCAN

GA BY DATING SCAN	15 WEEKS 0 DAYS	EDD BY DATING SCAN	08/05/2026
GA BY PRESENT USG	15 WEEKS 0 DAYS	EDD BY PRESENT USG	08/05/2026

OBSERVATIONS:

- Single live foetus is seen in changing lie and **variable** presentation.
- The foetal heart activity and movements are normal. **FHR** measures **148 bpm**.
- The placenta is **anterior**, not low lying. Placenta shows normal thickness and echopattern with grade 0 maturity.
- The amniotic fluid is **adequate**.
- The cervical length appears adequate and measures 31mm.
- The internal os and cervical canal appear closed.
- Left uterine artery PI - 1.80; Right uterine artery PI - 0.94.
- Mean uterine artery PI - 1.37 (44th percentile) - Normal.

GROWTH PARAMETRES

Biometry	cm	Weeks	Days	Percentile
BPD	02.83	15	1	45.5
HC	11.08	15	2	50.8
AC	08.44	14	5	45.1
FL	01.58	14	5	30.9

- Mean Gestational Age - 15 weeks 0 days. (By Dating scan - 15 w 0 d)
- Estimated Fetal weight: **106gm +/- 15gm (24th percentile)**

RATIOS

FL/AC : 0.19 (0.20-0.24)

HC/AC : 1.31 (1.05-1.39)

Appointment Contact : 750 700 8040 / 750 700 8050 / 020 42600394 | Email : saishadiagnostics@gmail.com

Address : Office no 14, SSD Sai Luxuria 2nd floor , A wing Bhumkar Chowk Rd, near Akshara International School, Santhosh Nagar, Wakad, Pune, Maharashtra 411057

Scan For Location





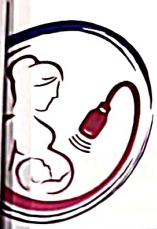

Saisha

DIAGNOSTIC CENTRE

Dr. Satyajeet S Ghodake

Consultant Radiologist and Imaging specialist
MBBS, MD (Radiodiagnosis), DNB (Radiodiagnosis),
MNAMS, Fetal Medicine Foundation (UK) Certified
MMC Reg. No. 2013/05/1417

4D Ultrasonography | Colour Doppler | Digital X-ray | Pathology | ECG | 2 D Echo | HSG | X-ray Procedures

NAME : MRS. PRANOTI KUMBHAR

DATE: 14/11/2025

REF. BY : DR. GARTHE L S

AGE/SEX: 21 Y/F

IMPRESSION:

- SINGLE LIVE FETUS OF 15 WEEKS 0 DAYS +/- 7 DAYS GESTATION IN CHANGING LIE AND PRESENTATION WITH ADEQUATE LIQUOR AND ADEQUATE INTERVAL GROWTH.
- ESTIMATED FETAL WEIGHT: 106 GM +/- 15 GM (24th PERCENTILE)

Advice -follow up for anomaly scan at around 19-20 weeks

Kindly note: This is not an anomaly scan. Not all congenital anomalies can be ruled out by sonography due to present fetal position, liquor volume, abdominal wall thickness, obesity, and fetal maturity and Ultrasound machine resolution. All these factors may affect results of sonography.

DECLARATION

I, DR. SATYAJEET GHODAKE. declare that while conducting ultrasonography / image scanning on MRS. PRANOTI KUMBHAR I have neither disclosed or detected the sex of her fetus to anybody in any manner.

Dr. Satyajeet Ghodake.

MBBS, MD (Radiology), DNB (Radiology), MNAMS
Fetal Medicine Foundation (UK) certified ID -211668

Saisha
DIAGNOSTIC CENTRE

Appointment Contact : 750 700 8040 / 750 700 8050 / 020 42600394 | Email : saishadiagnostics@gmail.com

Address : Office no 14, SSD Sai Luxuria 2nd floor, A wing Bhumkar Chowk Rd, near Akshara International School,
Santhosh Nagar, Wakad, Pune, Maharashtra 411057

Scan For Location



