

First Trimester Screening Report

MORAYA MATERNITY &
CDC SCANS

DEWALKAR MONALI MOHAN

Date of birth : 26 November 1997, Examination date: 16 November 2025

Address: KHANDALA
LONAND
MAHARASHTRA

Mobile phone: 9673817094

Referring doctor: DR.REVATI SACHIN DAGADE

Address: LONAND
LONAND

Maternal / Pregnancy Characteristics:

Parity: 0; Spontaneous deliveries between 16-30 weeks: 0.

Maternal weight: 69.0 kg; Height: 160.0 cm.

Smoking in this pregnancy: no; Diabetes Mellitus: no; Chronic hypertension: no; Systemic lupus erythematosus: no; Antiphospholipid syndrome: no; Patient's mother had preeclampsia: no.

Method of conception: Ovulation induction without IVF;

Last period: 13 August 2025

EDD by dates: 20 May 2026

First Trimester Ultrasound:

US machine: DC 8 MINDRAY VOLUME PROBE. Probe: SECTOR AND VOLUMETRIC. Visualisation: good.

Gestational age: 13 weeks + 1 days from CRL

EDD by scan: 23 May 2026

Findings	Alive fetus	
Fetal heart activity	visualised	
Fetal heart rate	160 bpm	—●—
Crown-rump length (CRL)	69.0 mm	—●—
Nuchal translucency (NT)	1.8 mm	
Biparietal diameter (BPD)	22.0 mm	
Ductus Venosus PI	0.870	—●—
Placenta	posterior high	
Amniotic fluid	normal	
Cord	3 vessels	

Chromosomal markers:

Nasal bone: present; Tricuspid Doppler: normal.

Fetal anatomy:

Skull/brain: SEEN; Spine: SEEN; Heart: 4 CHAMBER AND OUT FLOWS; Abdominal wall: SEEN; Stomach: visible; Bladder / Kidneys: SEEN; Hands: both visible; Feet: both visible.

Comments: SINGLE LIVE INTRAUTERINE PREGNANCY OF 13 WKS
ADV DOUBLE MARKAR, HB ELECTROPHORESIS.

Uterine artery PI: 1.14 equivalent to 0.740 MoM

Endocervical length: 3.8 mm

Risks / Counselling:

DR. REVATI SACHIN DAGADE
M.B. (Anatomy-Gynaecology)
CONSULTANT OBGY
Moraya Maternity & CDC Scans
LONAND, S.A. 401 501

First Trimester Screening Report

MORAYA MATERNITY &
CDC SCANS



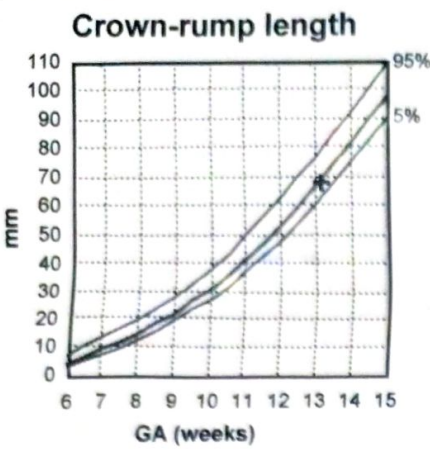

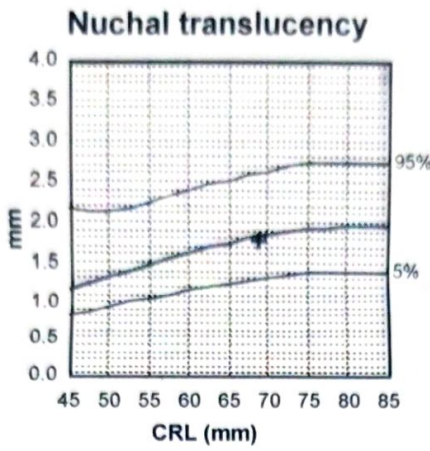

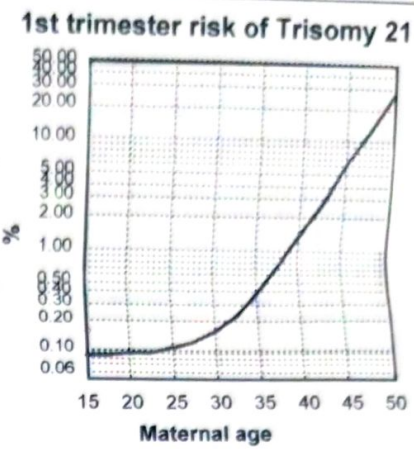

[Handwritten signature]