

Hight=158

Weight=61kg

Blood group=Ab posstive

Dob 8 may1997

1:20 pm ✓



आयुष्मान आरोग्य मंदिर

आरोग्यं परमं धनम्



हमर क्लिनिक

क्रमांक

५५

निःशुल्क

दिनांक २०/५/२५

नाम Maheshwari ABHA ID

पिता/पति का नाम Tikam Singh

उम्र २६ महिला/पुरुष F पता Bilai chawda

बीमारी का नाम ANC BMI १९.८६०६६

सेवा सूची ① ② ③ ④ ⑤ ⑥ ⑦ ⑧ ⑨ ⑩ ⑪ ⑫

HB

RBS

Urine
Sugar

Urine
Albumin

UPT

MP

HB

VDRL

VIA

Hbs Ag

Iodine Test

H2s Test

Other

BP १२५/७० mm

P १०५ bpm

WI- ०११८७

Adv

Sputum AFB

Blood Group

Sickling Test

Advice

Refer

Follow Up



2 nd Trimester Aneuploidy Markers		
1	Intracardiac Echogenic Focus	Absent
2	Ventriculomegaly	Absent
3	Increased Nuchal Fold	Absent
4	Echogenic Bowel	Absent
5	Mild Hydronephrosis	Absent
6	Short Humerus	Absent
7	Short Femur	Absent
8	Aberrant Right Subclavian Artery	Absent
9	Absent or Hypoplastic Nasal Bone	Normal size
	Apriori Risk (From Maternal Age):	1 in 885
	LR Ratio:	0.13
	Trisomy21 Risk:	1 in 6800

HEAD

- Midline falx seen.
- Both lateral ventricles appear normal (5.1mm)
- The cerebellum and cisterna magna are normal (4.0mm).
- No intracranial calcification is identified.

SPINE

- Entire spine visualized in longitudinal and transverse axis.
- Vertebrae and spinal canal appear normal.
- No evidence of neural tube defect is noted.

NECK

- No cystic lesion seen around the neck.
- The Nuchal fold thickness measures 1.9mm.

FACE

- Fetal face seen in the coronal and profile view.
- Both Orbits, nose and mouth appeared normal.

THORAX

- Heart appears in the mid position.
- Normal cardiac situs. Outflow tracks appears normal.
- Both lung seen.
- No evidence of pleural or pericardial effusion.
- No evidence of SOL in the thorax.
- Detailed Fetal Echocardiograph may be suggested at appropriate time if indicated.



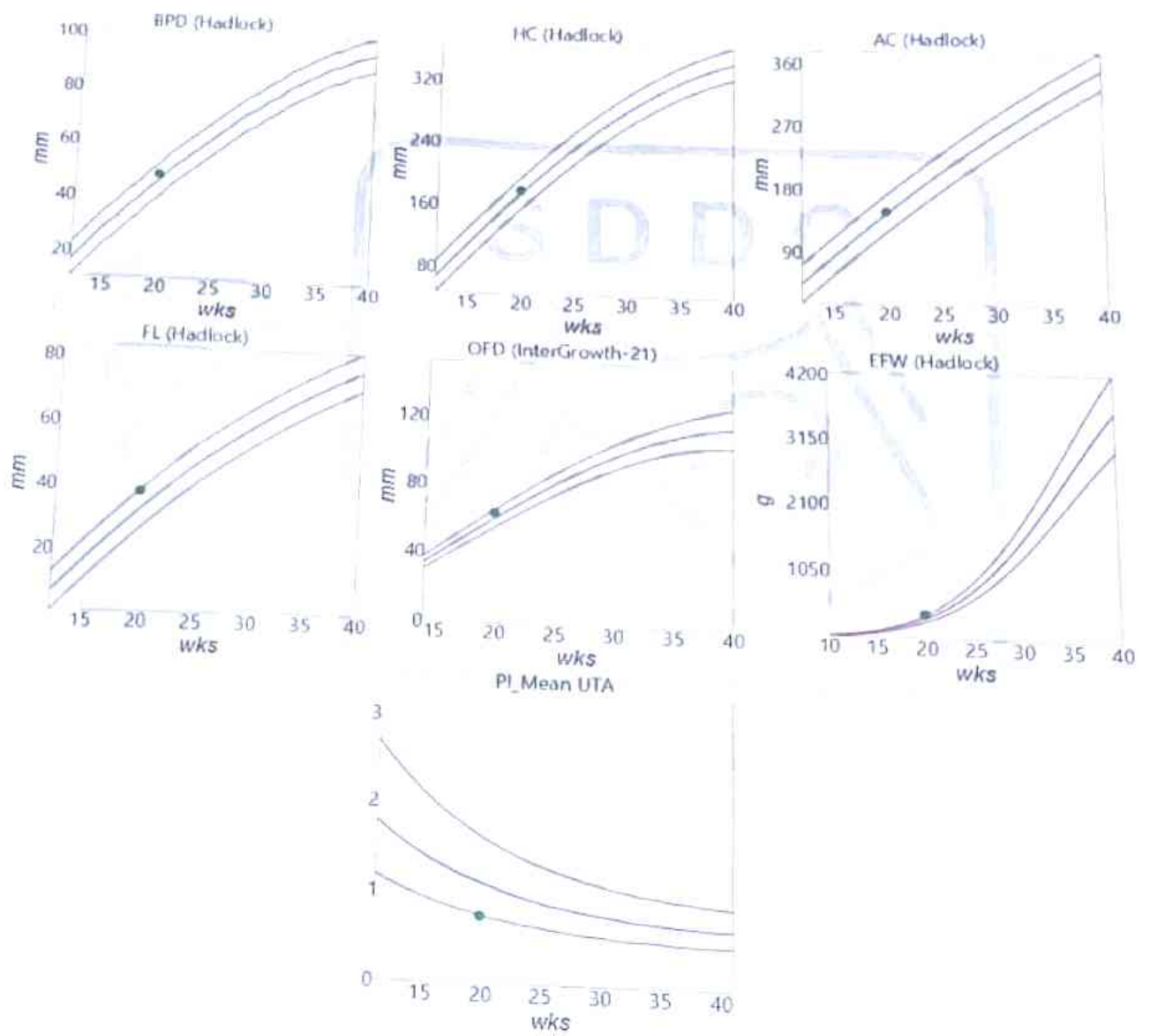

- Abdominal situs appeared normal.
- Stomach bubble seen.
- Normal bowel pattern appropriate for the gestation seen.
- No evidence of ascites.
- Abdominal wall intact.
- Fetal both kidneys appeared normal.
- Fetal urinary bladder appeared normal.

LIMBS

- All fetal long bones visualized and appear normal for the period of gestation.
- Both hands and feet appeared grossly normal.

IMPRESSION :-

- Single live intrauterine gestation in cephalic presentation at the time of examination with gestational age 21 weeks 6 days.
- Fetal parameters are approximately 2 weeks leading than the LMP GA suggest wrong date of LMP .
- The corrected sonographic EDD is 27/03/2026.
- No obvious congenital anomaly seen at the time of scan .
- Bilateral uterine artery doppler is normal (mean PI = 0.74)
- Patient specific risk for down syndrome posterior probability : 1 in 885 .
- Adjusted trisomy 21 risk is : 1 in 6800
- This scan does not contain fetal ECHO (Advice : Fetal echocardiography for detail cardiac evaluation)

Suggested Growth scan at 27-28 weeks: 26/12/2025-02/01/2026 $\pm$ 7 days

Suggested Doppler scan at 33-34 weeks: 06/02/2026-13/02/2026 $\pm$ 7 days

I, DR. RAVISH KUMAR declare that while conducting sonography on MAHESHWARI (name of pregnant woman), I have neither detected nor the fetus to anybody in any manner.


Dr. Ravish Kumar
MBBS, MD (Radiology)
Consultant

Please correlate clinically.

Disclaimer: Impression is a professional opinion and not a diagnosis. The science of radiological diagnosis is based on the interpretation of various shadows and is neither a diagnosis nor a treatment. All modern machines/procedures have their limitations. Further pathological and radiological investigations with clinical correlations are required to enable the clinician to make a final diagnosis. In case of any clinical/other discrepancy, please contact. Hard copy is attached for review. Not for medico-legal purposes. Patient identity cannot be verified.

Preserve films & report. It may not be possible to issue duplicate for technical reasons.

हारी चौक के पास, अहिरा रोड, कुम्हारी, दुर्ग (छ.ग.)

b.: 7509201486, 9111437318

Associated Unit :

सीता देवी डेंटल एंड कास्मेटिक

डॉ.
डेंटिस्ट



सोनीया डायग्नोस्टिक सेंटर

सोनोग्राफी • एक्स-रे • पेयोलॉजी • एमआरआई • सीटी स्कैन

PATIENT NAME: MRS. MAHESHWARI
REF PHY: DR. KIRAN TIRKEY MADAM

DATE: 20/11/2025
AGE/SEX: 26 YEARS / FEMALE

ANOMALY SCAN



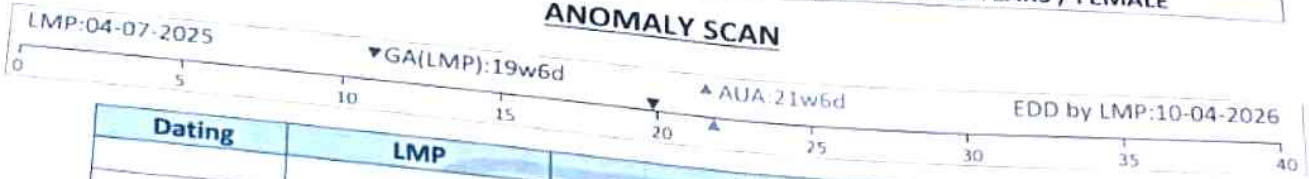

Dating	LMP	GA		EDD
By LMP	LMP: 04/07/2025	Weeks	Days	
By USG		19	6	10/04/2026
		21	6	27/03/2026

AGREED DATING IS (BASED ON LMP)

There is a single gestation sac in uterus with a single fetus within it in **cephalic** position.
The fetal cardiac activities and body movements are well seen.
Placenta is **anterior** in position and grade I in maturity.
Amniotic Fluid: Normal

Internal os is closed and length of cervix is normal.

Fetal growth parameters					
	mm	Weeks	Days	Percentile	
Biparietal Diameter	47.5	20	3	70.6%	+
Head circumference	180.4	20	3	70.6%	+
Abdominal Circumference	151.2	20	2	61.3%	+
Femoral Length	38.2	22	2	97%	+
Humerus Length	36.6	22	5	99.84%	+
Radial Length	31.8	22	6	95%	+
Ulnar Length	32.1	22	1	95.3%	+
Tibial Length	33	22	1	99.09%	+
Fibula Length	33.5	23	2	95%	+
Fetal Weight	400 Grams + 60 Grams.			96.6%	+
Heart Rate	140 Beats Per Minute.				
FL/AC = 25.28		HC/AC = 1.19			
FL/BPD = 80.53		BPD/OFD = 74.56			
Vessels	S/D	RI	PI	PI Percentile	Remarks
Right Uterine Artery	2	0.5	0.65	1.8%	Within Normal Limit
Left Uterine Artery	2.12	0.53	0.83	10.3%	Within Normal Limit
Uterine Arteries Mean PI =			0.74	4%	Normal
Umbilical Vein	**	**	**	Non-pulsatile waveform (normal) Umbilical Vein	

Page :