



TEST REQUISITION FORM (TRF)



SPL CODE : *SPLCG1020 MSP Pathology*

Date : *24/11/25*

S.No.	Patient Name in Capital	Age/Sex	Test Code & Test Name	Sample Type	Barcode No.	Sample Collection Date & Time	Ref. Customer	Referral Doctor
1.	<i>Mrs. Priya</i>	<i>26/f</i>	<i>Dual Marker</i>	<i>serum</i>	<i>B3087052</i>			<i>B. dubey m.d</i>
2.	<i>Mishra</i>		<i>Height - 5.5</i>					
3.			<i>Weight - 67 kg</i>					
4.			<i>LMP - 28/08/25</i>					
5.			<i>DOB - 8/03/1999</i>					
			<i>MOH - 8103681223</i>					

* Note Attached Clinical Report If Required

✓
First Trimester (Dual Marker 9.0-13.6 wks)

Triple and Quad Marker (14.0-22.6 wks)

Patient Name : Priya Mishra Sample collection date :

Vial ID : B3087052

Date of Birth (Day/Month/Year) : 08/03/1999

Weight (Kg) : 67

L.M.P. (Day/Month/Year) : 28/08/25

Gestational age by ultrasound (Weeks/days) : _____ Date of Ultrasound : ____/____/____

Nuchal Translucency(NT) (in mm) : _____ CRL (in mm) : _____ BPD : _____

Nasal bone (Present/Absent)

Ultrasound report : First trimester ☐ Second trimester ☒

Sonographer Name : _____

Diabetic status : Yes ☐ No ☒

Smoking : Yes ☐ No ☒

No. of Fetuses : Single ☐ Twins ☒

Race : Asian ☐ African ☐ Caucasian ☐ Others ☒

IVF : Yes ☐ No ☐ If Yes, Own Eggs ☐ Donor Eggs ☒

If Donor Eggs, Egg Donor birth date : ____/____/____

Previous pregnancies :

With Down Syndrome : Yes ☐ No ☐

With Neural tube Anomaly : Yes ☐ No ☐

Any other Chromosome anomaly : Yes ☐ No ☐

Signature :

Patient Name: MRS PRIYA MISHRA	Date: 18/10/2025
Patient Id: 1531	Age/Sex: 26 Years / FEMALE
Ref Phy: DR. MRS. BAKHSHISH DUBEY	

OBSTETRIC EARLY PREGNANCY SCAN



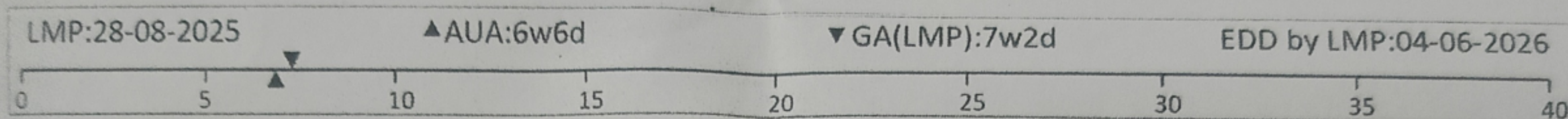

Dating	LMP	GA	Weeks	Days	EDD
By LMP	LMP: 28/08/2025		7	2	04/06/2026
By USG			6	6	07/06/2026
AGREED DATING IS (BASED ON LMP)					

There is a single gestation sac in uterus with a single fetus within it.

The embryonal/fetal cardiac activities are well seen.

Chorion frondosum/Placenta is global in nature.

Liquor amni is normal in quantity.

Internal os is closed and length of cervix is normal.

Embryonal Growth Parameters	mm	weeks	days
Crown Rump Length	8.0	6	6
Heart Rate	125 Beats Per Minute.		
Expected Date of Delivery by Sonography	07/06/2026		

Impression:

Single live intra uterine pregnancy MGA of 6 weeks 5 days.

Rescan after 1 weeks.

Advice: - i) Double marker test (10 weeks - 13.5 weeks).

ii) Follow up USG at 11 weeks to 13.6 weeks for NT scan.

Rescan (28/10/25)
CRL - 13.40mm 7w5d
FHA - 163 pmw

[Signature]

Disclaimer

All congenital anomalies may not be detected on USG.

I Dr. Smita Tiwari, declare that I have neither detected nor disclosed the sex of her fetus to anybody in any manner.

Thanks for reference.

DR. SMITA TIWARI
MD RADIODIAGNOSIS
t-sr