

DR. S. Pendalwany

Name - Anjali Kashyap

DOB -> 14/11/1992

Height -> 5

Weight -> 55

ADhar No -> 411658881209

DR Mob No -> 7504567800

PTS Mob No -> 8305151460

पेन्डलवार नर्सिंग होम

प्रसूति गृह



Dr. Vijaya Pendalwar
डॉ. विजया पेन्डलवार
एम.बी.बी.एस.
स्त्री रोग चिकित्सक
Reg. No.: CGMC/914/2007

24 घंटे भर्ती (एडमिशन) की सुविधा



फोन : 07752-412594, मो.: 7504567800

Dr. Snehal Pendalwar Arora

डॉ. स्नेहल पेन्डलवार अरोरा
एम.बी.बी.एस., डी.जी.ओ.
स्त्री रोग विशेषज्ञ

Reg. No.: CGMC/1371/2008

CGMC/184/2019, MCI Cer. 11-10841

नर्सिंग होम एवं निवास : मेन रोड, तोरवा, बिलासपुर (छ.ग.)

ओपीडी - सोमवार से शनिवार - सुबह 10.00 से 02.00 बजे एवं शाम 06.00 से 08.00 बजे तक, दरविवार : अवकाश

Angoli Keeshy up 321g Date 27/10/25

R

04/68

MI-Ach 10yrs

42-pp

20-10/9/252

DD-13/6/20

UPT - fine at Home

PT Tulen Thyrax (voomg)

3-Neg adm

IB-11.4 Jun

LT-367 Jun
265-101
JDR
IN
IBSA
intra
lectroton
TSH-7.67

डॉ. स्नेहल पेन्डलवार अरोरा
एम.बी.बी.एस., डी.जी.ओ.
Regd.No.: CGMC1371/2008
DGO Regno: CGMC184/2019



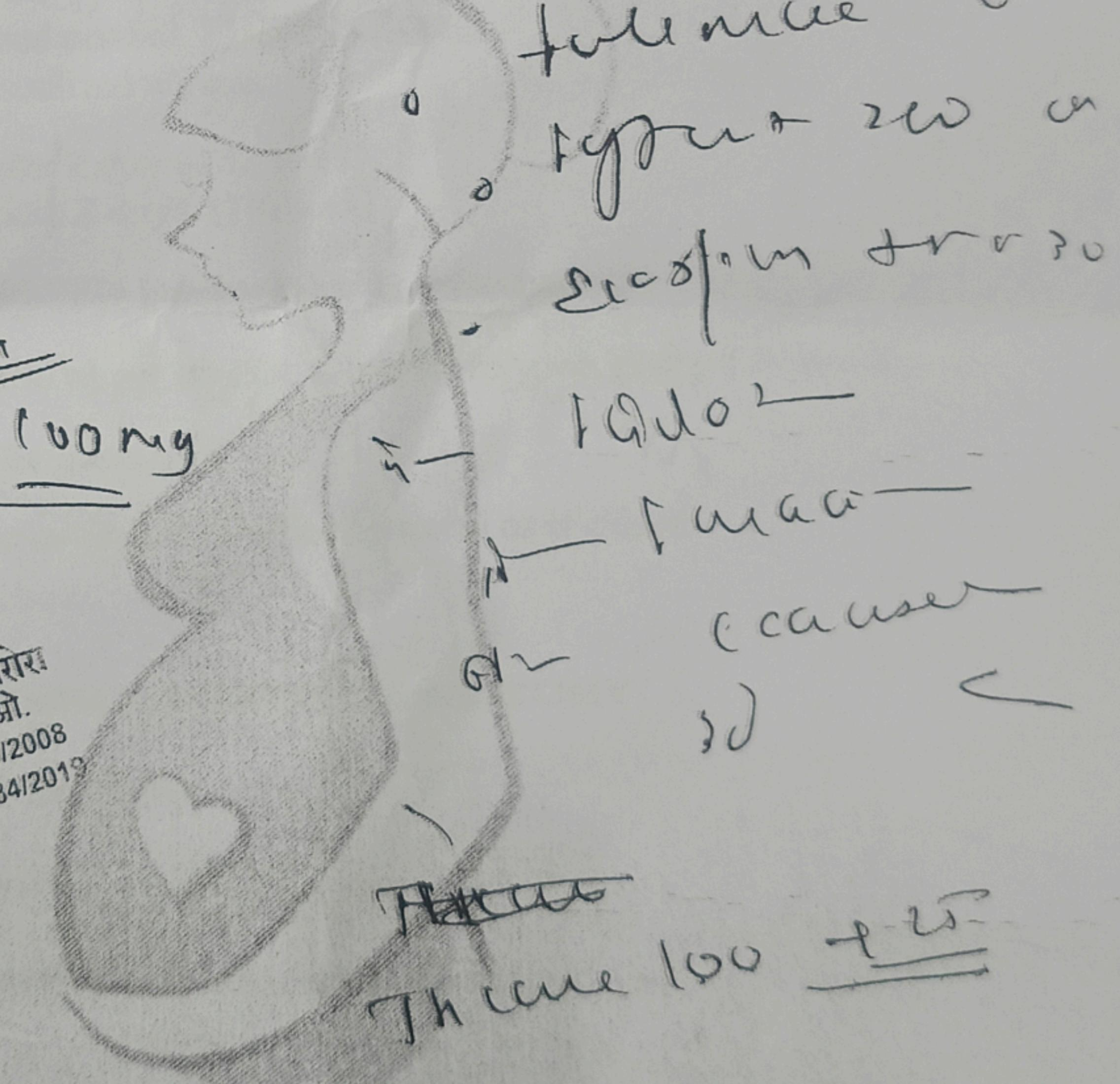

प्रसूता हेतु एम्बुलेंस व्हाया अस्पताल पहुँच सेवा नुपत, नो.: 9302909023

दवा मिलने का एकमात्र स्थान :

सिंग मेडिकल स्टोर्स

डॉ. पेन्डलवार नर्सिंग होम परिसर, मेन रोड, तोरवा, बिलासपुर (छ.ग.)

फोन : 07752-404040

मोबाइल : 9575404040

11/6/25

27/11/25

106120

avint scan

Double number

पन्डिलवार अरोरा
रा. श्री बा.एस, डी.जी.ओ.

पु. नो. CGMC1371/2008

प्रमो. CGMC184/2019

in care 125

Sagedar + Hs - 30

प्रे-प्रेट्रिक
" Alyssum B - 30

" Bidotu -

" Fumaria -

Q - cause area

" Ectopum + m - 30

2015 अगस्त
F bkt msn ch - 30
muntai car -

SAHU DIAGNOSTIC CENTER

"Shri Gopal"
CIMS Chowk, Balaram Agrawal Marg, Juni Line, Santosh Lodge Wali Gali, Bilaspur (C.G.) Mo.: 9755230012 (Clinic)

DR. MAMTA SAHU
MBBS, DMRD
Consulting Radiologist
Reg. No. CGMC 379/2005

Pt. Name : Mrs. ANJLI KASHYAP
Ref. By : Dr. Mrs. S. PENDALWAR (DGO)

Age/Sex : 32 Yrs/F
Date : 05/12/2025

OBSTETRIC SONOGRAPHY REPORT (N.T. SCAN)

Indication No:- 10

(Detection of chromosomal abnormalities, fetal structural defects and other abnormalities and their follow up).

LMP : 10/09/2025

GA : 12 WKS 2 DAYS

EDD : 17/06/2026

There is a single, live, intrauterine foetus is seen with **variable presentation** at the time of examination.

Cardiac pulsations are visualized normal. **FHR: 161 b/min**

Foetal Movements : (++) Visualized normal.

The CRL = 56.9 mm = 12 wks 2 days. (32 % ILE)

The BPD = 20.8 mm = 13 wks 2 days. (78 % ILE)

The corrected E.D.D. is 18/06/2026 (+/- 1 wks). (Previous report)

Placenta is located **posterior** in upper uterine segment & shows grade 1 Maturity.

Amniotic fluid is **adequate** for gestational age.

Cervix appears normal. Cervical length is 4.0 cm. Internal os is closed.

Scar thickness measure 5.6 mm.

EVALUATION FOR FETAL ANATOMY

Nuchal translucency measures 1.5 mm.

Nasal bone visualized.

Ductus venosus show normal flow, no pulsatile flow seen.

Intracranial structures appears normal.

Spine appears normal. No e/o significant open neural tube defect.

Fetal face appears normal.

Abdominal situs appears normal.

Bladder appears normal.

All four limbs are visualized.

P.T.O.

Page 1/2

PRE-NATAL SEX
DETERMINATION
IS NOT DONE HERE

ULTRASOUND DIAGNOSIS IS BASED ON APPEARANCE OF GRAY SCALE SHADES, AND IT IS ALSO AFFECTED BY TECHNICAL PITFALLS. HENCE IT IS SUGGESTED TO CO-RELATE ULTRASOUND OBSERVATION WITH CLINICAL AND OTHER INVESTIGATIVE FINDING TO REACH THE FINAL DIAGNOSIS. NO LEGAL LIABILITY IS ACCEPTED. NOT FOR MEDICO-LEGAL PURPOSE

AHU DIAGNOSTIC CENTER

"Sree Gopal"

k, Balaram Agrawal Marg, Juni Line, Santosh Lodge Wali Gali, Bilaspur (C.G.) Mo.: 9755230012 (Clinic)

DR. MAMTA SAHU

MBBS, DMRD

Consulting Radiologist

Reg. No. CGMC 379/2005

UTERINE ARTERY

- Rt Uterine artery- S/D ratio is 1.4 & PI is 0.3 (normal)
- Lt Uterine artery- S/D ratio is 1.5 & PI is 0.4 (normal)
(Mean PI is 0.3 (normal))
- No dichotic notch seen in each uterine artery

**IMPRESSION:- SINGLE, LIVE, INTRAUTERINE FETUS SEEN WITH VARIABLE PRESENTATION
AT THE TIME OF EXAMINATION WITH SONIC MATURITY OF 12-13 WKS.**

Suggested follow up at 18-20 wks for detailed evaluation of fetus.

Thanks for reference.

All measurements including estimated fetal weight are subjected to statical variation.

Not all anomalies can be detected on sonography.

Declaration :- I Dr. Mamta Sahu declare that while conducting usg of Mrs. Anjli Kashyap, W/o Mr. Savit Kumar, I have neither detected nor disclosed the sex of her foetus to anybody in any manner.
Please intimate us if any typing mistakes and send the report for correction within 5 days.



Dr. Mrs. Mamta Sahu
DMRD

Page 2/2

PRE-NATAL SEX
DETERMINATION
IS NOT DONE HERE

ULTRASOUND DIAGNOSIS IS BASED ON APPEARANCE OF GRAY SCALE SHADES, AND IT IS ALSO AFFECTED BY TECHNICAL PITFALLS. HENCE IT SUGGESTED TO CO-RELATE ULTRASOUND OBSERVATION WITH CLINICAL AND OTHER INVESTIGATIVE FINDING TO REACH THE FINAL DIAGNOSIS. NO LEGAL LIABILITY IS ACCEPTED. NOT FOR MEDICO-LEGAL PURPOSE