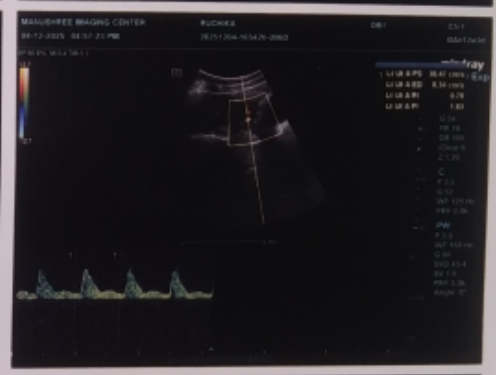
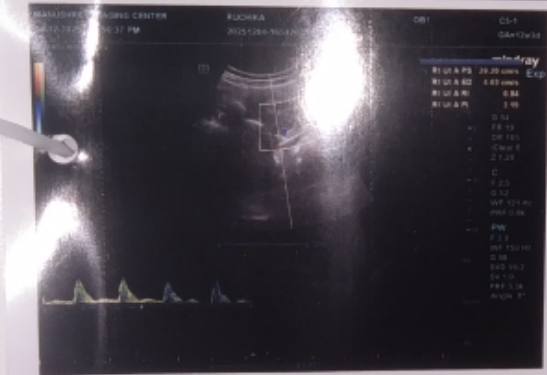
Parameter	Value	Unit	Reference
FL	7.40	cm	7.0-8.0
FL	7.40	cm	7.0-8.0
FL	7.40	cm	7.0-8.0
FL	7.40	cm	7.0-8.0
FL	7.40	cm	7.0-8.0
FL	7.40	cm	7.0-8.0
FL	7.40	cm	7.0-8.0
FL	7.40	cm	7.0-8.0
FL	7.40	cm	7.0-8.0
FL	7.40	cm	7.0-8.0

दि
ना
जा
ख
या
।
के
ना
त
र
ओं
शा
ता
से
स
न



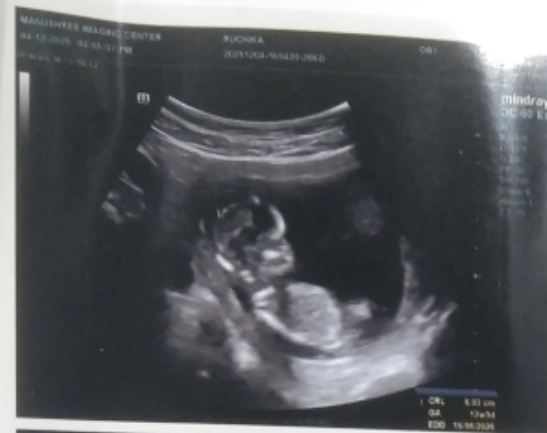

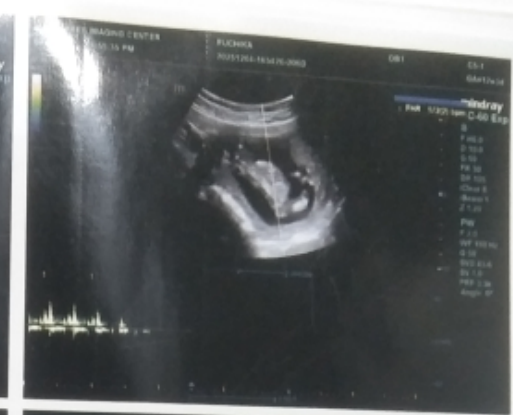

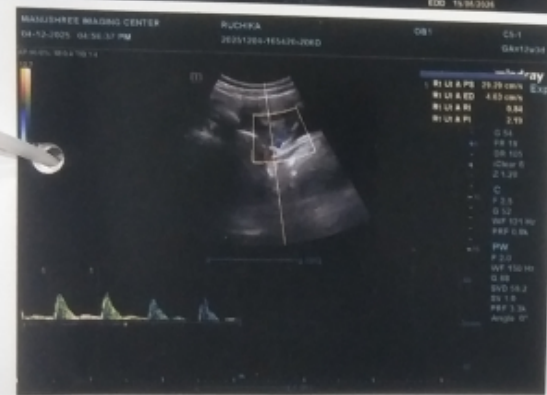

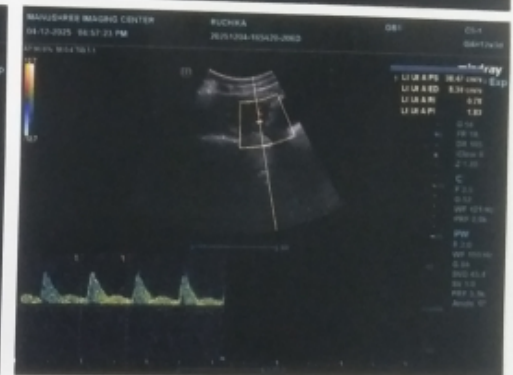

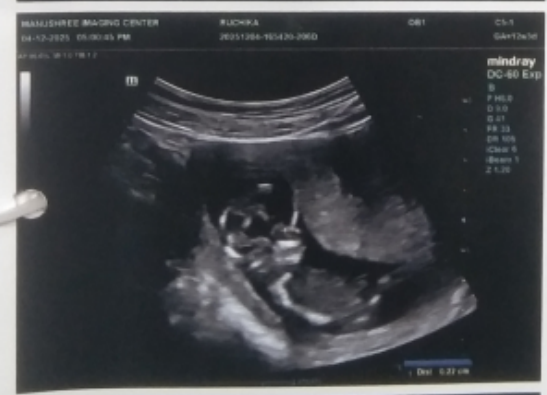

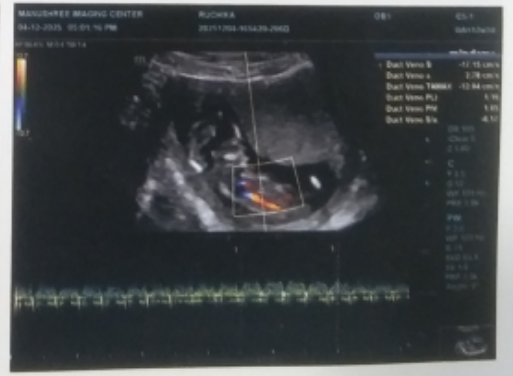

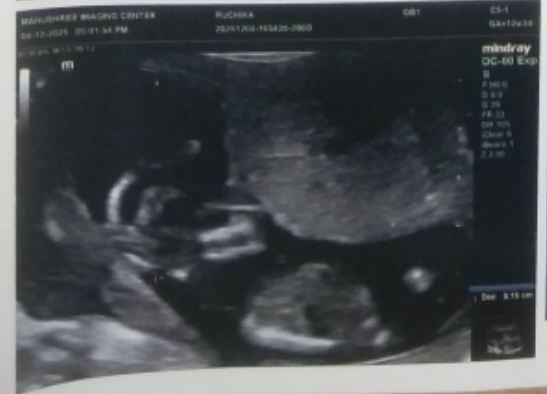

दिना
जा
व
या
के
ना
त
र
ओं
शा
ता
से
सि
म
न

MANUSHREE IMAGING CENTRE

Dr. Mayank Ujjaliya

MD Radiodiagnosis

Reg. No.: MP-16150

Ex. Consultant Radiologist

Bansal Hospital, Bhopal

Ex. SR. PGIMER Chandigarh

Ex. Consultant Star Hospital, Ahmedabad

Pt. Name:	MRS. RUCHIKA	Age/Sex:	27 Years / Female
Ref. By:	DR. PUJA SINGH	Date:	04/12/2025

USG OBSTETRICS NTNB/EARLY ANOMALY SCAN

LMP- 08.09.2025

GA LMP- 12w3d.

Findings:

Single intrauterine gestation seen.

Changing lie and presentation.

Placenta -Anterior. ✓

CRL- 60 mm corresponding to 12w3d.

Fetal heart rate 172 b/min. ✓

Internal os is closed. Cervical length 4.0 cm.

First trimester anomaly scan

Nasal bone - present

Nuchal translucency (NT) measures - 1.5 mm (normal). ✓

Normal ductus venosus waveform with positive 'a' wave.

Right uterine artery PI-2.19. Left uterine artery PI-1.83. Mean PI-2.01 (normal).

IMPRESSION: Ultrasound findings are suggestive of single live intra-uterine pregnancy. The approximate gestational age is around 12w3d. ✓

EDD by USG-15.06.2026

I, Dr. Mayank Ujjaliya, MD declare that while conducting USG, I have neither declared nor disclosed the sex of her fetus to anybody in any manner.

DR. MAYANK UJJALIYA
MD (MP-16150)

Shop No. 4, CI Square, Kolar Road, Bhopal

Ph.: 0755-3597661, 9303614620

Timing : 9:00 am to 9:00 pm
Sunday : 10:00 am to 12:00 pm

This report is not valid for Medico legal purpose