

Patient Name	:	Mrs. Komal Shekhar Pawar	Age/Sex	:	30 Years/Female
Ref. By	:	Dr. Rasika Gokhale	Date	:	08-Dec-25

ULTRASOUND OF GRAVID UTERUS

Indication: NT scan.

Real time B-mode trans abdominal sonography of the gravid uterus shows a single viable fetus.

Fetal Survey:

Single live intrauterine fetus is seen.
 Fetal cardiac activity and movements are seen well. (FHR = 158 bpm)
 Fetal presentation is changing.

Fetal environment:

Liquor quantity is adequate.
 Placental location is anterior. Lower edge is approx 10 mm away from internal OS.
 Placental maturity is Grade I.

Maternal factors:

Maternal OS is close.
 Cervical length is 3.3 cm.

Following fetal measurements are made:

Nuchal Translucency: 1.07 mm

	mm	GA	Percentile	Graph
BPD	25.80 mm	14 weeks 4 days	93.70 %	

HC	93.15 mm	14 weeks 2 days	86.86 %	

AC	70.08 mm	13 weeks 4 days	78.81 %	
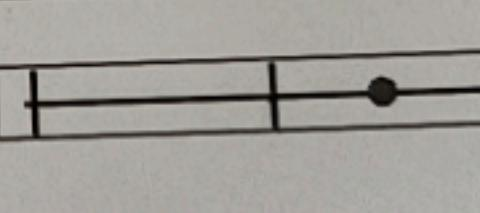

FL	11.68 mm	13 weeks 3 days	62.93 %	

HL	11.71 mm	13 weeks 0 days		
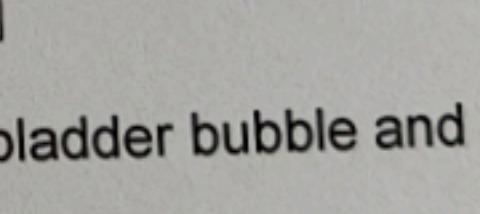

CRL	77.79 mm	13 weeks 6 days		

Weight	79.25 g	13 weeks 2 days	73.89 %	

LMP	08-Sep-25	EDD by CRL Scan	14-Jun-26
LMP Gest Age	13 weeks 0 days	LMP EDD	15-Jun-26
USG Gest Age	13 weeks 6 days	USG EDD	09-Jun-26

Fetal head, body and limbs are well differentiated. Nasal bone, stomach bubble, bladder bubble and spine are seen grossly well. Ductus venosus waveform is normal.

	Rt Ut Art	Lt Ut Art	Mean	%ile	Result
PI	0.91	1.02	0.97	3 %	Normal

(Increased mean PI is associated with PIH / pre-eclampsia / IUGR)

.....Cont on page 2

Patient Name	:	Mrs. Komal Shekhar Pawar	Age/Sex	:	30 Years/Female
Ref. By	:	Dr. Rasika Gokhale	Date	:	08-Dec-25

CONCLUSION:

A single viable IUP of 13 weeks 6 days is identified in changing presentation.

Advise: Detail anomaly study at 18 to 24 weeks.

All fetal anomalies cannot be detected by routine sonography.

All fetal measurements are subject to statistical variation, fetal position and liquor quantity.

I Dr. Dipak Bankar declare that sex of the fetus is neither detected nor disclosed by any means during this sonography.



Dr. Dipak Bankar
MBBS, DMRE (Mum.)

Dr. Ashwini Deo
MD (Micro.)

Dr. Devdatta Deo
MD (Patho.)

I Mrs. Komal Shekhar Pawar declare that I do not want to know sex of my fetus and it was not disclosed to me by any means during this sonography.

