



TEST REQUISITION FORM (TRF)



Patient Details (PLEASE FILL IN CAPITAL LETTERS ONLY):

Name : Mrs. Madori Roshan

Age : 65 Yrs : _____ Months : _____ Days : _____

Sex : Male ☐ Female ☒ Date of Birth :

Ph : _____

Client Details :

SPP Code 50-044

Customer Name _____

Customer Contact No _____

Ref Doctor Name Shivaji Salunke

Ref Doctor Contact No _____

Specimen Details:

Sample Collection date : Sample Collection Time : AM / PM	Specimen Temperature :	Sent	Frozen (<-20°C) ☐	Refrigerator (2-8°C) ☐	Ambient (18-22°C) ☐
		Received	Frozen (<-20°C) ☐	Refrigerator (2-8°C) ☐	Ambient (18-22°C) ☐

Test Name / Test Code

Sample Type

SPL Barcode No

Large Biopsy

B4273369

Clinical History:

No. of Samples Received:

Received by:

Attach duly filled respective forms viz. Maternal Screening form (for Dual, Triple & Quad markers), HIV consent form, Karyotyping History form, IHC form, HLA Typing form along with TRF.

VIVO T4

Saurabh 12/06/2025, 19:08



vivo T4 5G

Saurabh ❤️ 📷 12/06/2025, 19:08

Progress Note & Treatment Sheet

Date & Time	Progress Note & Treatment
05/10/25	Soft tissue swelling in <u>RA</u> Hip
50-044 B9173361	Mrs. Rashmi Madani (70yrs) RAE Cus - RAE tissue swelling over <u>RA</u> Hip for 102 few (Cus)
(Cus) Soft tissue swelling - (exposed) irregular firm in center mobile	Exposed (Cus) specimen for (HPE) Signature Dr. J. J. J.
(Cus) skin - repon attached	

Pushpan Imaging Centre

• 1.5 Tesla MRI • 96 Slice CT Scan (Technically), Digital X-Ray • Ultrasonography • Colour Doppler, Digital OF

Patient Name : MRS. MADARI ROAHSH SHAMSHAD
Ref. By : Dr. SALUNKE SHIVAJI MS.DDNB Surgical oncology
Age/Sex : 65 Yrs/F
Date : 04-Dec-2025

CECT PELVIS:

OBSERVATIONS:

There are 7x2.1x7.5cm (ApxTrxCc) large amorphous soft-tissue multilocular calcifications seen around the right hips joint and right gluteal region in skin and subcutaneous region. No enhancement is seen. The underlying muscles and bony structures are unremarkable.

Urinary bladder is well distended and normal.

Uterus and ovaries appear normal.

Major vessels show normal enhancement.

Bilateral adrenals are normal in size and attenuation.

Small and large loops are normal.

No free fluid is seen in the peritoneal cavity.

The aorta and IVC appear normal.

No significant mesenteric or retroperitoneal or inguinal lymphadenopathy detected.

CONCLUSION:

- Large amorphous soft-tissue multilocular calcifications seen around the right hips joint and right gluteal region in skin and subcutaneous region. Findings s/o benign etiology-Tumoural calcinosis or calcinosis cutis.



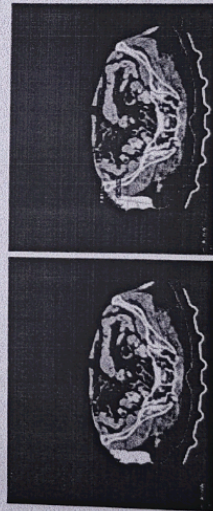

[Signature]

Dr. ASHOK SHARMA .
MD RADIOLOGY
Reg.No.2017040928

Disclaimer: Investigations have their limitations. Software packages/radiologists and other investigations need confirm the final diagnosis. They only help in suggesting the disease in correlation to clinical symptoms and other related tests. Please interpret accordingly.

Dr. Vivekanand N. Janr
M.D. (Radiodiagnosis)
Radiologist & Spnolo
Regd. No.: 68

vivo T4 65

Saurabh 📷 12/06/2025, 19:09