



डॉ. साबळे

डायग्नोस्टिक सेंटर

डॉ. धनंजय बी. साबळे
एम.बी.बी.एस., एम.डी.
(रेडिओडायग्नोसिस)
कन्सल्टंट रेडिओलॉजिस्ट

डॉ. धनश्री डी. साबळे
एम.बी.बी.एस., एम.डी.
(पॅथोलॉजी)
कन्सल्टंट पॅथोलॉजिस्ट

Patient Name	: Mrs. Shraddha Rushikesh Khandeshi	Age/Sex	: 27 Years/ Female
Ref. By	: Dr. Sudhir Shingavekar	Date	: 08-Dec-25

USG REPORT - OBSTETRIC NT SCAN

Suboptimal evaluation due to thickened maternal abdominal wall.

LMP: Not known

EDD by 1 st scan	21-Jun-26	GA BY 1 st scan	12 weeks 1 days
EDD by present scan	18-Jun-26	GA by present scan	12 weeks 4 days

Real time B-mode ultrasonography of gravid uterus done.

Route: TAS.

Single intrauterine gestation

Maternal:

Cervical length is 3.6 cm.

Uterine Arteries Doppler: -

Artery	P.I.	R.I.	S/D	Percentile	Result
Right Uterine Artery	1.01	0.58	2.36		
Left Uterine Artery	2.13	0.83	5.83		
MEAN PI	1.57			44 %	Normal

Fetus:

Placenta: Placenta is posterior (covering os). ✓

Liquor: Adequate for gestational age.

Fetal activity present.

Cardiac activity present.

Biometry	Centimetres	Gestational Age
CRL	59.66 mm	12 weeks 4 days
Biparietal Diameter	19.55 mm	13 weeks 1 days
NT (Nuchal Translucency)	✓ 2.03 mm	NORMAL
NB (Nasal Bone)	seen	NORMAL
IT (Intracranial Translucency)	seen	NORMAL
Fetal cardiac activity- Normal	FHR	172 {H.B.}/min

Ductus venosus waveform appears normal

Tricuspid regurgitation: No TR.



डॉ. साबळे

डायग्नोस्टिक सेंटर

डॉ. धनंजय बी. साबळे

एम.बी.बी.एस., एम.डी.
(रेडिओडायग्नोसिस)
कन्सल्टंट रेडिओलॉजिस्ट

डॉ. धनश्री डी. साबळे

एम.बी.बी.एस., एम.डी.
(पॅथोलॉजी)
कन्सल्टंट पॅथोलॉजिस्ट

Fetal anatomical survey: -

Head:

- Bony calvarium is well formed.
- Midline falx seen.
- Intracranial translucency is seen.
- Both lateral ventricles imaged.

Spine:

- Spine grossly appears normal.

Face:

- Both orbits and premaxillary triangle imaged.

Heart:

- Cardiac activity visualised.

Abdomen:

- Stomach bubble seen.

KUB:

- Urinary bladder is seen.

Extremities:

- All four limbs are seen.

IMPRESSION:

- Single viable intrauterine fetus of 12 weeks 4 days of gestation.
- NT – 2.03 mm within normal limits.
- Placenta- Posterior (Covering os).
- Growth, liquor and activity: Normal

Suggest Combined (USG + Dual marker test) first trimester screening (FTS) and Targeted Anomaly Scan at 20– 22 weeks of pregnancy.

I Dhananjay B. Sabale, declare that while conducting ultrasonography of Mrs. Shraddha Rushikesh Khandeshi, Have neither detected nor disclosed the sex of her fetus to anybody in any manner.


Dhananjay B. Sabale
M.B.B.S., M.D
Reg no. 2016/10/4339

Dr.Dhananjay B. Sabale
M.B.B.S., M.D. (RADIODIAGNOSIS)
Reg.No.2016/10/4339

DR. SABALE DIAGNOSTIC CENTRE

patient Name: Mrs. Shraddha Rushikesh Khandeshi



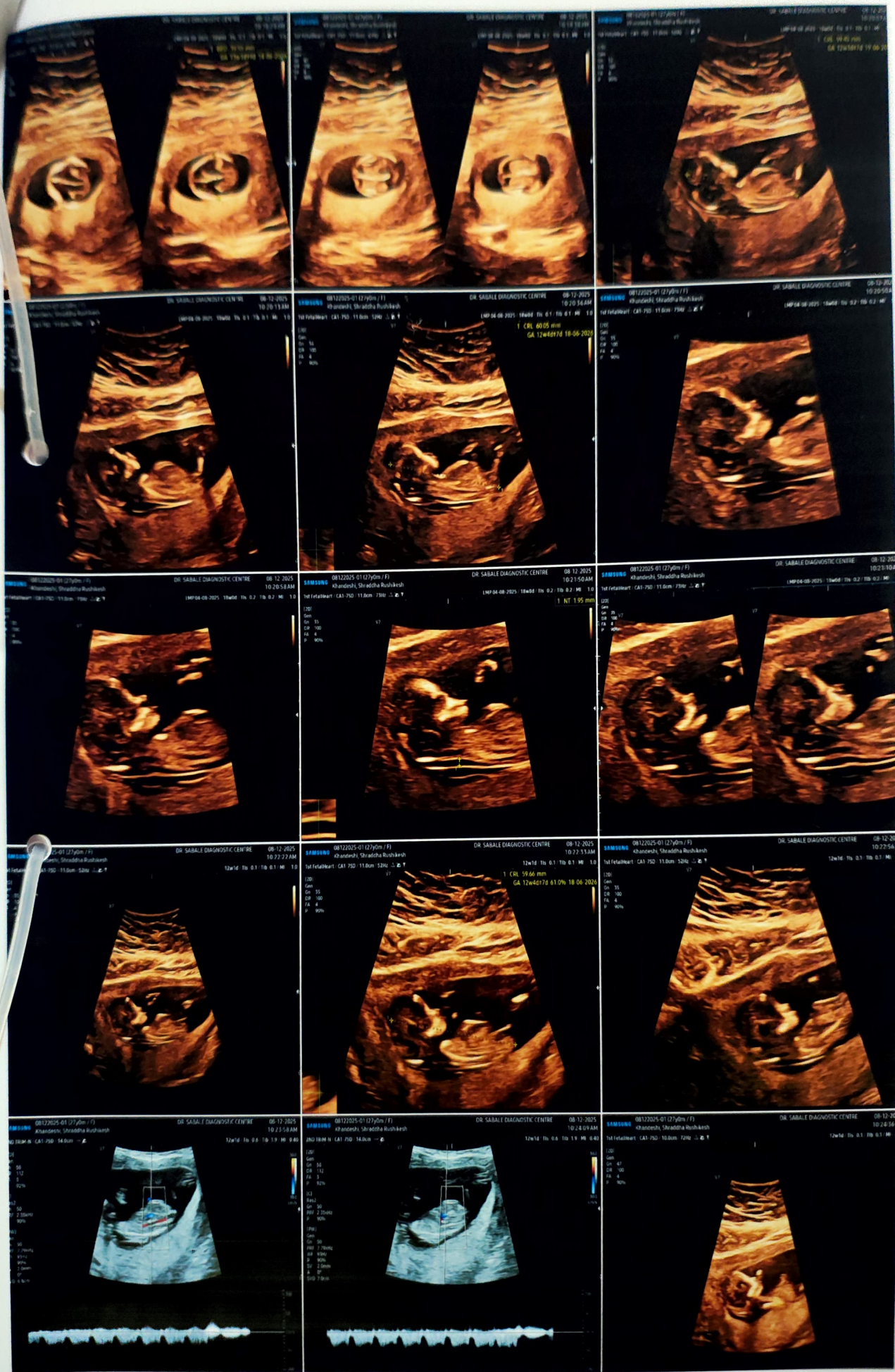

Patient Name: Mrs. Shraddha Rushikesh Khandeshi

Patient Name: Mrs. Shraddha Rushikesh Khandeshi



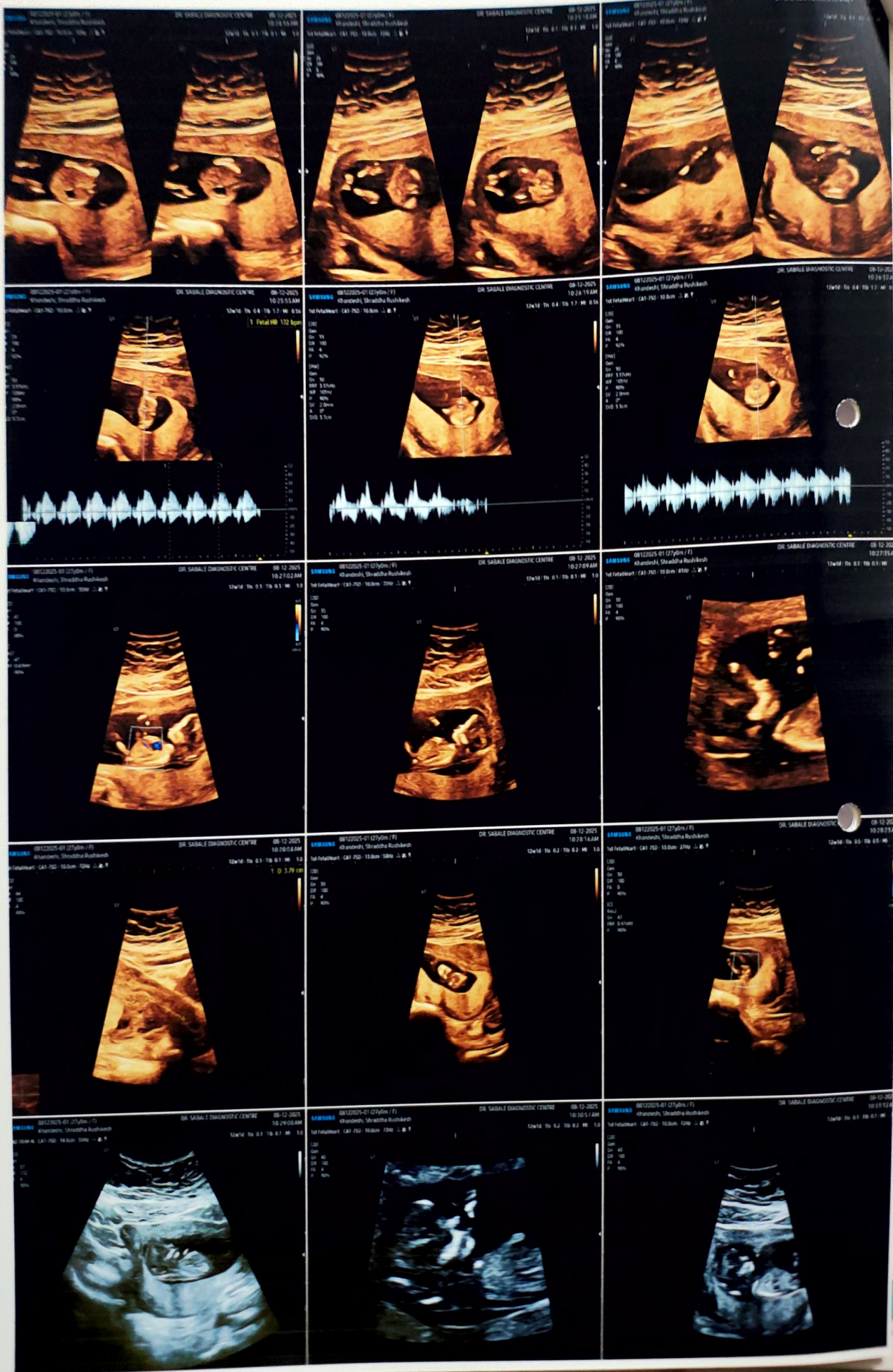

दिनांक : 08-Dec-25

गर्भवती स्त्रीचे संमती पत्र आणि जाहीरनामाश्री. (सौ.) Shraddha Rushikesh Khandeshe, Rushikesh Ramchandra Khandeshe यांची पत्नी / मुलगीवसूली पत्ता A/P Manchar Ganale Mala Tal-Ambegaon, Dist-Pune, Pin-410503 मो. 770-930-5618

सदर तपासणी करून घेण्यात येणारी सोनोग्राफी ही गर्भलिंग निदानासाठी नाही. सदर तपासणीद्वारे मला गर्भलिंग निदान सांगितले जाणार नाही, याची मला जाणीव आहे. आणि ते मला माहिती करून घेण्याची माझी इच्छा नाही. यासाठी मी स्वेच्छेने संमती देत आहे.

जन्म महाराष्ट्र

इतर अल्पसंख्यक जाती/मुलांची संख्या

पुरुष/मुले

0

स्री/मुली

0

गर्भवती स्त्रीची सही / अंगठा

(Mrs. Shraddha Rushikesh Khandeshe)

Declaration Of Doctor / Person Conducting Ultrasonography / Image ScanningI, Dr. Dhananjay Sabale declare that while conducting ultrasonography/image scanning on Mrs. Shraddha Rushikesh Khandeshe.

I have neither detected nor disclosed sex of her foetus to any body in any manner.

P.N.D.T. Reg No. PH/CSP/SDH/MANCHAR/726/2023

DR. SABALE DIAGNOSTIC CENTRE

Devnanda Complex, Groundfloor, Pimpalgaon Phata, A/P Manchar, Tal: Ambegaon, Dist:- Pune, 410503

Dr. Dhananjay Sabale

M.B.B.S., M.D

Reg. No 2016/10/4339