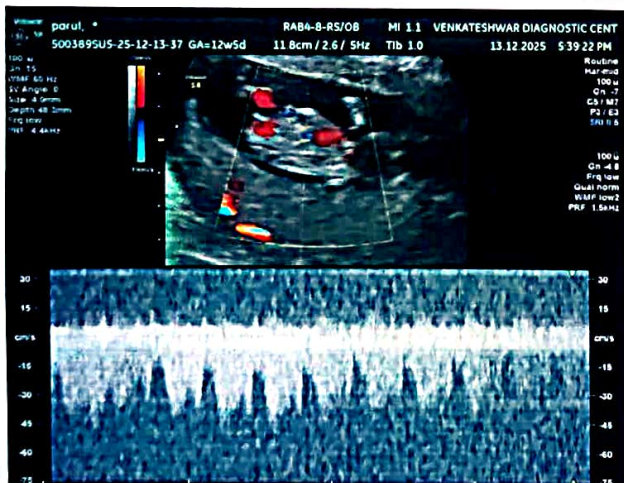
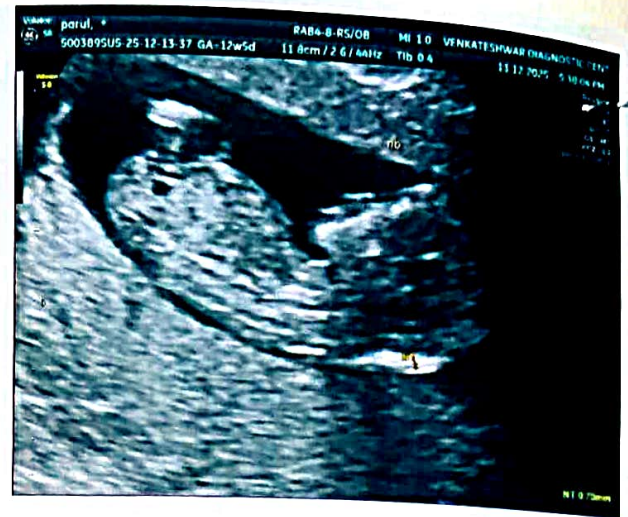




VENKATESHWAR DIAGNOSTIC CENT

Name: parul
Pat. ID: 500389SUS-25-12-13-37

Date of Exam: 13.12.2025
Exam Type: ☐ ECG ☐ US ☐ Female

Indication:

LMP: 15.08.2025
GAILMP: 12w5d
EDD(LMP): 22.04.2026
G: Ab:
DGC: GAILAI: 12w5d
EDD(GAI): 23.04.2026
P: B:
m3: Month: GP: Age:

2D Measurements: ALA Value m1 m2 m3
CRL (Hadlock): 6.02 cm 6.02 cm 6.02 cm
NT: 0.70 mm 0.70 mm 0.70 mm

Th21 Qual High! B47/V64
M40/100
Tib 0.4
40 Heat Time

DR. PARAS PRAJAPATI
MBBS, MS (Orthopaedics)
Consultant Orthopaedic Surgeon
Specialist in Joint Reconstruction,
Trauma Care & Musculoskeletal Sciences

DR. NEHA JAISWAL
MBBS, MD (Radiology)
Consultant Radiologist &
Specialist in Advanced Imaging



VENKATESHWAR
DIAGNOSTICS & ORTHOCLINIC

PATIENT NAME	MRS PARUL	AGE	31 Y\F
REF. BY	DR. MRIDULA THAKUR	DATE	13/12/2025

USG OBSTETRICS(EARLY ANOMALY SCAN)

LMP :- 15.9.2025

MGA BY LMP:- 12 WEEKS 5 DAYS

EDD :- 22.6.2026

MGA BY USG :- 12 WEEKS 4 DAYS

EDD :- 23-6-2026

- **Single live intrauterine fetus is seen in vertex position.**
- ✓ **CRL measures 60 mm corresponding to 12 weeks 4 days maturity.**
- ✓ **BPD measures 17 mm corresponding to 12 weeks maturity.**
- ✓ **FL measures 12 mm corresponding to 12 weeks 2 days maturity.**
- ✓ **Liquor is adequate for POG.**
- ✓ **Nuchal translucency is ~ 0.7 mm in thickness.**
- ✓ **Nasal bone is visualized, Nasal bone length is ~ 3.0mm.**
- ✓ **Ductus venosus shows normal waveform**
- ✓ **Fetal cardiac activity is well visualised, FHR - 155 bpm.**
- ✓ **Fetal movements are visualised.**

	Pulsatility Index	Resistance Index	S/D	PSV
DUCTUS VENOSUS	0.88	0.51	2.63	33.3
Right Uterine Artery	1.2	0.6	2.7	28.3
Left Uterine Artery	1.4	0.6	2.4	32.2

- ✓ **Both uterine arteries show mild diastolic notching.**
- ✓ **Internal os is closed. Length of cervix is ~34mm.**

IMPRESSION:

- **Single Live intrauterine Fetus Of 12 Weeks 4 Days Maturity.**

I Dr. NEHA JAISWAL declare that while conducting ultrasonography of Mrs PARUL I have neither detected nor disclosed the sex of her fetus to anybody in any manner. Thanks for Reference.

DR. NEHA JAISWAL MD RADIODIAGNOSIS.
REG. NO. 23128
MBBS MD
MS 23128

The above result are subject to variation due to technical limitation. Correlation with clinical finding and other investigation should be done. If the result indicate unexpected abnormality inform in lab for reconfirmation. 03. This report is not valid for medico legal aspects.

Address: Near Bajaj Showroom, BMHRC Road, Karond Bhopal (M.P.) 462038 | M: 9039903311, 7015432814

DISCLAIMER: THIS ULTRASOUND REPORT REPRESENTS A RADIOLOGIST OPINION AND IS NOT A DEFINITIVE DIAGNOSIS. FURTHER INVESTIGATIONS MAY BE REQUIRED TO CONCLUDE A DEFINITIVE DIAGNOSIS. A SEQUELAL SONOGRAPHY MAY ALSO BE REQUIRED AT A LATER TIME. CLINICAL CORRELATION IS STRONGLY RECOMMENDED. IF CLINICAL FINDINGS APPEAR UNRELATED, WE REQUEST REVIEW OF REPORT IN CONTEXT WITH THE NEW FINDINGS AND PROVISIONAL DIAGNOSIS. PLEASE NOTE, THIS REPORT IS NOT VALID FOR ANY MEDICOLEGAL PURPOSES.