

MRS. RANU YADAV. 31 / F

Test. quadraple - marker.

LMP - 28/04/26

Wt - 66 kg.

Hight - 5.5 feet.

Date of Birth - 12 / 02 / 1994



SHUBH DIAGNOSTIC CENTRE

7746000264
shubhdiagnostic21@gmail.com
1st Floor, Above Shri Ganesh Vinayak
Netralaya, Ashwani Nagar, Mahadev
Ghat Road, Raipur (C.G.) 492001

Patient Name: MRS. RANU YADAV	Date: 18/12/2025
Ref Phy: UPHC KHOKHOPARA	Age/Sex: 31 Years / FEMALE

ANOMALY SCAN

LMP:22-07-2025	▼GA(LMP):21w2d	▲AUA:21w3d	EDD by LMP:28-04-2026					
0	5	10	15	20	25	30	35	40

Dating	LMP	GA		EDD
		Weeks	Days	
By LMP	LMP: 22/07/2025	21	2	28/04/2026
By USG		21	3	27/04/2026
AGREED DATING IS (BASED ON LMP)				

There is a single gestation sac in uterus with a single fetus within it in cephalic position.
The fetal cardiac activities and body movements are well seen.
Placenta is posterior in position and grade I in maturity.
Amniotic Fluid: Normal
Internal OS is closed and length of cervix is normal (4.2 cm)
No congenital anomaly is detected at this stage. (Please see foot note.)

Fetal growth parameters	mm	Weeks	Days	Percentile
Biparietal Diameter	51	21	3	55.2%
Head circumference	189.7	21	2	38.1%
Abdominal Circumference	161.6	21	2	41.6%
Femoral Length	35.8	21	2	42.9%
Humerus Length	34.1	21	4	40.9%
Transverse Cerebellar Distance	21.6	21	1	37.2%
Radial Length	28.4	20	5	30.7%
Ulnar Length	31.3	21	6	50.7%
Tibial Length	31.2	21	4	57.6%
Fibula Length	35.8	22	1	69.7%
Fetal Weight	414 Grams + 62 Grams.			44.7%
Heart Rate	156 Beats Per Minute.			
FL/AC = 22.18		HC/AC = 1.17		
FL/BPD = 70.32		BPD/OFD = 75.19		

Vessels	S/D	RI	PI	PI Percentile	Remarks
Right Uterine Artery	1.94	0.49	0.68	3.8%	Within Normal Limit
Left Uterine Artery	2.4	0.58	0.92	28.2%	Within Normal Limit
Uterine Arteries			0.8	13%	Normal
Mean PI =					
Umbilical Vein	**	**	**	Non-pulsatile waveform (normal) Umbilical Vein	

SHUBH DIAGNOSTIC CENTRE

7746000264

shubhdiagnostic21@gmail.com

1st Floor, Above Shri Ganesh Vinayal
Netralaya, Ashwani Nagar, Mahadeva
Ghat Road, Raipur (C.G.) 492001

Sr. No.	2 nd Trimester Aneuploidy Markers	
1	Intracardiac Echogenic Focus	Absent
2	Ventriculomegaly	Absent
3	Increased Nuchal Fold	Absent
4	Echogenic Bowel	Absent
5	Mild Hydronephrosis	Absent
6	Short Humerus	Absent
7	Short Femur	Absent
8	Aberrant Right Subclavian Artery	Absent
9	Absent or Hypoplastic Nasal Bone	Normal size
Apriori Risk (From Maternal Age):		1 in 543
LR Ratio:		0.13
Trisomy21 Risk:		1 in 4172

HEAD

Midline falx seen.

Both lateral ventricles appear normal

The cerebellum and cisterna magna 4.7 mm are normal.

No intracranial calcification is identified.

SPINE

Entire spine visualized in longitudinal and transverse axis.

Vertebrae and spinal canal appear normal.

No evidence of neural tube defect is noted.

NECK

No cystic lesion seen around the neck.

The Nuchal fold thickness measures 3.8 mm. ✓

FACE

Fetal face seen in the coronal and profile view.

Both Orbits, nose and mouth appeared normal.

THORAX

Heart appears in the mid position.

Normal cardiac situs. Outflow tracks appears normal.

Both lung seen.

No evidence of pleural or pericardial effusion.

No evidence of SOL in the thorax.

Detailed Fetal Echocardiograph may be suggested at appropriate time if indicated.

SHUBH DIAGNOSTIC CENTRE

☎ 7746000264

✉ shubhdiagnostic21@gmail.com

📍 1st Floor, Above Shri Ganesh Vinay:
Netralaya, Ashwani Nagar, Mahadev
Ghat Road, Raipur (C.G.) 492001

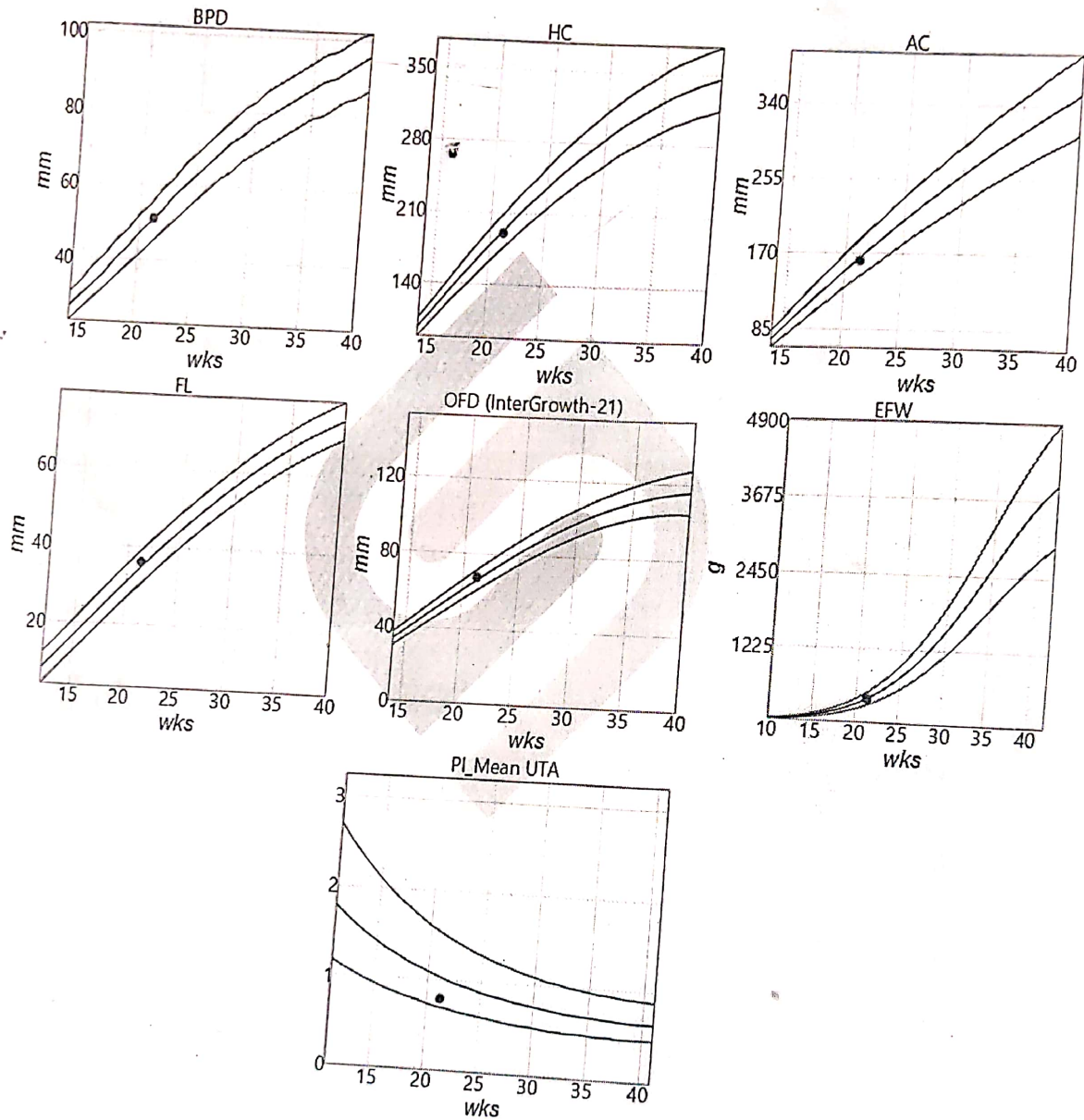

SHUBH DIAGNOSTIC CENTRE

☎ 7746000264

✉ shubhdiagnostic21@gmail.com

📍 1st Floor, Above Shri Ganesh Vinayak
Netralaya, Ashwani Nagar, Mahadev
Ghat Road, Raipur (C.G.) 492001

ABDOMEN

Abdominal situs appeared normal.

Stomach bubble seen.

Normal bowel pattern appropriate for the gestation seen.

No evidence of ascites.

Abdominal wall intact.

Fetal both kidneys appeared normal.

Fetal urinary bladder appeared normal

LIMBS

All fetal long bones visualized and appear normal for the period of gestation.

Both hands and feet appeared grossly normal.

IMPRESSION :

- Single live intrauterine gestation in cephalic presentation at the time of examination with gestational age as per LMP with sonographic maturity of 21 weeks 3 days S/o normal fetal growth as per gestation.
- Assigned EDD as per LMP is 28/04/2026.
- No obvious sonographically detectable structural anomaly seen at present scan.
- Normal and adequate quantity of liquor.
- The scan does not contain fetal ECHO. (Adv- Fetal Echo for detail cardiac evaluation)
- Evaluation of maternal uterine Doppler shows normal proper placentation (mean PI- 0.8).
- Patient-specific risk for Down syndrome posterior probability 1 in 543.
- Adjusted risk is 1 in 4172.

Suggested Growth scan at 28 weeks: 03/02/2026 ± 7 days

Suggested Doppler scan at 34 weeks: 17/03/2026 ± 7 days

I, DR.MAMTA VERMA declare that while conducting sonography on MRS. RANU YADAV (name of pregnant woman), I have neither detected nor disclosed the sex of the fetus to anybody in any manner.


DR.MAMTA VERMA

MBBS, MD (Radiodiagnosis)

Consultant Radiologist

Please note that all anomalies can not be detected all the times due to various technical and circumstantial reasons like gestation period, fetal position, quantity of liquor etc. The present study can not completely confirm presence or absence of any or all the congenital anomalies in the fetus which may be detected on post natal period. Growth parameters mentioned herein are based on International Data and may vary from Indian standards. Date of delivery (at 40 weeks) is calculated as per the present sonographic growth of fetus and may not correspond with period of gestation by L.M.P. or by actual date of delivery. As with any other diagnostic modality, the present study should be correlated with clinical features for proper management. Except in cases of Fetal Demise or Missed Abortion, sonography at 20-22 weeks should always be advised for better fetal evaluation and also for base line study for future reference.





भारत सरकार
Government of India

भारतीय विशिष्ट पहचान प्राधिकरण
Unique Identification Authority of India

नामांकन क्रम/ Enrolment No.: 2084/50134/10387

To
रानू यादव
Ranu Yadav
W/O Laxmi Narayan Yadav,
ward no. 64,
kushalpur,
near shila mandir,
Raipur,
VTC: Raipur,
PO: Raipur,
Sub District: Raipur,
District: Raipur,
State: Chhattisgarh,
PIN Code: 492001,
Mobile: 9926111513

Signature Not Verified
Digitally signed by Ranu Yadav
DN: cn=Ranu Yadav, o=Unique
Identification Authority of India
Date: 2024.11.27 13:37:51
GMT+05:30



आपका आधार क्रमांक / Your Aadhaar No. :

5336 4238 2758

VID : 9132 2789 9206 2489

मेरा आधार, मेरी पहचान



भारत सरकार
Government of India



Aadhaar no. issued: 23/11/2014



रानू यादव
Ranu Yadav
जन्म तिथि/DOB: 12/02/1994
महिला/ FEMALE

आधार पहचान का प्रमाण है, नागरिकता या जन्मतिथि का नहीं।
इसका उपयोग सत्यापन (ऑनलाइन प्रमाणीकरण, या क्यूआर कोड/
ऑफ़लाइन एक्सएमएल की स्कैनिंग) के साथ किया जाना चाहिए।
Aadhaar is proof of identity, not of citizenship
or date of birth. It should be used with verification (online
authentication, or scanning of QR code / offline XML).

5336 4238 2758

मेरा आधार, मेरी पहचान



Government of India



सूचना / INFORMATION

- आधार पहचान का प्रमाण है, नागरिकता या जन्मतिथि का नहीं। जन्मतिथि आधार नंबर धारक द्वारा प्रस्तुत सूचना और विनियमों में विनिर्दिष्ट जन्मतिथि के प्रमाण के दस्तावेज पर आधारित है।
- इस आधार पत्र को यूआईडीएआई द्वारा नियुक्त प्रमाणीकरण एजेंसी के जरिए ऑनलाइन प्रमाणीकरण के द्वारा सत्यापित किया जाना चाहिए या ऐप स्टोर में उपलब्ध एमआधार या आधार क्यूआर कोड स्कैनर ऐप से क्यूआर कोड को स्कैन करके या www.uidai.gov.in पर उपलब्ध सुरक्षित क्यूआर कोड रीडर का उपयोग करके सत्यापित किया जाना चाहिए।
- आधार विशिष्ट और सुरक्षित है।
- पहचान और पते के समर्थन में दस्तावेजों को आधार के लिए नामांकन की तारीख से प्रत्येक 10 वर्ष में कम से कम एक बार आधार में अपडेट कराना चाहिए।
- आधार विभिन्न सरकारी और गैर-सरकारी फायदों/सेवाओं का लाभ लेने में सहायता करता है।
- आधार में अपना मोबाइल नंबर और ईमेल आईडी अपडेट रखें।
- आधार सेवाओं का लाभ लेने के लिए एमआधार ऐप डाउनलोड करें।
- आधार/बायोमेट्रिक्स का उपयोग न करने के समय सुरक्षा सुनिश्चित करने के लिए आधार/बायोमेट्रिक्स लॉक/अनलॉक सुविधा का उपयोग करें।
- आधार की मांग करने वाले सहमति लेने के लिए बाध्य हैं।
- Aadhaar is proof of identity, not of citizenship or date of birth (DOB). DOB is based on information supported by proof of DOB document specified in regulations, submitted by Aadhaar number holder.
- This Aadhaar letter should be verified through either online authentication by UIDAI-appointed authentication agency or QR code scanning using mAadhaar or Aadhaar QR Scanner app available in app stores or using secure QR code reader app available on www.uidai.gov.in.
- Aadhaar is unique and secure.
- Documents to support identity and address should be updated in Aadhaar after every 10 years from date of enrolment for Aadhaar.
- Aadhaar helps you avail of various Government and Non-Government benefits/services.
- Keep your mobile number and email id updated in Aadhaar.
- Download mAadhaar app to avail of Aadhaar services.
- Use the feature of Lock/Unlock Aadhaar/biometrics to ensure security when not using Aadhaar/biometrics.
- Entities seeking Aadhaar are obligated to seek consent.



भारतीय विशिष्ट पहचान प्राधिकरण
Unique Identification Authority of India



पता:
W/O लक्ष्मी नारायण यादव, वॉर्ड नं. 64, कुशलपुर, शीतला
मंदिर के पास, रायपुर, रायपुर, रायपुर,
छत्तीसगढ़ - 492001

Address:
W/O Laxmi Narayan Yadav, ward no. 64,
kushalpur, near shila mandir, Raipur, Raipur,
PO: Raipur, DIST: Raipur,
Chhattisgarh - 492001



5336 4238 2758

VID : 9132 2789 9206 2489

1047

help@uidai.gov.in

www.uidai.gov.in



Scanned with OKEN Scanner