

SWASTIK DIAGNOSTIC CENTER

Plot No. 6, Near Prabhat Petrol Pump, Ashoka Garden, Raisen Road,
Bhopal, Mob.: 9302201756, 9131490711

Dr. Surendra S. Thakur
MBBS, DMRE
Consultant Radiologist
Former Registrar at J.J. Group of Hospital &
Asian Heart Institute (Mumbai)

Timings :

Mon. to Sat. : 9.00 am to 9.00 pm

Sunday : 10 am to 3 pm

Name : MRS. DAKSHNA	Age: 27Yrs	Sex : FEMALE
Ref By : Dr. SHALINI KESHARWANI MEHTA		Date : 22/12/2025

USG GRAVID UTERUS WITH NT/NB SCAN

This examination shows presence of an intrauterine gestational sac with a single embryo within.

- **Yolk sac is seen.**
- **Fetal cardiac activity is well visualized on the real time and colour Doppler study.**

The internal os is closed. Cervix measures 4.4 cm.

There is no evidence of any adnexal mass or free fluid in pouch of Douglas.

No evidence of subchorionic haematoma.

LMP : 18.09.2025

Menstrual Age: 13 wks 4 days .

CRL is 6.81 cm = 13 weeks 1 day of gestational age .

EDD by LMP ; 25.06.2026

EDD by USG ; 28.06.2026.

The Nuchal translucency ; 1.5 mm (within normal limit).

Nasal bone is well visualized.

DV flow is normal (triphasic waveform pattern; No evidence of any diastolic reversal of ductal flow).

IMPRESSION:

- **Single live intra uterine gestation of 13 weeks 1 day .**
- **EDD according to this ultrasound examination - 28.06.2026.**
- **Doppler study shows normal PI , RI ratio. of bilateral uterine arteries.**
- **Diastolic notching at left side uterine artery ; Follow up scan / doppler evaluation at 20-24 wks recommended .**

Persistence of notch beyond 18-22 weeks , bilateral Notching ,or Deeper notches are associated with higher risk of Pre-eclampsia/Pregnancy-induced Hypertension (PIH) , Intrauterine Growth Restriction (IUGR) , Placental Abruptio and adverse perinatal outcomes .

Suggest; Double marker test correlation

Report with thanks,

I (Dr. Surendra S. Thakur) have neither detected nor disclosed the sex of the fetus to anybody in any manner.

DR.SURENDRA S THAKUR

MBBS, DMRE

Time : Mon. to Sat. Morning 9.00 am to 9.00 pm Evening, Sunday : 10 am to 3 pm

CONS. SONOLOGIST

Facilities Available : Multi Slice CT Scan • 3D Ultrasonography
Colour Doppler Scan, Echo Cardiography, ECG, Digital X-Ray, TMT, Pathology
24x7 Emergency CT Scan Service & Ambulance Service Available





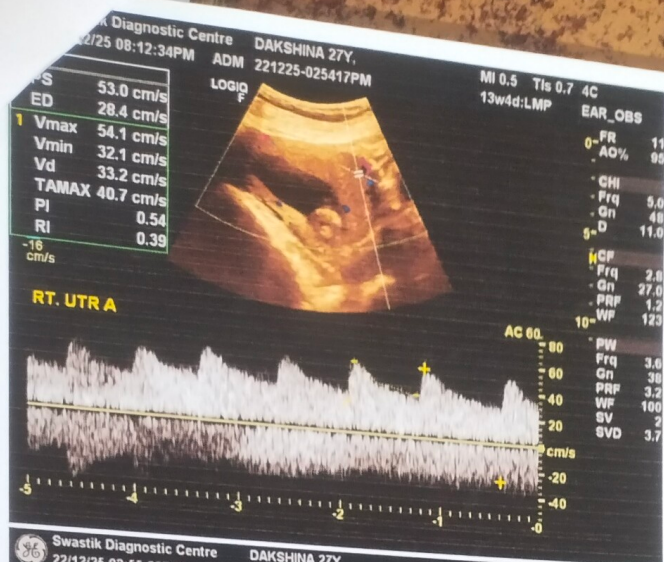

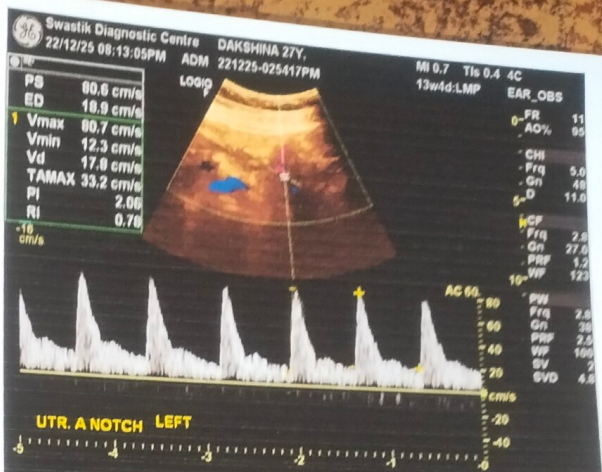

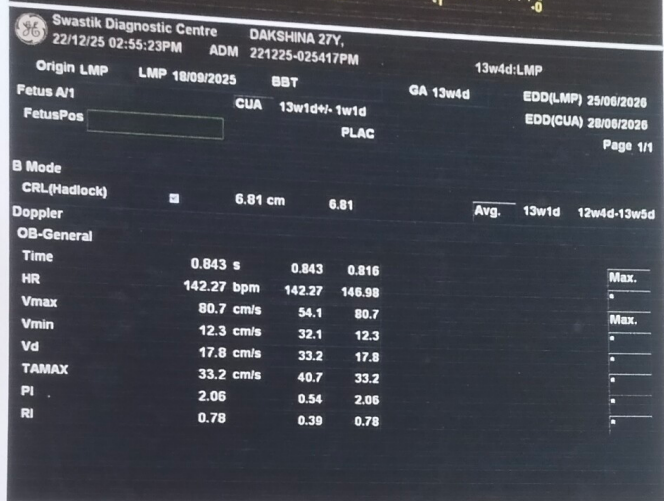

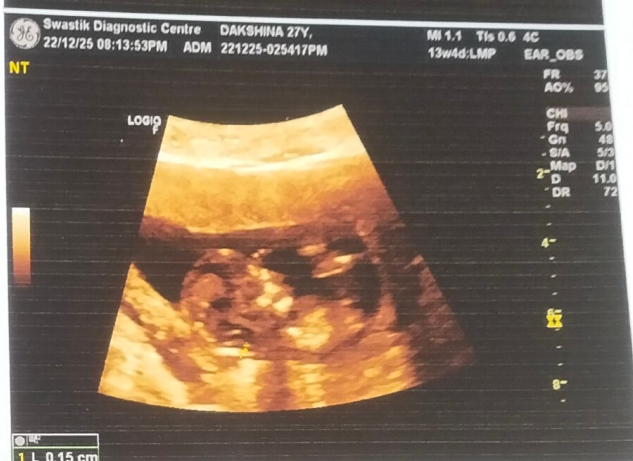

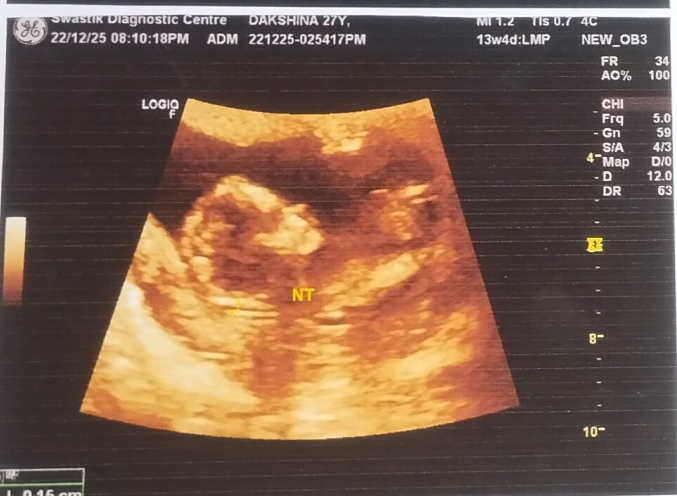

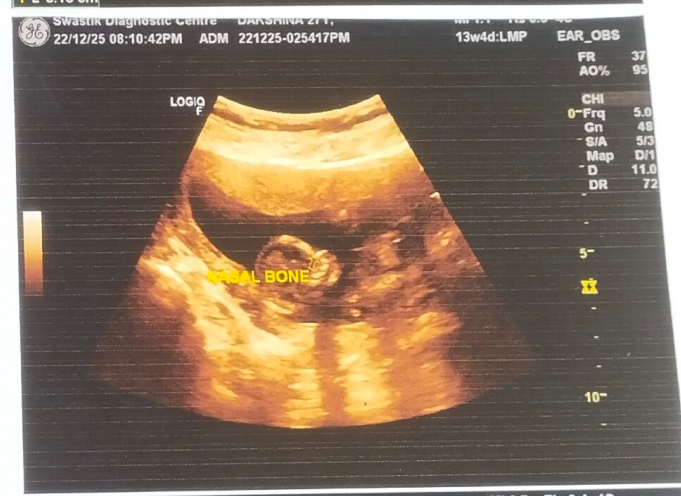

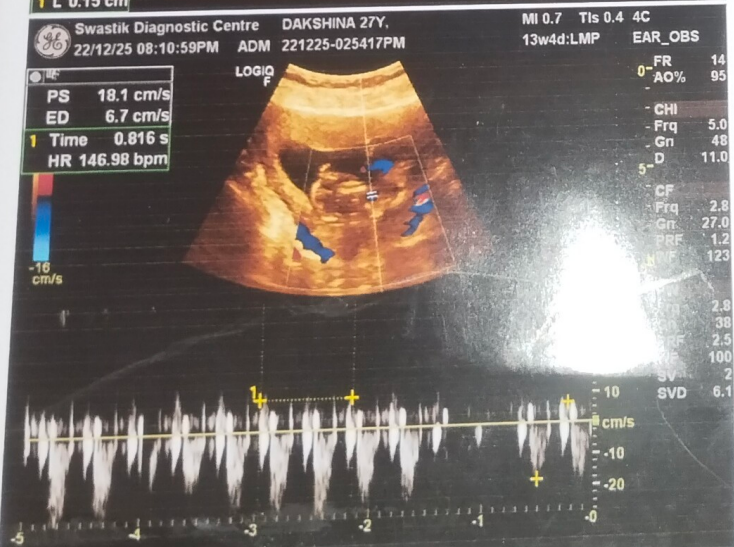

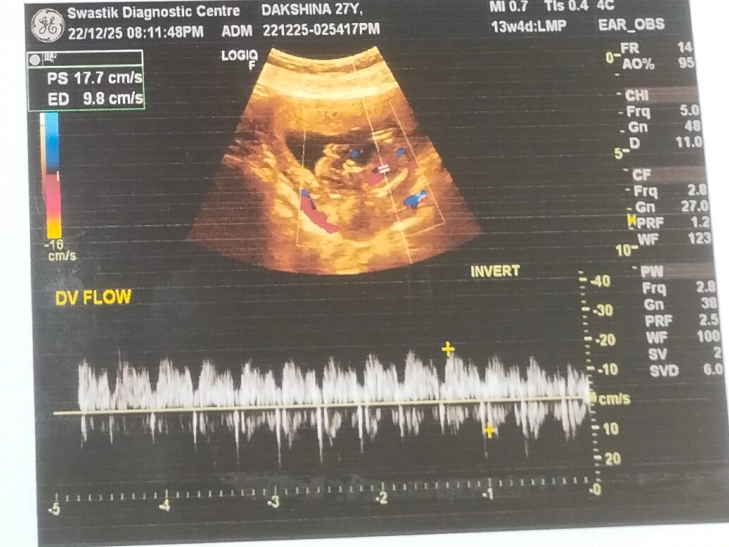

VISHESH
HOSPITAL

Dr. Nitya Agrawal

M.S.(Obgy) M.B.B.S. (Gold Medalist)
Consultant Gynaecologist
Reg no MMC 2019/05/4073

Ortho

(AS pattern)

Mrs. Dakshina Ubale

27yrs IF, Hazaripahad. ^{husband}
(AA₂ pattern)

LMP - 18/9/25

(VPT - true at home)

EDD - 25/6/26

Sonic EDD - (5/7/25)

married Since 5 months

Primigravida.

PH - N.S.

HE

Wt - 59.23 kg

Bp - 110/68

Chest - Clear

P/A - Soft -

P - 81/min

S.T.M - 2.6

HbA_{1c} - 5.1%

R

- T. AU-G NVP

or 1000 x 1 month

- T. Gestofit SR

300

1000 x 1 month

* - T. folvite 5mg

1000 x 1 month

- T. Pan 40 x 10 tablets

(खाली पैर)

Nitya

28/11/25

clo acidity, back pain

Wt - 59 kg

P - 83/min

BP - 110/70

SpO₂ - 98%

R

- T. Ondem ms
(3 rect) 1 box 5 days

- T. Dolo 650mg
(80s)

- Symp. Gelusis

2 tsp

1

nilis

→ NT scan at
13 wks

(do - 25th Dec.)

+ Dual markers

PLOT M

nt Demogra

DAKSHINA

nt ID: 2328192

2/01/1998

nents: EARLY

Study Info

Summary

6w2d

MP): 7w5d

(LMP): 25/06

: 18/09/2025

Measurement

Measurement

Biometry

n Sac Diam

Diam1

Diam2

Diam3

cities and H

t Rate

AKSHINA

RE



भारतीय विशिष्ट पहचान प्राधिकरण

Unique Identification Authority of India

पता:

D/O: सुखदेव उबनारे, पोस्ट पारडसिंगा, ग्राम चिखली खूर्द,
चिखली खुर, परडसिंगा, बैतूल,
मध्य प्रदेश - 460661

Address:

D/O: Sukhdeo Ubnare, post pardsinga, gram chikali
khurd, Chikhli Khur, PO: Paradsinga, DIST: Betul,
Madhya Pradesh - 460661



2210 2738 9903

VID : 9113 0547 0977 1021

Details as on: 03/04/2025

☎ 1947

| ✉ help@uidai.gov.in

| 🌐 www.uidai.gov.in



भारत सरकार
Government of India



Aadhaar no. issued: 26/01/2013



दक्षिणा उबनारे

Dakshina Ubhare

जन्म तिथि/DOB: 02/01/1998

महिला/ FEMALE

आधार पहचान का प्रमाण है, नागरिकता या जन्मतिथि का नहीं।
इसका उपयोग सत्यापन (ऑनलाइन प्रमाणीकरण, या क्यूआर कोड/
ऑफलाइन एक्सएमएल की स्कैनिंग) के साथ किया जाना चाहिए।

**Aadhaar is proof of identity, not of citizenship
or date of birth. It should be used with verification (online
authentication, or scanning of QR code / offline XML).**

2210 2738 9903

मेरा आधार, मेरी पहचान