

MANUSHREE IMAGING CENTRE

Dr. Mayank Ujjaliya
MD Radiodiagnosis
Reg. No.: MP-16150
Ex. Consultant Radiologist
Bansal Hospital, Bhopal
Ex. SR. PGIMER Chandigarh
Ex. Consultant Star Hospital, Ahmedabad

Pt. Name:	MRS. MANISHA W/O ROHIT	Age/Sex:	20 Years / Female
Ref. By:	DR. PUJA SINGH	Date:	24/12/2025

USG OBSTETRICS NTNB/EARLY ANOMALY SCAN

LMP- 25.09.2025 GA LMP- 12w6d.

Findings:

Single intrauterine gestation seen.

Changing lie and presentation.

Placenta -Anterior.

CRL- 67 mm corresponding to 13w0d.

Fetal heart rate 155 b/min.

Internal os is closed. Cervical length 4.0 cm.

First trimester anomaly scan

Nasal bone - present

Nuchal translucency (NT) measures - 1.5 mm (normal).

Normal ductus venosus waveform with positive 'a' wave.

Right uterine artery PI-2.42. Left uterine artery PI-1.83. Mean PI-2.12 (normal).

IMPRESSION: Ultrasound findings are suggestive of single live intra-uterine pregnancy. The approximate gestational age is around 13w0d.

EDD by USG-01.07.2026

I, Dr. Mayank Ujjaliya, MD declare that while conducting USG, I have neither declared nor disclosed the sex of her fetus to anybody in any manner.

DR. MAYANK UJJALIYA
MD (MP-16150)

Shop No. 4, C1 Square, Kolar Road, Bhopal

Ph: 0755-3597661, 9303614620

Timing : 9:00 am to 9:00 pm
Sunday : 10:00 am to 12:00 pm

This report is not valid for medico legal purpose

MANUSHREE IMAGING CENTRE

Dr. Mayank Ujjaliya

MD Radiodiagnosis
Reg. No.: MP-16150

Ex. Consultant Radiologist
Bansal Hospital, Bhopal
Ex. SR. PGIMER Chandigarh
Ex. Consultant Star Hospital, Ahmedabad

Pt. Name:	MRS. MANISHA W/O ROHIT	Age/Sex:	20 Years / Female
Ref. By:	DR. PUJA SINGH	Date:	24/12/2025

USG OBSTETRICS NTNB/EARLY ANOMALY SCAN

LMP- 25.09.2025 GA LMP- 12w6d.

Findings:

Single intrauterine gestation seen.

Changing lie and presentation.

Placenta -Anterior.

CRL- 67 mm corresponding to 13w0d.

Fetal heart rate 155 b/min.

Internal os is closed. Cervical length 4.0 cm.

First trimester anomaly scan

Nasal bone - present

Nuchal translucency (NT) measures - 1.5 mm (normal).

Normal ductus venosus waveform with positive 'a' wave.

Right uterine artery PI-2.42. Left uterine artery PI-1.83. Mean PI-2.12 (normal).

IMPRESSION: Ultrasound findings are suggestive of single live intra-uterine pregnancy. The approximate gestational age is around 13w0d.

EDD by USG-01.07.2026

I, Dr. Mayank Ujjaliya, MD declare that while conducting USG, I have neither declared nor disclosed the sex of her fetus to anybody in any manner.

DR. MAYANK UJJALIYA
MD (MP-16150)

Shop No. 4, CI Square, Kolar Road, Bhopal

Ph.: 0755-3597661, 9303614620

Timing : 9:00 am to 9:00 pm
Sunday : 10:00 am to 12:00 pm

This report is not valid for Medico legal purpose





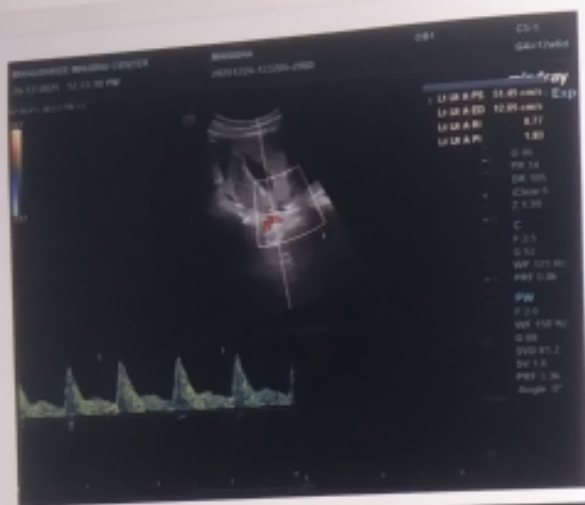

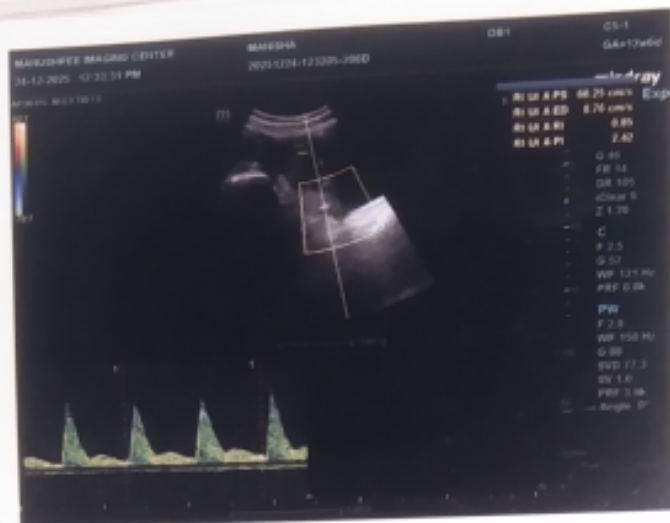

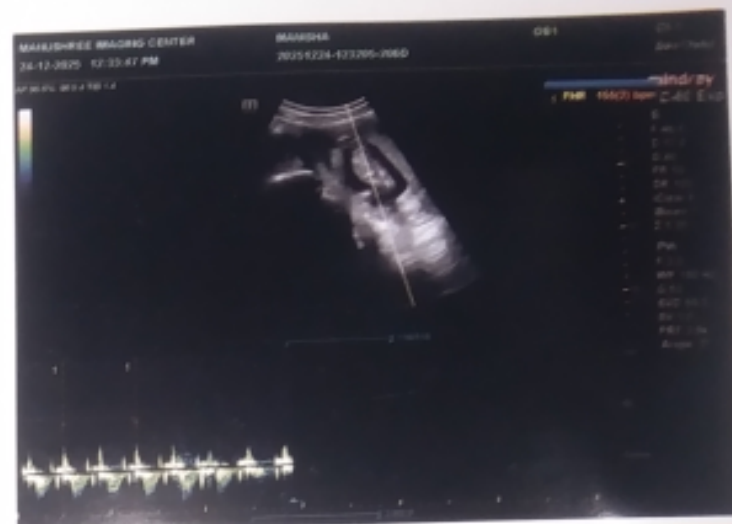

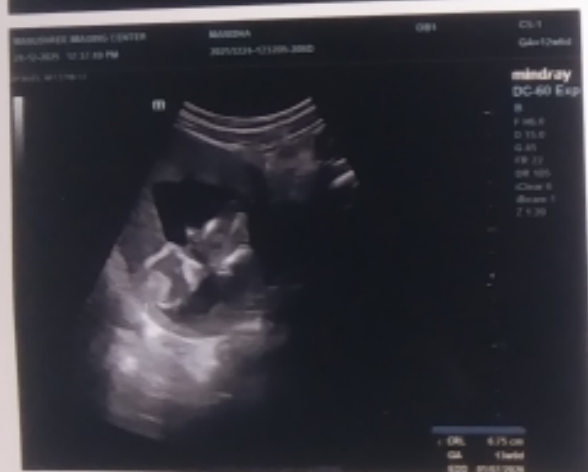

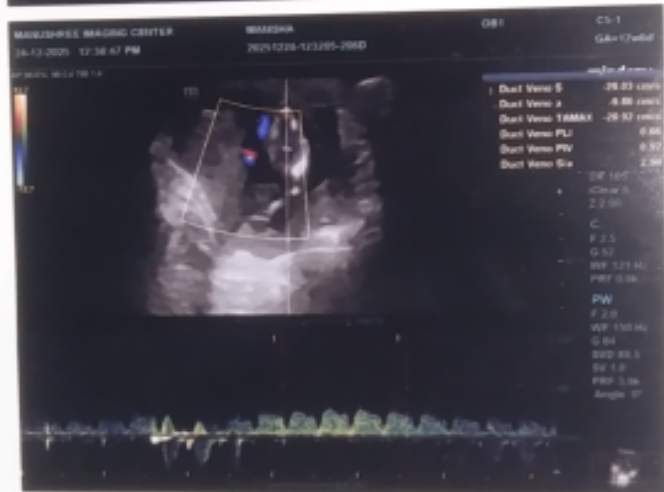

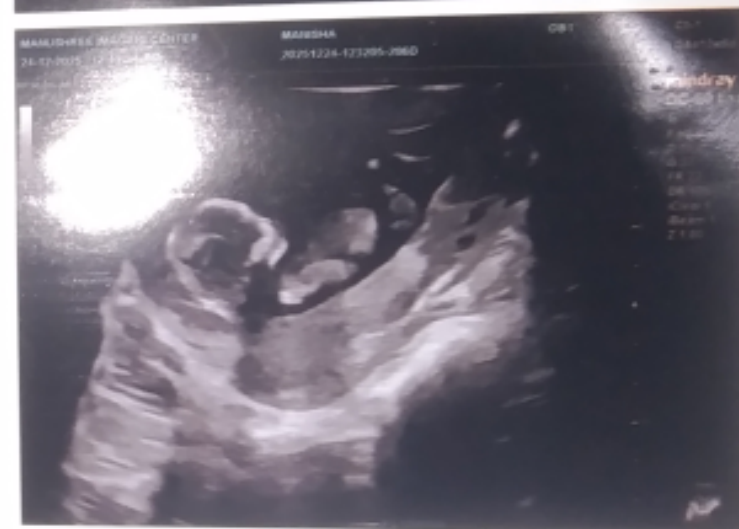

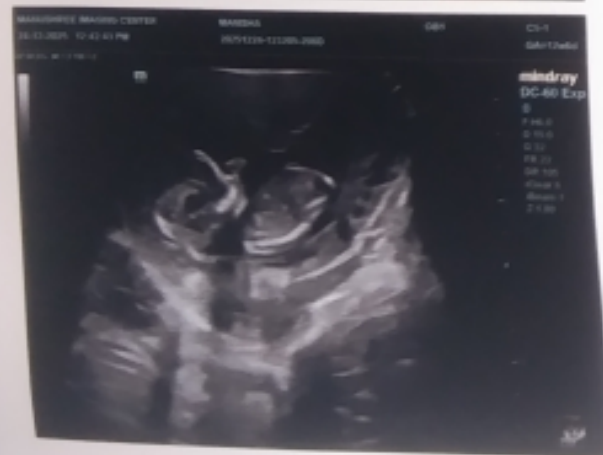

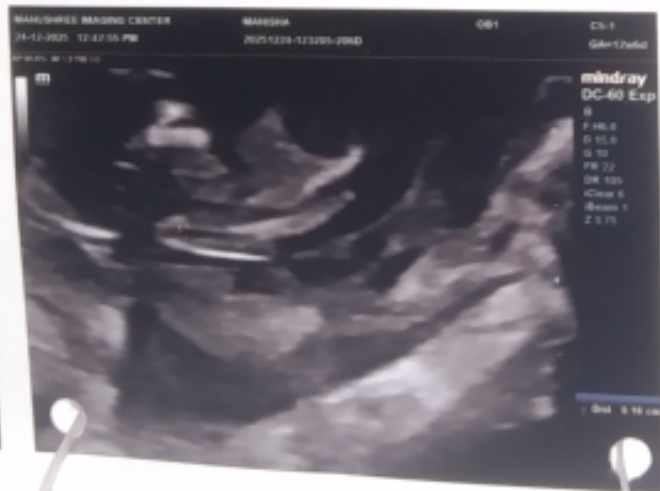

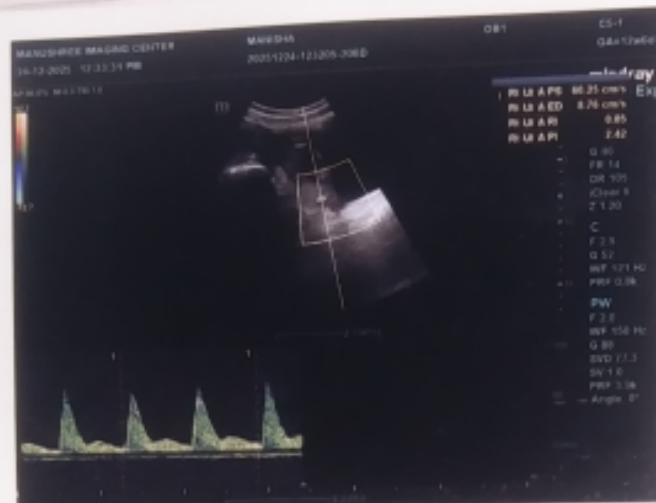

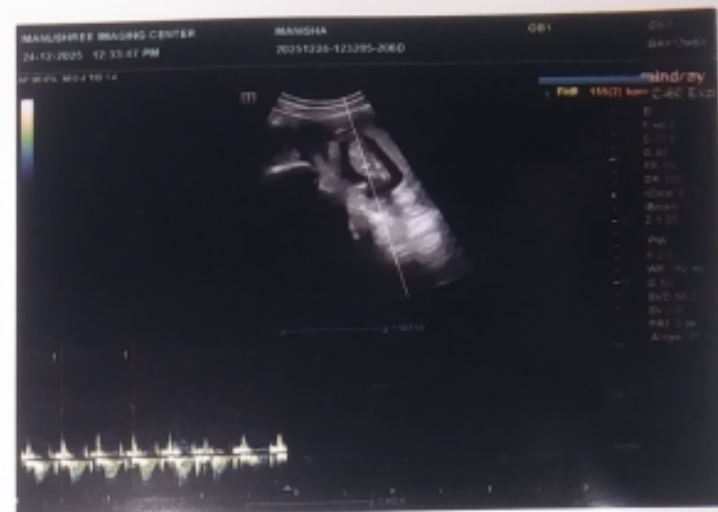

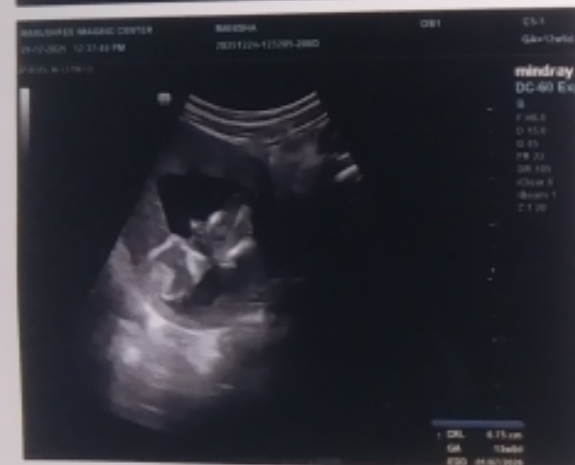

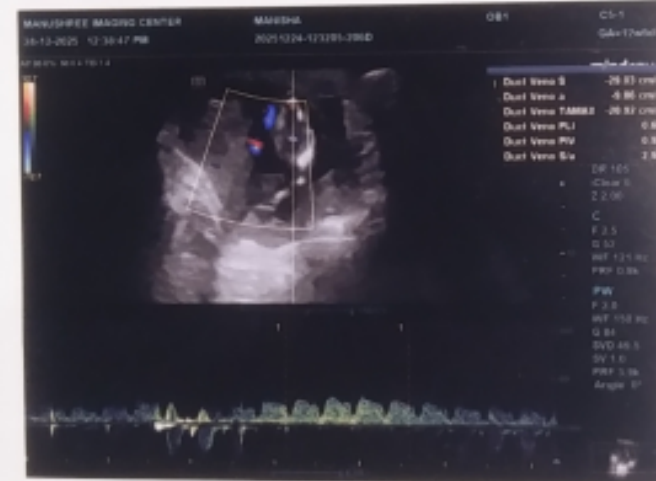

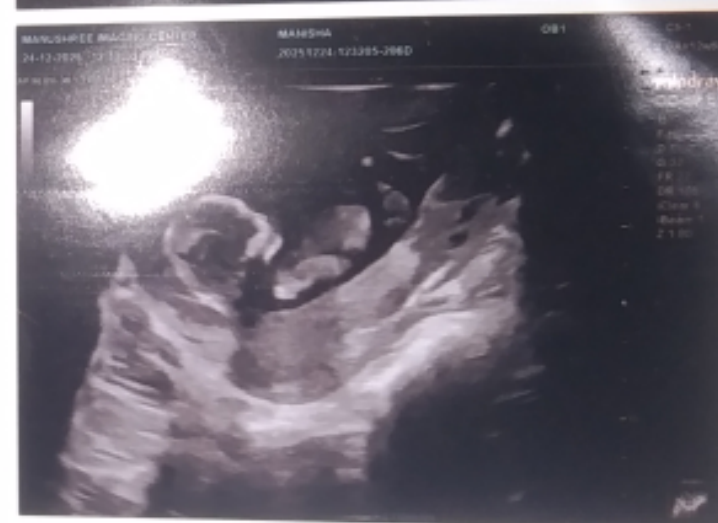

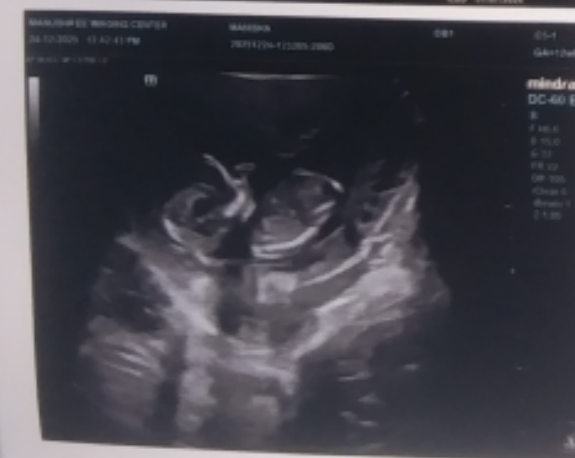

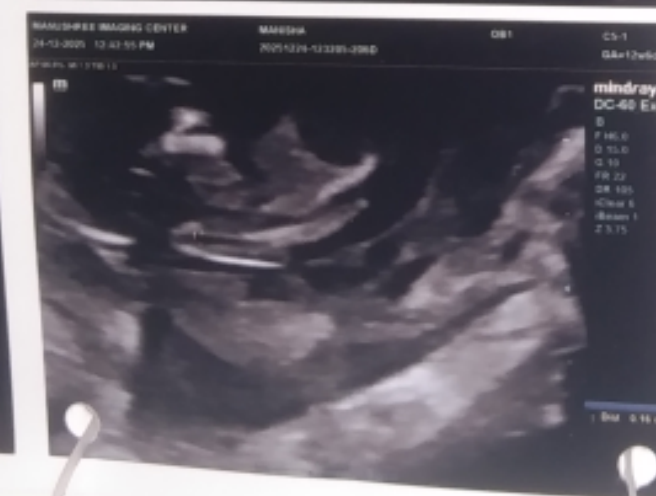

129

Mrs. Manisha
Mandoliya

DOB - 20/02/2005

Weight - 48 kg

Height - 5.5

Mobile No -

8435678667