

KATNI NURSING HOME

Dr. Uma Nigam
S., D.G.O.
Gynecologist & Obstetrician
A. 12737/MP

Shaheed Dwar, Nai Basti
KATNI - (M.P.)

☎ (Clinic) : 07622 - 422181

Mob - 9977479151

Consulting Time - 10 AM to 4 PM •

• 6 PM to 8 PM • (Sunday Closed) •

NAME -SAPNA VISHWA. AGE/SEX- 25Y/F
REF.BY - DR. SMT.UMA NIGAM (M.B.B.S,D.G.O)

T.V.S. OBSTETRCS SONOGRAPHY REPORT

- LMP-17/09/2025 G.A. 10 WEEKS 1 DAYS.
- EDD-24/06/2026
- UTERUS IS GRAVID AND SHOWS A GESTATIONAL SAC.
- TURGIDITY OF THE SAC IS MAINTAINED.
- CHORIODECIDUAL REACTION - GOOD.
- CARDIAC ACTIVITY NOTED.(HR- 180 bpm)
- FETAL POLE IS SEEN
- INTERNAL OS/ CX CANAL- CLOSED
- RT. OVERY - NORMAL. LT. OVERY - NORMAL.
- CRL- 19.8 MM corresponding to gestational AGE 8 WEEKS 4 DAYS.

OPINION - SINGLE LIVE INTRAUTERINE FETUS OF MEAN
GESTATIONAL AGE = 8 WEEKS 4 DAYS -/+1WEEKS
EDD(AUA)- 05/07/2026

Adv- NT, NB, SCAN.

Disclaimer-Possibility Of Missing Out Multiple Pregnancy Reamian There Because
Early Gestational Period.

DATE- 27/11/2025


DR.UMA NIGAM

All Observations, Interpretations, Diagnosis on Sonography / X-Rays are not to be considered as
final Diagnosis Reports must be correlated with clinical findings and result of other investigations.
Variations in final diagnosis may from Technical pitfalls as well as due to known false Result.

गर्भवस्था क-या भ्रुण की जाँच एवं हत्या दण्डनीय अपराध है।

12737

ID: E19280-26-12-25-47

SAPNA

Exam Date: 25-12-2019



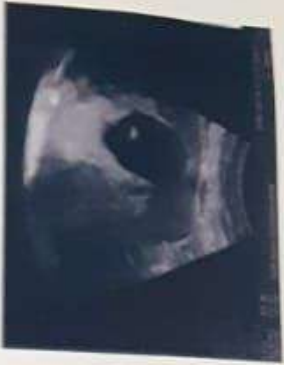

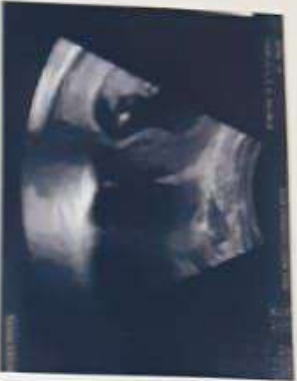

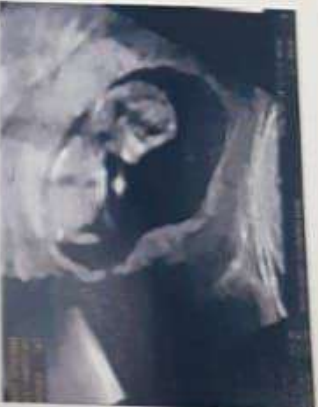

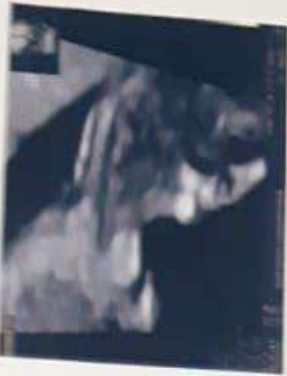

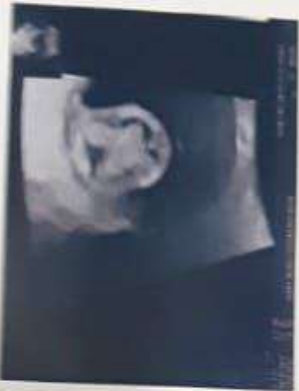

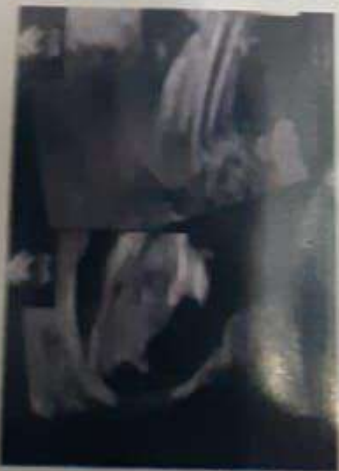

Nova Polyclinic

Diagnostic & Day Care Center



DR. ABDUL HAKEEM
M.B.B.S., M.D. (Radiodiagnosis)
LTMMC & GH (Sion Hospital), Mumbai
Consultant Interventional Diagnostic
Radiologist & Sonologist

• 3D/4D SONOGRAPHY • WHOLE BODY COLOR DOPPLER • TARGET SCAN • ECG/2D ECHO • DIGITAL X-RAY • FNAC

NAME
REF BY

MRS. SAPNA VISHWAKARMA
DR. UMA NIGAM

AGE/SEX : 25YR
DATE : 25/12

USG OBSTETRIC NT /NB SCAN

- This examination shows bulky uterus with early intra uterine pregnancy. There is a defined gestational sac with single embryonic pole.
- Foetal cardiac activity is present and is regular. FHR is 162 BPM.
- Placenta is along the **posterior wall** (grade 0 maturity), away from the internal OS.
- The internal os is closed. The cervical length is **adequate**. (Measures 2.9cm)
- Diencephalon: Normal
- Ductus venosus: Normal (No reversal of flow is seen)
- Tricuspid regurgitation: absent
- Fundic bubble: seen,
- Urinary bladder: Normal
- Both uterine arteries show normal PI. (Right uterine artery PI is 1.35 & left uterine artery PI is 1.95)
- Fetal movement: Present
- Both ovaries and adnexa are normal.
- Fetal parameters are as follows.

NUCHAL THICKNESS	0.8 mm
NASAL BONE	seen ms 2.9 mm
CRL	6.06 cm corresponds to 12 weeks 04 days
EDD (USG)	05/07/2026

IMPRESSION:

- SINGLE LIVE EARLY INTRAUTERINE GESTATION OF 12 WEEKS DAYS.
 - NORMAL NT NB SCAN.
- SUGGEST: DUAL MARKER & CLINICAL CORRELATION.

Please note

* I, Dr. ABDUL HAKEEM declare that while conducting ultrasonography scanning on MRS. SAPNA VISHWAKARMA I've neither detected sex of her fetus to anybody in any manner. The consent forms for the same are filled as per P.N.D.T. act rules.

DR. ABDUL HAKEEM

Thanks for reference.

CONSULTANT RADIOLOGIST
SION HOSPITAL
Registration no.

Examinations have their limitations, solitary radiological tests never confirm final diagnosis and they can only help in diagnosing the disease and other tests. Kindly interpret accordingly. Patient identity is not verified by Police, hence this report is NOT FOR MEDICOLEGAL PURPOSE. In case of error in the report the patient should contact the center immediately to have it corrected.

novadiagnosticcenter8@gmail.com 07622-489467

Mob. : 9

के बगल में, सागर पुल के पास, कटनी (म.प्र.) 483501, Timing : 09AM - 9PM (Sunday 0