

35. Mrs. Megha
Suman

26
F

dob - 07/08/1998

weight - 64 kg

height - 5'3"

6260773852

REG No.: NH/275/FEB-15





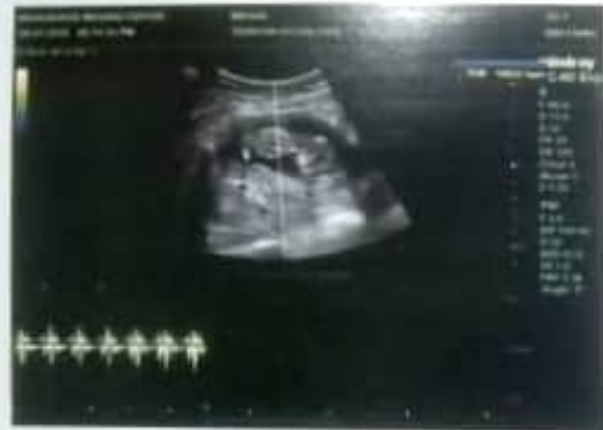

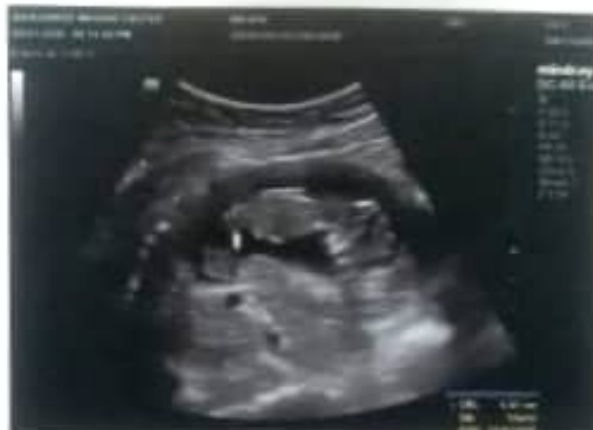

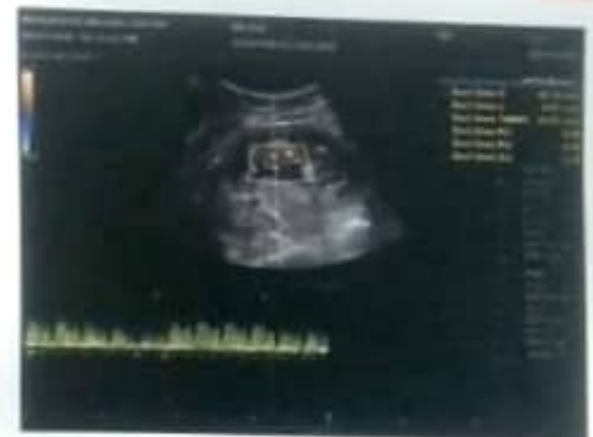

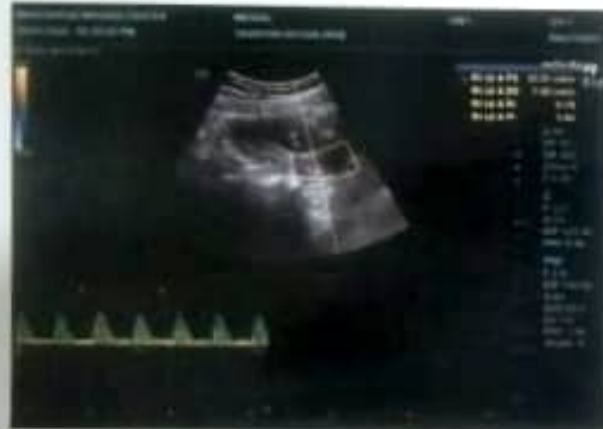

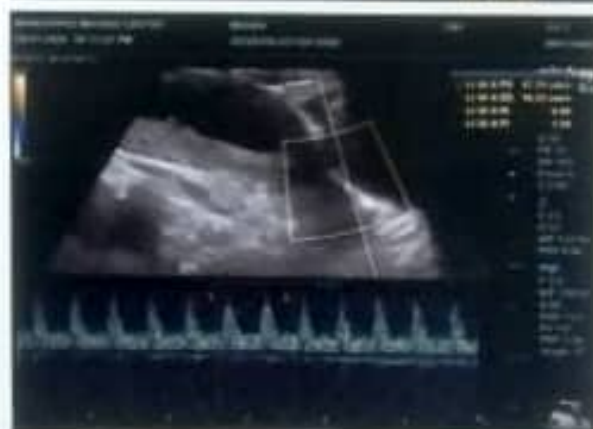

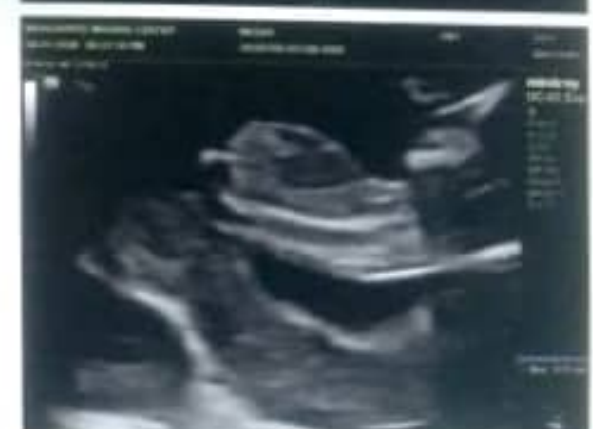

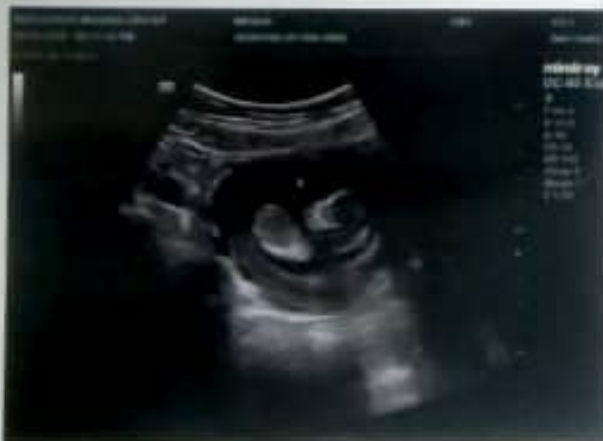

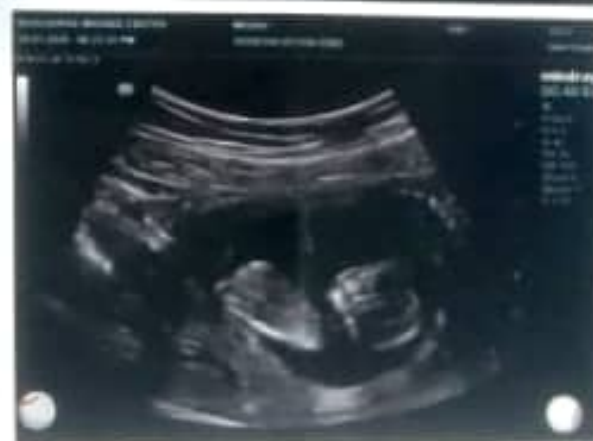

Sl. No.	Age	Sex	Ref. No.	Examination	Findings	Remarks
1	20	M		ECG	Normal	
2	20	M		ECG	Normal	
3	20	M		ECG	Normal	
4	20	M		ECG	Normal	
5	20	M		ECG	Normal	
6	20	M		ECG	Normal	
7	20	M		ECG	Normal	
8	20	M		ECG	Normal	
9	20	M		ECG	Normal	
10	20	M		ECG	Normal	



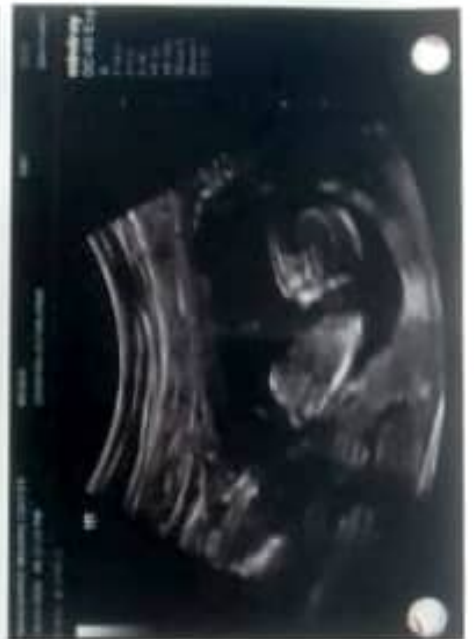

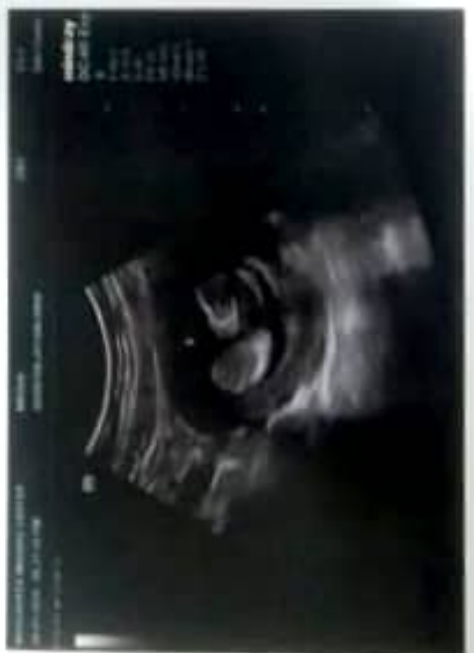

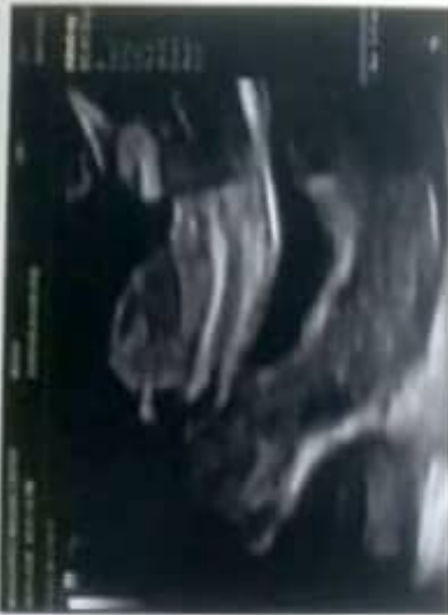

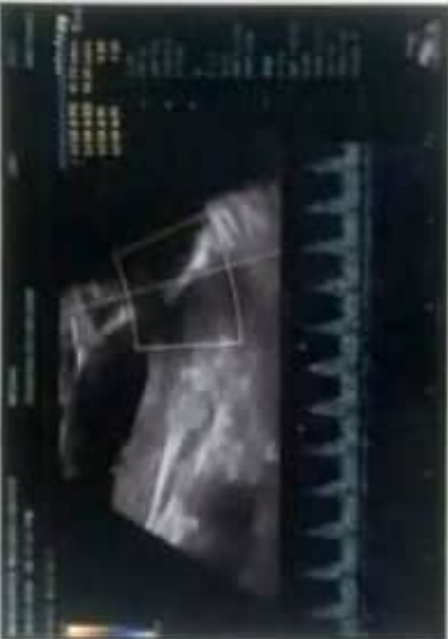

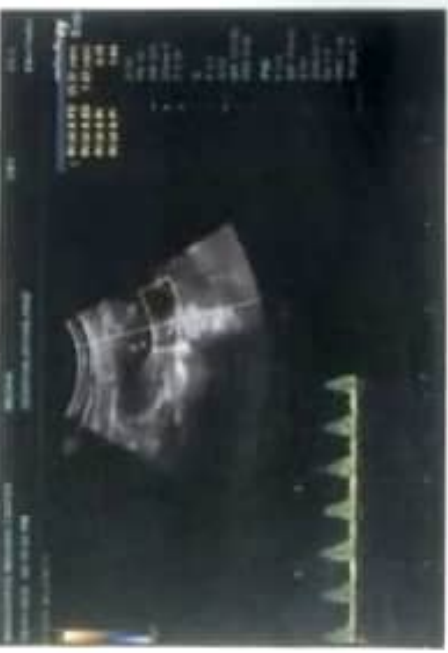

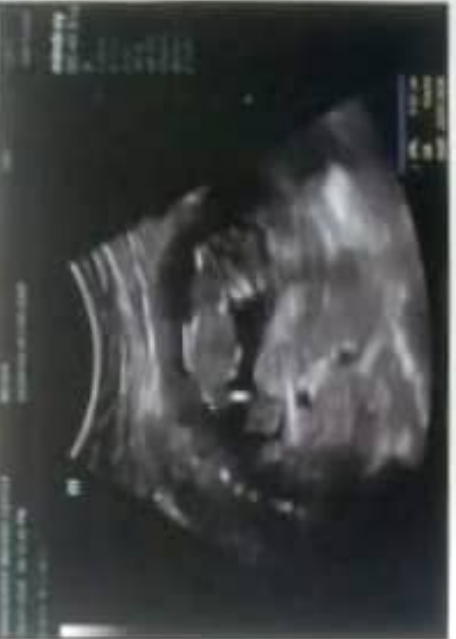

MANUSHREE IMAGING CENTRE

Dr. Mayank Ujjaliya
MD Radiodiagnosis
Reg. No. MP-16150

Ex. Consultant Radiologist
Bansal Hospital, Bhopal
Ex. SR. PGIMER Chandigarh
Ex. Consultant Star Hospital, Ahmedabad

Pt. Name:	MRS. MEGHA SUMAN	Age/Sex:	26 Years / Female
Ref. By:	DR. PUJA SINGH	Date:	08/01/2026

USG OBSTETRICS NTNB/EARLY ANOMALY SCAN

LMP- 10.10.2025

GA LMP- 12w6d,

Findings:

Single intrauterine gestation seen.

Changing lie and presentation.

Placenta -Posterior.

CRL- 55 mm corresponding to 12w1d.

Fetal heart rate 168 b/min.

Internal os is closed. Cervical length 4.2 cm.

First trimester anomaly scan

Nasal bone - present ✓

Nuchal translucency (NT) measures - 1.1 mm (normal). ✓

Normal ductus venosus waveform with positive 'a' wave.

Right uterine artery PI-1.54. Left uterine artery PI-1.24. Mean PI-1.54 (normal).

IMPRESSION: Ultrasound findings are suggestive of single live intra-uterine pregnancy. The approximate gestational age is around 12w1d. ✓

EDD by USG-22.07.2026

I, Dr. Mayank Ujjaliya, MD declare that while conducting USG, I have neither declared nor disclosed the sex of her fetus to anybody in any manner.


DR. MAYANK UJJALIYA
MD (MP-16150)

Shop No. 4, Ct Square, Kolar Road, Bhopal
Ph. 0755-3597661, 9303614620

Timing: 9:00 am to 9:00 pm
Sunday: 10:00 am to 12:00 pm

This report is not valid for Medical legal purpose



Scanned with OKEN Scanner