

MRS. NAIMA KHATOON

Age - 26 y / Female

Dr. - PRATIBHA ARCHANA DAS  
(obs gyn)

Test - Quadruple marker

Weight - 50 kg, Height - 4.8"

DOB - 16/01/1999



# GB DIAGNOSTICS

◆ SPIRAL CT SCAN ◆ DIGITAL X-RAY ◆ OPG ◆ 4D COLOR DOPPLER SONOGRAPHY ◆ EEG

C1-C2/19, Opposite Nagar Nigam Zone Office (Pani Tanki), Near Niharika Cinema, KORBA (C.G.)

## Dr. Harpal Singh

M.B.B.S., D.M.R.D (Mumbai)

Reg. No. : C.G.M.C. 1195/07

Sunday Closed

Consultant Radiologist, Sonologist  
Ex. Registrar : Nair & Nanawati Hospital, Mumbai  
Ph. : 07759-227700, M : 9893254400  
--Reporting Time : 10 AM to 6 PM--

Name : NAIMA KHATOON  
Ref. By Dr. : PRATIBHA A. DAS, MS [ NTPC ]

Date : 10-01-2026  
Age/Sex : 26 / F

### OBSTETRICS SONOGRAPHY

( LEVEL 2 / ANAMOLY SCAN )

\* L.M.P. 10/08/2025 GA: 21 WKS 06 DYS EDD: 17/05/2026

#### OBSERVATIONS:

- There is a single, live, normal intrauterine gestation.
- Foetal Movements : (++) Visualised normal
- Foetal Cardiac Pulsation's : (++) Visualised normal, HR: 169 B/min.
- Presentation : **Breech AT PRESENT /**
- Lie : Longitudinal
- Attitude : Flexion
- Foetal Spine : Posterior & Left. of Maternal spine .

#### FOETAL PARAMETERS:

- B.P.D. : 52.2 mm. compatible with 21 wks. 6 dys.
- Femur Length : 39.2 mm. compatible with 22 wks. 4 dys.
- Head Circumference : 194 mm. compatible with 21 wks. 5 dys.
- Abdominal Circumference : 165 mm. compatible with 21 wks. 4 dys

#### ESTIMATED FOETAL WEIGHT

: >> 469 ± 5% << gms. (By two formulas).

**PLACENTA** : >> It is in upper segment located Anteriorly & shows grade II Maturity .

**AMNIOTIC FLUID** : Adequate for Gestational age (AFL IS 13.7 PRESENTLY)

Cervix : Normal

#### EVALUATION FOR FOETAL ANOMALIES:

##### HEAD:

The falx cerebri is in the mid line. Both lateral ventricles are normal in size. Posterior fossa is normal. No intracranial lesion seen.

##### SPINE:

Entire spine visualised in longitudinal and transverse axis. Vertebrae and spinal canal are normal.

##### FACE:

Fetal face is seen in the coronal and profile views. Both orbits, nose and mouth appeared normal.

##### THORAX:

Heart is in the mid position. Normal cardiac situs. Four chamber view normal. Outflow tracts appears normal. Both lungs seen. No Effusion.

##### ABDOMEN:

Abdominal situs appears normal. Stomach, bladder and both foetal kidneys appear normal. No evidence of foetal ascites.

##### EXTREMITIES:

All fetal long bones visualised. No abnormality is noted in the foetal limbs.

#### IMPRESSION >

- SINGLE, LIVE, NORMAL, INTRAUTERINE GESTATION OF **SONAR AGE 22 - 23 WKS (± 1 WEEK)**
- THE SONAR AGE CORRESPONDS TO THE G. AGE (BY L.M.P.)**
- THE ASSIGNED EDD IS 17/05/2026 (± 1 WEEK)**
- NO OBVIOUS FOETAL ANOMALIES ARE SEEN.

##### NOTE:-

- THE SCIENCE OF RADIOLOGICAL DIAGNOSIS IS BASED ON THE INTERPRETATION OF VARIOUS SHADOWS PRODUCED BY BOTH THE NORMAL AND ABNORMAL TISSUES AND ARE NOT ALWAYS CONCLUSIVE.
- RADIOLOGICAL DIAGNOSIS IS NOT A TISSUE DIAGNOSIS AND IS RATHER A PROFESSIONAL INTERPRETATION OF THE IMAGES OF THE TISSUES PRODUCED BY SOPHISTICATED INSTRUMENTS (SUBJECT TO TECHNICAL PITFALLS AND LIMITATIONS) TO HELP DOCTORS / CLINICIANS FOR BETTER PATIENT MANAGEMENT.
- CLINICAL CORRELATION IS MANDATORY FOR REACHING THE FINAL IMPRESSION, NOT FOR MEDICOLEGAL PURPOSE.

**DECLARATION** :- I, DR. HARPAL SINGH DECLARE THAT WHILE CONDUCTING ULTRASOUND ON THE ABOVE PATIENT, I HAVE NEITHER DETECTED NOR DISCLOSED THE SEX OF HER FETUS, TO HER OR ANYONE ELSE IN ANY MANNER, AS PER, 'PNDT ACT, 94' (RUDE 10/A) & MONITOR SUPREME COURT GUIDELINES.

**Thanks for the referral**

PLEASE CORRELATE WITH CLINICAL & OTHER LAB. FINDINGS.

**DR. HARPAL SINGH**

M.B.B.S. D.M.R.D ( MUMBAI )

CONSULTANT RADIOLOGIST & SONOLOGIST



Shot on Y11  
THE FETAL ANOMALIES CAN NOT BE DETECTED BY SONOGRAPHY AND DETECTION OF FOETAL ANOMALIES DEPENDS ON GESTATIONAL AGE, FOETAL  
POSITION, AND THE SKILL OF THE SONOLOGIST. THE PRESENT REPORT IS FOR CLINICAL CORRELATION ONLY.  
THE PRESENT REPORT IS FOR CLINICAL CORRELATION ONLY.





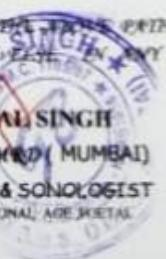

atient Name: **NAIMA KHATOON** Age/Gender:  
escribed By **Dr. Pratibha Archana** Doctor's Designation:  
ctor: **Das**  
DNo: **N2517017691** Unique ID:  
Address: **JAMNIPALI**

**ITEM NO**      **DESCRIPTION**

## CHARGES

100

Net Amount: ₹ 100/- (Rupees, One Hundred Only)

*valid for single consultation only.*

*Signature*

Op - 110170mm  
24 - 50kg

Light At.

unp 10/92 25

Adi 0509 overall 113d + Anamely scan

Robert

case on 10/126. SICK 22-23 am.  
, went

26. SLUR  
breath, at present  
feel 4012 51.

## Quadruple test

Brachy scan - Head  
eyne

Heart  
spine  
face  
thorax  
Abdomen

Blank:

left

Cop megruress 200 mts 21m.

Can typed at 100 mts 21m  
0

Can basal / Recal 500 mts 21m  
0

quadraple test

Can Top 700 mts 21m  
0

Sup mobil 200 mts 0m

Maintain 200 mts with medik

Cop Can D3 1000 mts 24m  
0

200 mts

bullock