



SHREE DIAGNOSTICS

Choudhary Sweets Lane, Near UCO Bank, Samanpura, Raja Bazar, Patna-800014

REPORT OF M-MODE / 2 -DIMENSIONAL / DOPPLER / COLOUR FLOW MAPPING /
CONTRAST ECHOCARDIOGRAPHY,

Name : **MRS. SONI YADAV**

LMP:- 06.09.2025

Date ; 16.01.2026

Age Years

Refd. By : **K. H. F. HOSPITAL PATNA**

USG FOR FETAL WELL BEING

NUMBER : SINGLE

LIE : Variable

PRESENTATION : Variable

Measurements	Cms.	Weeks	Days
Biparietal diameter (BPD)	4.18cm	18Wks	5Days
Head Circumference (HC)	16.08cm	18Wks	6Days
Abdominal circumference(AC)	13.42cm	18Wks	6Days
Femur Length(FL)	2.72cm	18Wks	2Days



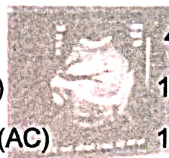

Estimated Fetal Age 18wks 5days

E.D.D : 14.06.2026

Approx weight 250 $\pm$ 37gms.

F.H.R : 142beats/min

F. Movement Present .

Placenta Upper Posterior (Grade I maturity)

Umbilical Cord 3 vesseled

Liquor Adequate, Largest pocket- 5.3cm

Cervical Length 5.0cm.

IMPRESSION : (1)Single live intrauterine fetus of 18wks 5days approx of gestational age in variable lie & presentation.
(2)Liquor is adequate.

I DR. JAISHREE declare that while conducting ultrasound on Mrs.SONI YADAV. I have neither detected nor disclose the sex of her fetus to anybody in any manner.

Radiologist

Dr. Jaishree

MBBS.DMRD
Reg. no.BCMR 31018

16/1/26

Note: This study does not guarantee detection of all congenital anomalies. Detection of fetal anomalies depends on the gest. age, fetal position, adequacy of liquor & other variables at the time of scanning. An anomaly can also be missed due to changing fetal position, p. in relation to fetal limbs & heart. Hence all congenital anomalies may not be detected on a single scan. This study does not include fetal echo. Hence cardiac anomaly cannot be entirely excluded.

Facilities : • ECG • Digital X-Ray (300 MA Siemens) • All Contrast Studies (IVP, RGU-MCU, HSC etc.)
• USG (Ultrasound) + Colour Doppler • Echo Doppler • Trans Vaginal USG (TVS) • Vascular Doppler • TMT • PFT • Holter
Time : 9.30 AM to 7.30 PM (Monday to Saturday); 9.30 AM to 1.30 PM (Sunday)

(Please co-relate clinically. not for medico-legal purpose)