

SONO

IMAGING CENTRE

PNDT Reg No. 428

Facilities :

Whole Body Sonography,
Colour Doppler,
Small Part & Transvaginal USG
DIGITAL X-RAY

Dr. Siddharth M. Betala
MBBS, DMRE (Mumbai)
Reg. No. 2006/04/2213
M.: 9146543914

Dr. (Mrs.) Priyanka Samdadiya (Betala)
MBBS, DMRD (Mumbai)
DMRE (Mumbai)
Reg. No. 2010/05/1826

NAME PAYAL
REF BY DR ARCHANA TRIPATHI
L. M. P. 14/10/2025

DATE 15/1/2026
E. D. D. By 21/7/2026
L.M.P.

ULTRASOUND OF PELVIS(NT SCAN)

Uterus is anteverted & contains a single gestation sac . It contains a live embryo of 6.5 cms. crown to rump length, which corresponds to 12weeks 6 day of gestation.

BPD : 2.24 cm

Fetal cardiac activity is normal. FHR : 193 bpm

Good decidual reaction is seen. No evidence of chorionic haemorrhage is seen. Myometrial echoes are uniform. Cervix and vagina are normal. Cervical length is 3.3 cm

EDD: 24/7/2026

Nuchal translucency: 1.93mm

Nasal bone present . Facial angle is normal.

Ductus venosus shows normal waveform with positive a wave.

Bilateral uterine arteries show normal mean pulsatility index.

Both ovaries show normal size, shape and echogenecity.

There is no mass lesion in the pelvis.

Both the parametria are free.

No evidence of fluid is seen in pouch of Douglas.

Urinary bladder shows normal shape and contour.

IMPRESSION :- SINGLE LIVE INTRAUTERINE GESTATION OF 12WEEKS 6 DAYS IS SEEN.

I DECLARE THAT WHILE UNDERGOING ULTRASONOGRAPHY ON PATIENT, NEITHER DETECTED NOR DISCLOSED THE SEX OF THE FETUS TO ANYBODY IN ANY MANNER

Dr. (Mrs.) Priyanka Samdadiya (Betala)
Consultant Radiologist

Save The Girl Child

Dr. Siddharth M. Betala
Consultant Radiologist

Shop No. 51, Parshwa Complex, Plot No.11, Near Bank of Maharashtra, Bhagwan Sambhavnath Mandir Square,
Old Bhandara Road, Wardhaman Nagar, Nagpur-440008. Ph.: (0712) 3159855



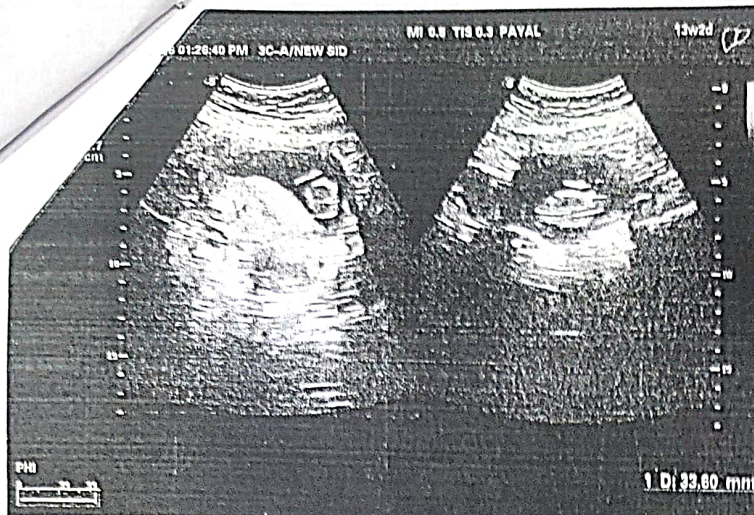

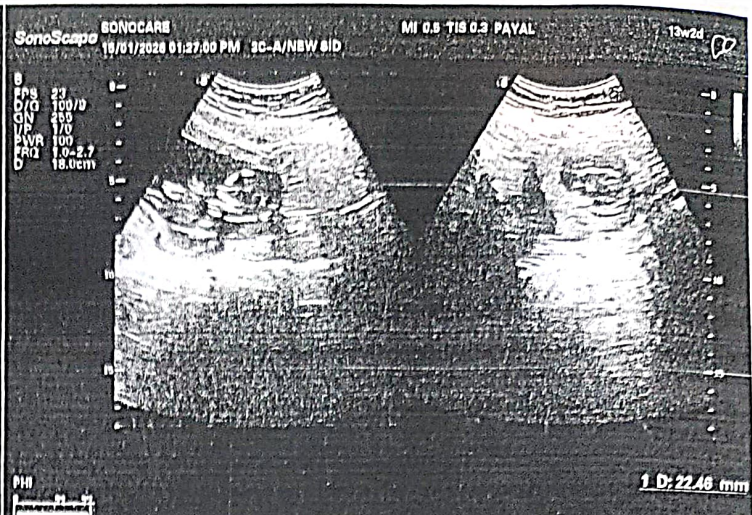

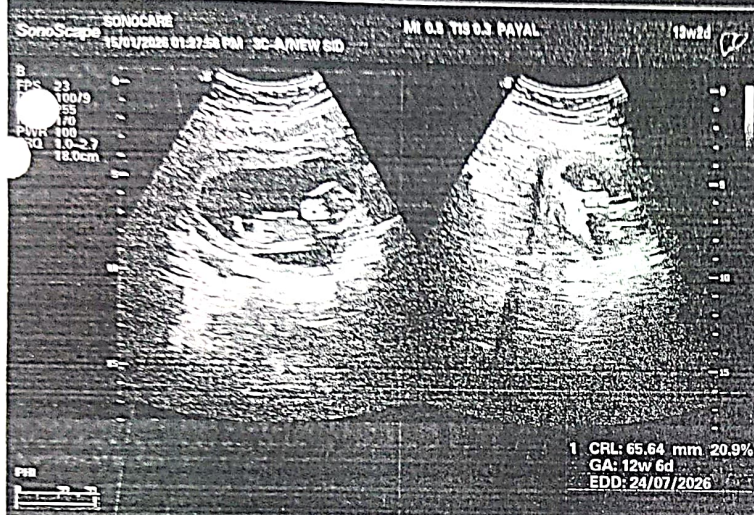

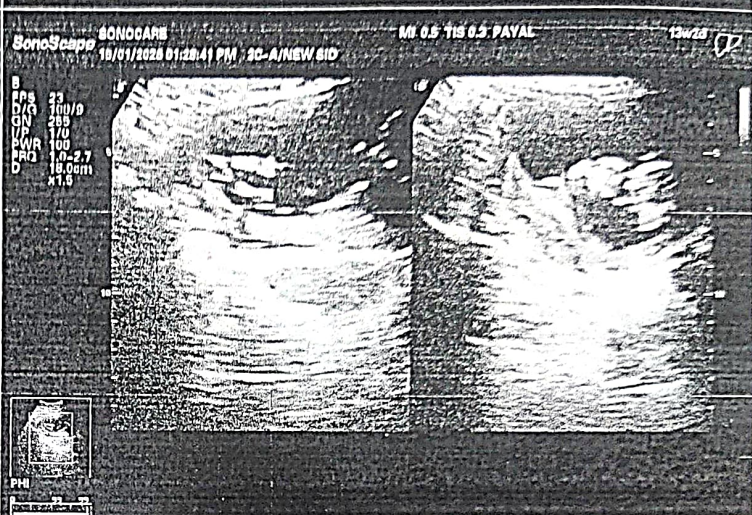

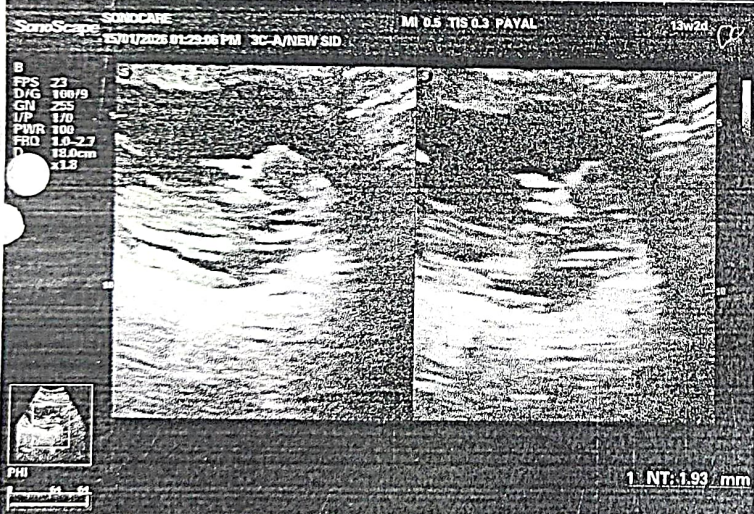

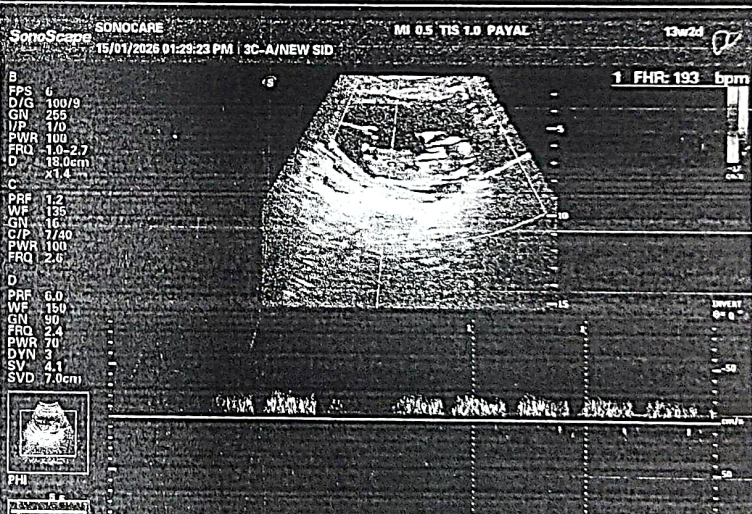

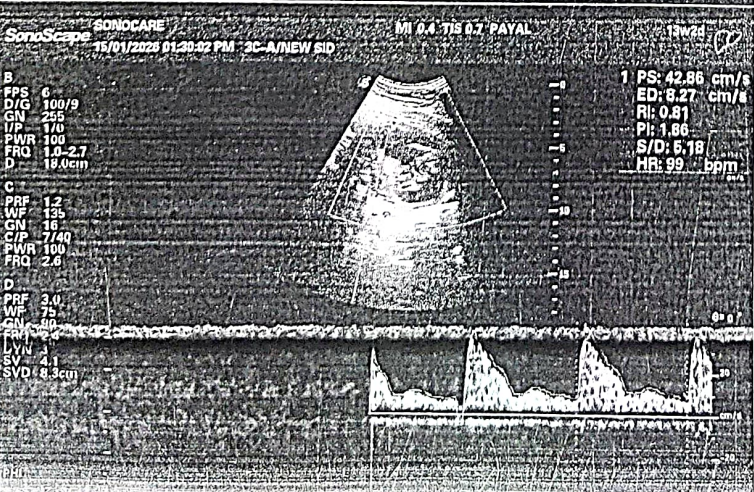

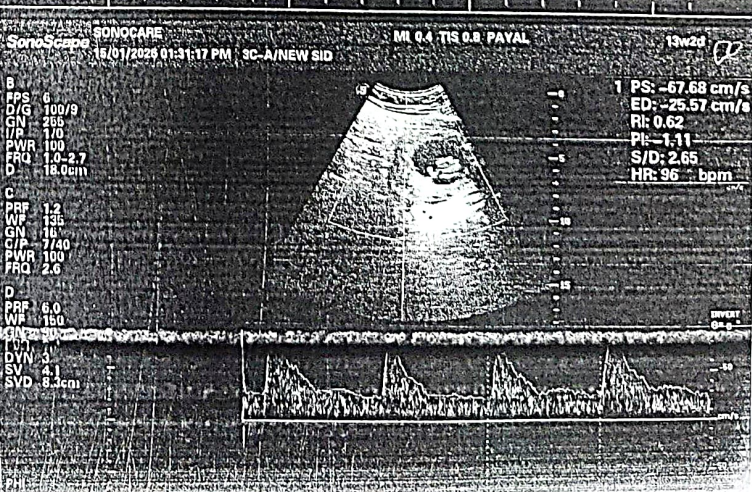

Height - 5.1 inch.

Weight - 57 kg

LMP - 14-10-25

Bl. Group - B +ve

D.O.B - 9-09-1996.