

Ultrasound Image Report

Page 1 of 1

Patient

ID
Name
Birth Date
Gender

22-01-2026-0002
MRS.KAVITA 21YR
Other

Exam

Accession #
Exam Date
Description
Sonographer

22012026



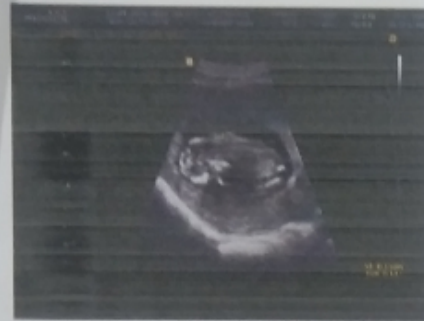

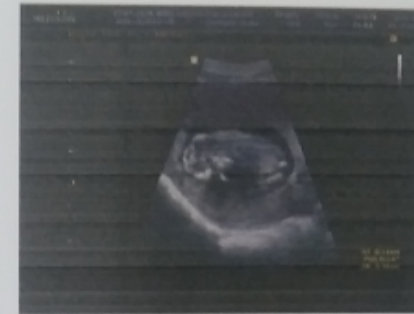

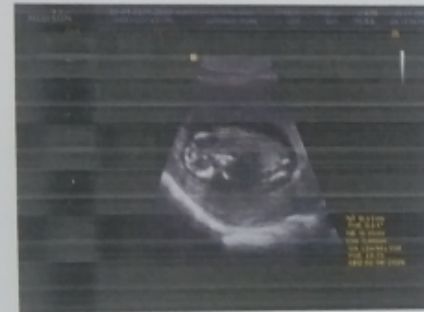

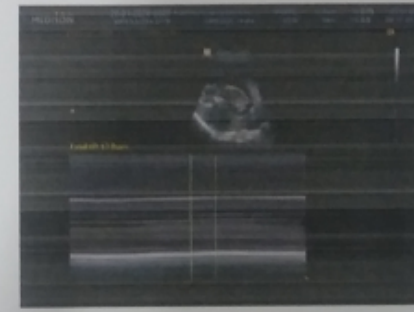

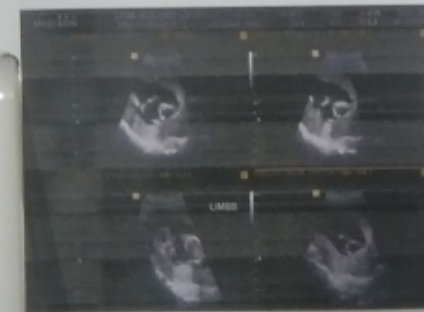

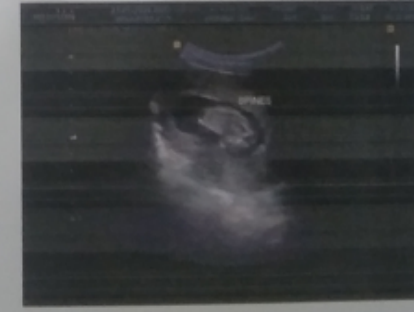

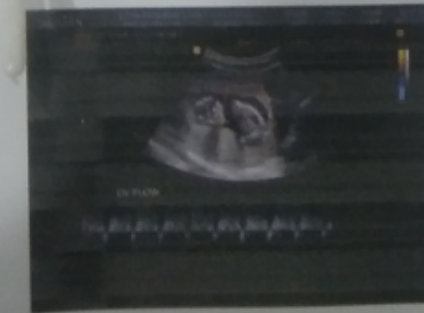

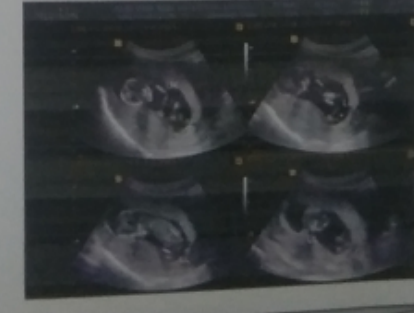

Dobule

Ultrasound Image No

Page 1 of 1

Patient

Exam

ID	22-01-2026-0002	Accession #	
Name	MRS.KAVITA 21YR	Exam Date	22012026
Birth Date		Description	
Gender	Other	Sonographer	

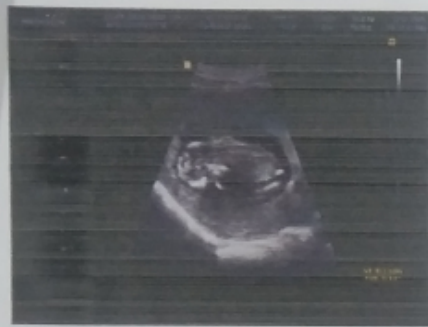

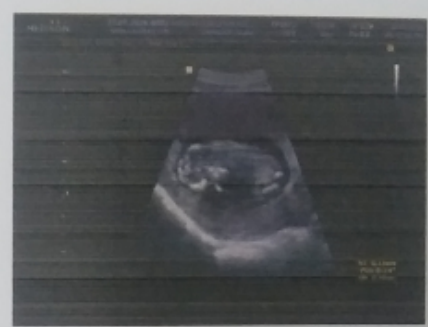

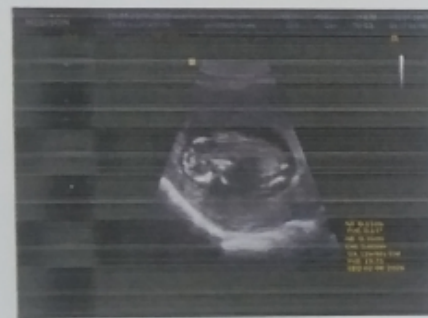

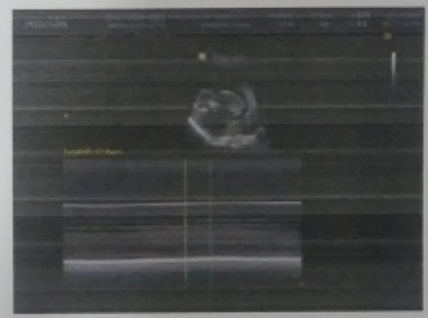

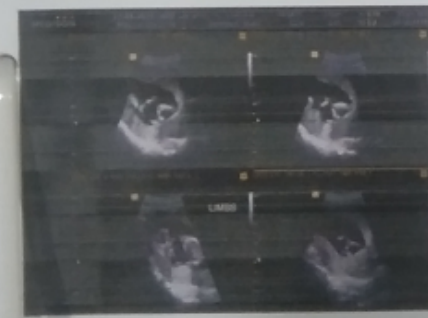

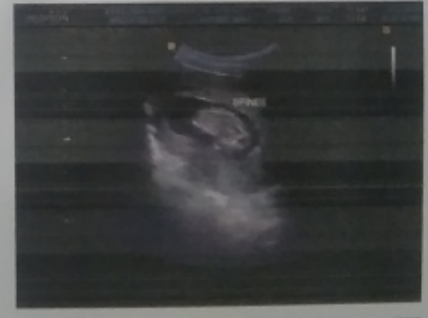

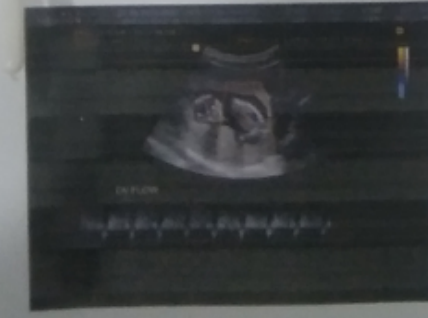

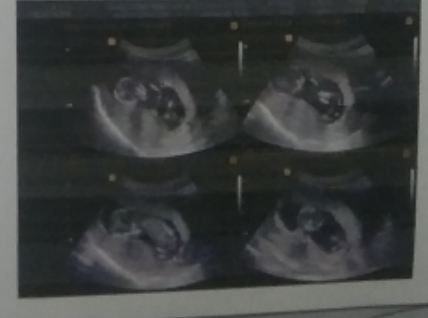

Dobule

Ultrasound Image Report

Page 1 of 1

Patient		Exam	
ID	22-01-2026-0002	Accession #	
Name	MRS.KAVITA 21YR	Exam Date	22012026
Birth Date		Description	
Gender	Other	Sonographer	



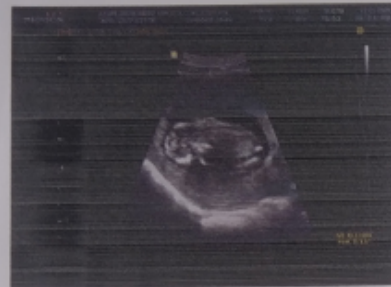

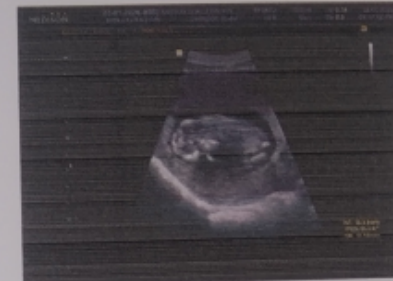

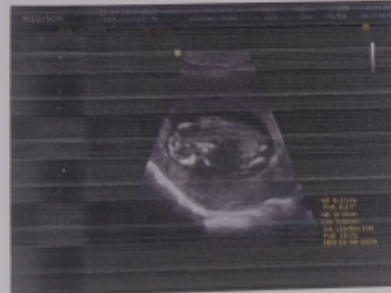

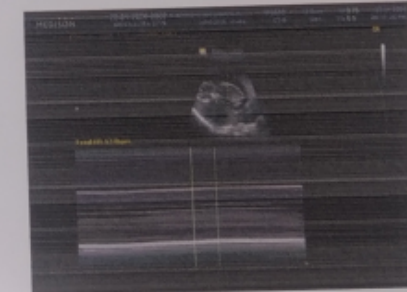

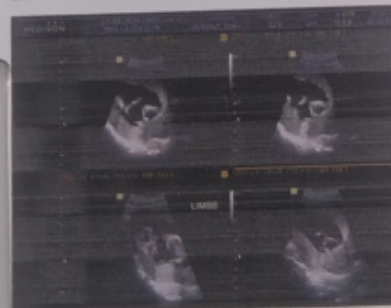

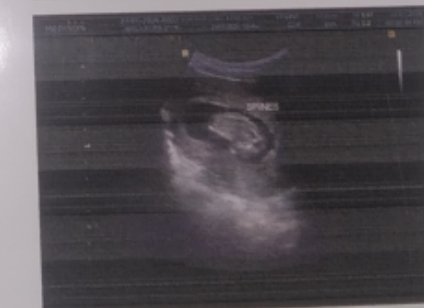

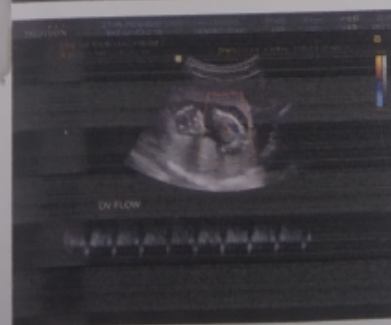

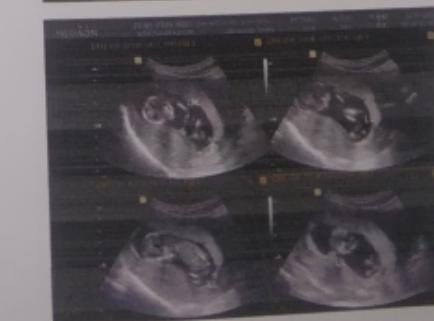

Date: _____
Page: _____
Dobule Man

Unit

Patient

ID

Name

Birth

Gender

Dr. Prabir Pal

SANCHITA CLINIC & DIAGNOSTIC CENTRE

MBBS, DMRE, FIAE, FICMU

Expertised in Colour Echo Doppler, Peripherical Vascular Doppler at Hinduja Hospital, Mumbai

Phone : 0755 - 2427272, 3593484, 9303131089

E-mail : dr.prabirpal@gmail.com

A-74, Near Manisha Market, Shahpura, Bhopal-462 039

NAME :- MRS. KAVITA
REF. BY :- DR. PUJA SIN GH, MBBS., DGO
ADVISE :- ABDOMINAL SONOGRAPHY (ANC)

AGE/SEX :- 21 YRS / FEMALE
DATE :- 22/01/2026

REPORT

OBSERVATIONS :-

Bulky uterus showing intra-uterine single gestational sac with live foetus with cardiac activity and have good fetal movements

CRL - 56.0 mm

N.T. - 1.1 mm ✓

N.B. - 1.6 mm ✓

H.R. - 174/mnt, Regular ✓

All limb visible

NT, NB, IT and DV flow are normal

TOTAL AVG. G.A. = 12 wk 4 day

CERVICAL LENGTH - 43.5 MM ✓

IMPRESSION :- INTRA-UTERINE SINGLE LIVE FOETUS WITH
G.A. 12 WKS 4 DAYS +/- 1.0 WK ✓

ADVISE :- TARGET SCAN AT 19 WKS
FOR ANY CONGENITAL ANOMELY ... ✓

DR. PRABIR PAL

THANKS FOR REFERENCE

3-D & 4-D ULTRASOUND • COLOUR DOPPLER • ECHOCARDIOGRAPHY • ELASTOGRAPHY • DIGITAL X-RAY • PATHOLOGY • E.C.G.
Radiological diagnosis is not always conclusive & often vary with clinical course of the disease or response or treatment.
This report is not for medico-legal purpose.

Ultras

Patient

ID
Name
Birth D
Gender

OB Report

Institution	SANCHITA CLINIC & DIA...	Sonographer	22-01-2026
ID	22-01-2026-0002	Exam. Date	MRS.KAVITA 21YR
HR	bpm	Name	
Birthday			

LMP	24-10-2025	Estab. Due Date	12w4d
GA(LMP)	12w6d	Avg. US GA	02-08-2026
EDD(LMP)	31-07-2026	EDD(Avg. US GA)	
EFW Author	HadiLock(BPD,AC)	EFW	
PctL Criteria	GA(LMP)	GA(EFW)	
PctL(EFW)		SD(EFW)	
Fetal Biometry	1 2 3 Last	GA	PctL
CRL	Hansmann 5.60	5.60 cm	12w4d+10d 19.75
Fetal Cranium	1 2 3 Last	GA	PctL
NT	0.11	0.11 cm	0.14* Max
NB	0.16	0.16 cm	
Fetal Heart	1 2 3 Last		
Fetal HR	174	174 bpm	
Cervix	1 2 3 Last		
Cervix Length	4.35	4.35 cm	

22/1/26

